



**HAL**  
open science

## **Tumor cells with neuronal intermediate progenitor features define a subgroup of 1p/19q co-deleted anaplastic gliomas**

Charles Bielle, François Ducray, Charles Mokhtari, Charles Dehais, Homa Adle-Biassette, Catherine Carpentier, Charles Chanut, Marc Polivka, Sylvie Poggioli, Shai Rosenberg, et al.

► **To cite this version:**

Charles Bielle, François Ducray, Charles Mokhtari, Charles Dehais, Homa Adle-Biassette, et al.. Tumor cells with neuronal intermediate progenitor features define a subgroup of 1p/19q co-deleted anaplastic gliomas. *Brain Pathology*, 2016, 10.1111/bpa.12434 . hal-01395265

**HAL Id: hal-01395265**

**<https://hal.sorbonne-universite.fr/hal-01395265>**

Submitted on 10 Nov 2016

**HAL** is a multi-disciplinary open access archive for the deposit and dissemination of scientific research documents, whether they are published or not. The documents may come from teaching and research institutions in France or abroad, or from public or private research centers.

L'archive ouverte pluridisciplinaire **HAL**, est destinée au dépôt et à la diffusion de documents scientifiques de niveau recherche, publiés ou non, émanant des établissements d'enseignement et de recherche français ou étrangers, des laboratoires publics ou privés.

# TUMOR CELLS WITH NEURONAL INTERMEDIATE PROGENITOR FEATURES DEFINE A SUBGROUP OF 1P/19Q CO-DELETED ANAPLASTIC GLIOMAS

Franck Bielle<sup>1,2</sup>, François Ducray<sup>3,4,5</sup>, Karima Mokhtari<sup>1,2,6</sup>, Caroline Dehais<sup>7</sup>, Homa Adle-Biassette<sup>8</sup>, Catherine Carpentier<sup>2</sup>, Anaïs Chanut<sup>1</sup>, Marc Polivka<sup>8</sup>, Sylvie Poggioli<sup>2</sup>, Shai Rosenberg<sup>2</sup>, Marine Giry<sup>2</sup>, Yannick Marie<sup>2,6</sup>, Charles Duyckaerts<sup>1,2</sup>, Marc Sanson<sup>2,7</sup>, POLA Network, Dominique Figarella-Branger<sup>9,10</sup>, Ahmed Idbah<sup>2,7</sup>

1 AP-HP, Hôpitaux Universitaires La Pitié Salpêtrière - Charles Foix, Service de Neuropathologie Raymond Escourolle, F-75013, Paris, France.

2 Inserm U 1127, CNRS UMR 7225, Sorbonne Universités, UPMC Univ Paris 06 UMR S 1127, Institut du Cerveau et de la Moelle épinière, ICM, F-75013, Paris, France

3 Hospices Civils de Lyon, Hôpital Neurologique, Service de Neuro-oncologie, Lyon, France

4 Université Claude Bernard Lyon 1, Lyon, France

5 Cancer Research Centre of Lyon, INSERM U1052, CNRS UMR5286, Lyon, France

6 OncoNeuroTek, Institut du Cerveau et de la Moelle épinière, ICM, F-75013, Paris, France

7 AP-HP, Hôpitaux Universitaires La Pitié Salpêtrière - Charles Foix, Service de Neurologie 2-Mazarin, F-75013, Paris, France

8 AP-HP, Hôpital Lariboisière, Département de Pathologie, Paris, France

9 Assistance Publique-Hôpitaux de Marseille, CHU Timone, Département de Pathologie et Neuropathologie, Marseille, France

10 Université Aix-Marseille, INSERM U911, Marseille, France

### **Corresponding author**

Ahmed Idbaih. Service de Neurologie 2-Mazarin, Hôpitaux Universitaires La Pitié Salpêtrière. 47-83, Boulevard de l'Hôpital, 75013 Paris, France. Tel: 33-1-42-16-03-85. Fax: 33-1-42-16-04-18. Email: [ahmed.idbaih@gmail.com](mailto:ahmed.idbaih@gmail.com) or [ahmed.idbaih@aphp.fr](mailto:ahmed.idbaih@aphp.fr)

**Running title:** Neuronal progenitors in gliomas

### **POLA Network investigators:**

Amiens: Christine Desenclos, Henri Sevestre ; Angers: Philippe Menei, Audrey Rousseau; Besançon: Joel Godard, Gabriel Viennet; Bobigny: Antoine Carpentier ; Bordeaux: Sandrine Eimer, Hugues Loiseau ; Brest: Phong Dam-Hieu, Isabelle Quintin-Roué ; Caen: Jean-Sebastien Guillamo, Emmanuelle Lechapt-Zalcman; Clermont-Ferrand: Jean-Louis Kemeny, Toufik Khallil; Clichy: Dominique Cazals-Hatem, Thierry Faillot ; Cornebarrieu: Ioana Carpiuc, Pomone Richard ; Créteil: Caroline Le Guerinel ; Colmar: Claude Gaultier, Marie-Christine Tortel ; Dijon: Marie-Hélène Aubriot-Lorton, François Ghiringhelli ; Kremlin-Bicêtre: Clovis Adam, Fabrice Parker; Lille: Claude-Alain Maurage, Carole Ramirez ; Limoges: Edouard Marcel Gueye, François Labrousse ; Lyon: Anne Jouvét; Marseille: Olivier Chinot ; Montpellier: Luc Bauchet, Valérie Rigau ; Nancy: Patrick Beauchesne, Dr Guillaume Gauchotte ; Nantes: Mario Campone, Delphine Loussouarn; Nice: Denys Fontaine, Fanny Vandebos ; Orléans: Claire Blechet, Mélanie Fesneau ; Paris: Jean Yves Delattre (national coordinator of the network), Selma Elouadhani-Hamdi, Damien Ricard; Poitiers: Delphine Larrieu-Ciron, Pierre-Marie Levillain ; Reims: Philippe Colin, Marie-Danièle Diebold ; Rennes: Danchristian Chiforeanu, Elodie Vauléon ; Rouen: Olivier Langlois, Annie Laquerrière ; Saint-Etienne: Marie

Janette Motsuo Fotso, Michel Peoc'h ; Saint-Pierre de la réunion: Marie Andraud, Gwenaelle Runavot; Strasbourg: Marie-Pierre Chenard, Georges Noel ; Suresnes: Dr Stéphane Gaillard, Dr Chiara Villa ; Toulon: Nicolas Desse; Toulouse: Elisabeth Cohen-Moyal, Emmanuelle Uro-Coste; Villejuif: Frédéric Dhermain.

## **Acknowledgements**

This work was supported by The Institut Universitaire de Cancérologie (IUC), ONCOMOLPATH (AP-HP). We are grateful to the staff of Neuropathology Department for technical assistance.

## **Funding**

This work is funded by the French Institut National du Cancer (INCa) and part of the national program Cartes d'Identité des Tumeurs® (CIT) <http://cit.ligue-cancer.net/> funded and developed by the Ligue Nationale contre le cancer.

The research leading to these results received fundings from the programs “Investissements d'avenir” ANR-10-IAIHU-06 and ANR-11-INBS-0011 (NeurATRIS: Translational Research Infrastructure for Biotherapies in Neurosciences), from Fondation ARC pour la recherche sur le cancer (n°PJA 20151203562) and from Association pour la Recherche sur les Tumeurs Cérébrales (ARTC).

## Abstract

The integrated diagnosis of anaplastic oligodendroglioma, IDH mutant and 1p/19q co-deleted, grade III (O3<sup>id</sup>) is a histomolecular entity that WHO 2016 classification distinguished from other diffuse gliomas by specific molecular alterations. In contrast, its cell portrait is less well-known.

The present study is focused on intertumor and intratumor, cell lineage-oriented, heterogeneity in O3<sup>id</sup>. Based on pathological, transcriptomic and immunophenotypic studies, a novel subgroup of newly diagnosed O3<sup>id</sup> overexpressing neuronal intermediate progenitor (NIP) genes was identified. This NIP overexpression pattern in O3<sup>id</sup> is associated with: (i) morphological and immunohistochemical similarities with embryonic subventricular zone, (ii) proliferating tumor cell subpopulation with NIP features including expression of INSM1 and no expression of SOX9, (iii) mutations in critical genes involved in NIP biology and, (iv) increased tumor necrosis. Interestingly, NIP tumor cell subpopulation increases in O3<sup>id</sup> recurrence compared to paired newly-diagnosed tumors.

Our results, validated in an independent cohort, emphasize intertumor and intratumor heterogeneity in O3<sup>id</sup> and identified a tumor cell subpopulation exhibiting NIP characteristics that is potentially critical in oncogenesis of O3<sup>id</sup>. A better understanding of spatial and temporal intratumor cell heterogeneity in O3<sup>id</sup> will open new therapeutic avenues overcoming resistance to current anti-tumor treatments.

## Keywords

Anaplastic oligodendroglioma, 1p/19q co-deletion, neuronal intermediate progenitor, embryonic subventricular zone

## Introduction

Anaplastic diffuse gliomas form a group of primary malignant brain tumors with a significant clinical, radiological, histological and molecular intertumor heterogeneity. Historically and in WHO 2007, the histological diagnosis of these tumors was defined by morphological similarities between tumor glial cells and normal glial cells (46): anaplastic astrocytoma(A3)/glioblastoma(GBM), anaplastic oligodendroglioma (OD3) or anaplastic oligoastrocytoma(OA3) presenting astrocyte-like cells, oligodendrocyte-like tumor cells, or a mixed phenotype respectively. Because key mutations defining different oncogenic molecular pathways with high clinical relevance were identified, these tumors are now classified by WHO 2016 according to an integrated histomolecular diagnosis combining histological information (demonstration of diffuse glioma and grading criteria) and molecular information (presence or absence of key molecular alterations) (4, 41, 47, 64).

The WHO 2016 integrated diagnosis of anaplastic oligodendroglioma IDH-mutant and 1p/19q codeleted ( $O3^{id}$ ) is a diffuse glioma with chromosome arms 1p/19q co-deletion, IDH (*i.e.* *IDH1* or *IDH2* genes) mutation and one or more criteria of anaplasia (high mitotic activity, microvascular proliferation, and necrosis) (47).  $O3^{id}$  exhibit better prognosis and better chemosensitivity compared to other anaplastic diffuse gliomas (12, 74). However, they ineluctably relapse and become resistant to anti-tumor treatments similarly to the other diffuse gliomas.  $O3^{id}$  frequently present the histological diagnosis of OD3 or OA3, express the “proneural” tumor signature (20) but the cell phenotype of this histomolecular entity is poorly understood.

Several recent works on human tumors and murine models of gliomas showed that oligodendroglial precursor cells (OPC) are the cells of origin and/or the tumor propagating cells

in gliomas with oligodendroglial morphology (45, 61). In contrast, tumor cells with neural stem cells (NSC) phenotype were rarely found in such tumors (7).

In embryo, neural stem cells (NSC) produce, first, neuronal precursors directly or via neuronal intermediate progenitors (NIP). After the *glial switch*, NSC become gliogenic progenitors and produce: (i) oligodendrocytes via OPC and, (ii) later, astrocytes via astrocyte precursors cells (APC) (39). Gene expression is highly dynamic during specification and differentiation of these lineages as showed by single cell analysis (35). In the early neuronal lineage, the transcription factor INSM1 promotes neuronal fate and expansion of NIP and is downregulated in more differentiated neuronal cells (22, 35). ELAVL2 (embryonic lethal abnormal visual system (ELAV)-like neuron-specific RNA binding protein 2) is highly expressed in NIP (35) and promotes neuronal differentiation and mitotic arrest by regulation of the traduction of mRNA (1). The transcription factor SOX11 is involved neuronal differentiation from NIP to mature neuron (8, 13, 35). We thus decided to investigate the phenotype of O3<sup>id</sup> tumor cells in light of cell types reported during CNS development.

## Material and Methods

### *Patients and tumors selection*

Two cohorts of adult supratentorial high grade diffuse gliomas were established retrospectively: (i) a training cohort from the Hôpitaux Universitaires La Pitié-Salpêtrière, and (ii) a validation cohort from POLA –prise en charge des tumeurs oligodendrogiales anaplasiques- network cohort. The training cohort included 33 newly-diagnosed cases: (i) 33 with available tumor tissue for immunohistochemistry, (ii) 23 with available transcriptome profiling data and (iii) 21 with enough tumor tissue for targeted expression profiling using RT-PCR. Six adult non tumor brain tissue samples (from epilepsy surgery) were used as non-tumor control. Informed consents of patients were obtained for review of medical records for researches purposes and molecular analysis of biological tissues. The POLA network validation cohort included 94 cases with available transcriptome profiling data previously reported (62). Human fetuses without any neuropathological alterations were collected after legal abortion or spontaneous death. All procedures were approved by the ethics committee (Agence de Biomédecine; approval number: PFS12-0011).

### *Pathology, Genetic and Transcriptomic analysis*

Tumors of the training cohort were reviewed by two pathologists (FB and KM). Histological characteristics of tumors of the validation cohort were established during a central review described in a previous report (62). Only histological diagnoses of OD3 or OA3 which are further called anaplastic oligodendroglial tumors (AOT) were selected for further studies. *IDH1/2* mutational and chromosome arms 1p/19q statuses were determined as previously described (20, 30). Tumors were then classified according to the WHO 2016 integrated diagnoses of (i)



anaplastic oligodendroglioma, IDH-mutant and 1p/19q co-deleted (O3<sup>id</sup>), anaplastic astrocytoma IDH-mutant, glioblastoma IDH-mutant, glioblastoma IDH-wildtype and anaplastic oligo-astrocytoma, NOS. The three last tumor types were gathered in a group termed “non 1p/19q co-deleted AOT”). The RNA extraction and the gene expression profiling upon Genechip Human Genome U133 Plus 2.0 Expression array (Affymetrix, CA) were performed as previously described (20).

#### *Reverse Transcription-PCR (RT-PCR)*

Quantitative gene expression measurements, at mRNA level, were performed for 24 genes (22 genes of interest and 2 control genes) using the « UPL assay design center » (Roche Applied Science®) (Supplemental Table 1). RT-PCR was performed as described previously (3).

#### *Immunohistochemistry and staining scoring*

Tissue sections were cut from formalin-fixed and paraffin-embedded (FFPE) tumor samples. Sections were deparaffinized and rehydrated. For fluorescent immunolabeling, antigen retrieval was performed using pH=6.0 citrate buffer or pH=8.0 Ethylenediaminetetraacetic acid buffer and microwave heating. After blocking with fetal calf serum, sections were incubated with primary antibodies (Table 1). The following secondary antibodies were used: Alexa 488 Donkey anti-Mouse IgG, Cy3 Donkey anti-Rabbit IgG, Cy3 Donkey anti-Goat IgG (Jackson ImmunoResearch Lab., Inc., Baltimore). Nuclei were labelled with 4',6-Diamidino-2-Phenylindole (DAPI). Fluorescence microscope Axio Imager Z1 (Zeiss®) was used to acquire signal. The fluorescent immunolabeling markers (SOX9, INSM1, and marker of proliferation Ki-67) were quantified by counting single cells. For chromogenic immunolabeling, deparaffinization and immunolabeling

of the sections were performed manually or by a fully automated immunohistochemistry system Ventana benchmark XT system® (Roche, Basel, Switzerland) using as chromogen: streptavidin–peroxidase complex with diaminobenzidin, alkaline phosphatase with Fast Red (ultraView Universal Alkaline Phosphatase Red Detection Kit, Ventana®) or Vector Blue (Vector®). The chromogenic immunolabeling of markers (INSM1 for Insulinoma-associated 1, NFIA for Nuclear Factor I/A) were quantified by evaluating the ratio of the number of immunopositive cells out of the number of all tumor cells. The ELAVL2 and SOX11 immunolabeling were evaluated by a score ranging from 0 to 400 adapted from Hirsch et al (28). The percentage of tumor cells at different staining intensities was determined by visual assessment: Score = (percentage area of weak labelling x 2) + (percentage area of moderate labelling x 3) + (percentage of intense labelling x 4). Micrographs were acquired with AxioCam ICc 1 camera and Axiovision 4.8.2 software (Zeiss®).

### *Computational biology analysis*

Gene signatures of the different CNS cell types observed during development (*i.e.* lineages from NSC to neurons, oligodendrocytes and astrocytes) were retrieved from the literature (Supplemental Table 2, Fig. 1a) (39). A gene list was retrieved from study of NIP in the cerebral cortex (35) and only genes expressed in both subpallium and pallium of mouse embryo were selected to build a forebrain NIP signature. Human genes homologous to murine genes were identified using the software bioDBnet (53). Gene Set Enrichment Analysis (GSEA) was performed with the JavaGSEA application using the following parameters: number of permutations = 1000, False Discovery Rate <0.25, permutations of phenotype (51, 70). Hierarchical clustering was performed using Babelomics 4.3 with Self Organizing Tree

Algorithm (SOTA) and correlation coefficient of Spearman (50). As a preliminary step, tumor samples which co-segregate with non-tumor brain were excluded for the following analysis because they were considered as highly contaminated by non-tumor cells.

### *Statistical analysis*

Discrete variables with normal distribution were compared between two groups by two-tailed t test; other discrete variables were compared by Mann-Whitney test. Discrete variables were compared between three or more groups by Kruskal-Wallis test; post-hoc pairwise comparisons were performed by Wilcoxon rank sum test or by Mann-Whitney test. Qualitative variables were compared by Chi-square test if expected values were superior to 5, if not by Fisher exact test. A Bonferroni correction was used when a multiple comparison was performed. Survival analysis was performed by Kaplan-Meier method and log-rank test.

## Results

### *O3<sup>id</sup> overexpress neurogenesis genes*

In order to determine the cell phenotype of O3<sup>id</sup>, we compared gene expression of O3<sup>id</sup> to non 1p/19q co-deleted AOT (tumors with OD3 or OA3 histological diagnoses that do not fulfill the criteria of integrated diagnosis of O3<sup>id</sup>) in the training series. CNS cell lineage expression signatures obtained from previously reported expression arrays were compared between O3<sup>id</sup> (n=13) versus non 1p/19q co-deleted AOT (n=10) using GSEA (Fig. 1a,b; Supplemental Table 3). Although not reaching statistically significant thresholds, the only enrichments observed in O3<sup>id</sup> were: (i) neuronal intermediate progenitor -NIP-, (ii) neuronal precursor, (iii) neuron, and (iv) OPC. By contrast, O3<sup>id</sup> showed significant underexpression of gene lists related to NSC, mature oligodendrocytes and astrocytes.

Using quantitative RT-PCR, expression of markers of CNS cell lineages revealed significantly overexpression of *Doublecortin* (*DCX*, neuronal precursor marker) and underexpression of *Nuclear factor 1 A-type* (*NFIA*, glial marker) in O3<sup>id</sup> (n=14) versus non-tumor brain samples (n=6). In addition, *NFIA* was significantly underexpressed in O3<sup>id</sup> compared to non 1p/19q co-deleted AOT (n=7) (Supplemental Fig. 1).

In the same line, immunolabeling showed that the ratio of *NFIA*-positive/total tumor cells was lower in O3<sup>id</sup> than in non 1p/19q co-deleted AOT (0.33 versus 0.79 respectively, n<sub>O3<sup>id</sup></sub> =14 and n<sub>non 1p/19q co-deleted AOT</sub> =19, p=0.0007, Supplemental Fig. 1).

### *O3<sup>id</sup> share features with embryonic subventricular zone containing NIP*

NIP are located in the embryonic subventricular zone (eSVZ) which is located between the ventricular zone (VZ) containing the NSC/apical progenitors and the intermediate zone (IZ) containing axonal processes and migrating neuronal precursors (Fig. 1c, d).

O3<sup>id</sup> cells were morphologically closer to NIP (at gestational week 19 when corticogenesis is ongoing) than adult oligodendrocytes (Fig. 1e-g). Indeed, similarly to O3<sup>id</sup> tumor cells, NIP have round nucleus, clear chromatin, several small nucleoli, and clear perinuclear halo.

O3<sup>id</sup> share additional similar features with eSVZ from E15.5 mouse embryo cerebral cortex: (i) a rich anastomotic capillary network with “chicken wire” branching (31, 75) (Fig. 1h-i), and (ii) a perinuclear dot expression staining pattern of the neuronal intermediate filament internexin alpha (INA), a positive-marker of neurons and their early precursors (43) and a negative marker of oligodendrocytes (Supplemental Fig. 2).

Finally, the most commonly mutated genes in O3<sup>id</sup> are *CIC*, *FUBP1*, *NOTCH2* and *TCF12* (9, 40) were reported highly expressed in the eSVZ on mouse embryos in public atlas (Supplemental Fig. 3).

#### *Two subgroups of O3<sup>id</sup> were identified based on their expression of NIP genes*

A hierarchical clustering of O3<sup>id</sup> was thus performed based on genes committing to neurogenesis or to gliogenesis (NIP list and gliogenic progenitor list). Two subgroups of O3<sup>id</sup> were identified. The NIP<sup>high</sup> subgroup (n=7/13, 54%) contained O3<sup>id</sup> exhibiting higher expression of NIP and OPC genes. The other O3<sup>id</sup> were considered as the NIP<sup>low</sup> subgroup (n=6/13, 46%) and showed higher expression of genes associated with gliogenic progenitors, astrocytes and mature oligodendrocytes compared to NIP<sup>high</sup> subgroup (Fig. 2a,b).

Similarly to the results obtained in the training set, O3<sup>id</sup> overexpressed gene lists of the neuronal lineage in the multicentric validation cohort including 73 1p/19q co-deleted AOT and 21 non 1p/19q co-deleted AOT (Supplemental Fig.4; Supplemental Table 4). A NIP<sup>high</sup> subgroup (n=27/73, 37%) and a NIP<sup>low</sup> subgroup (n=46/73, 63%) of O3<sup>id</sup> were identified (Supplemental Fig. 5).

#### *NIP<sup>high</sup> O3<sup>id</sup> exhibit proliferating INSM<sup>+</sup>/SOX9<sup>-</sup> tumor cells subpopulation*

The following markers addressing different steps of the neuronal lineage were used: (i) INSM1 as a specific marker of NIP in the developing CNS, not expressed in the adult CNS (Supplemental Fig. 6) and which drives NIP specification and expansion (14, 22, 42), (ii) ELAVL2 as a marker of NIP promoting mitotic arrest and neuronal differentiation (1, 35), (iii) SOX11 as a marker of differentiation from NIP to neurons (8, 13), and (iv) SOX9 as a marker of immature glial cells and OPC (33).

INSM1 immunostaining was positive in large tumor cells areas characterized by high cell density in NIP<sup>high</sup> subgroup tumors. In addition, association of nuclear INSM1 labeling with cytoplasmic IDH1 R132H labeling within the same cells demonstrated that O3<sup>id</sup> tumor cells express INSM1 (n=2/2, Fig. 3a-c).

The proportion of tumor cells expressing INSM1 was significantly higher in NIP<sup>high</sup> O3<sup>id</sup> compared to NIP<sup>low</sup> O3<sup>id</sup> and to non 1p/19q co-deleted AOT (n<sub>NIPhigh</sub>=11, n<sub>NIPlow</sub>=16, n<sub>non 1p/19q co-deleted AOT</sub>=8 p=0.0163, Kruskal-Wallis) (Fig. 3d-f).

INSM1 and SOX9 immunolabeling mainly excluded each other showing their expression by two distinct tumor cell populations: INSM1+/SOX9- NIP-like cells and INSM1-/SOX9+

OPC-like cells (Fig. 3g-j). Interestingly, INSM1+ and SOX9+ tumor cells both proliferate (Fig. 3k-n, data not shown).

ELAVL2 and SOX11 immunolabeling showed expression by a majority of tumor cells with heterogeneous level in a majority of OD3<sup>id</sup>. Assessment of the expression by Hirsch score showed a non statistically significant higher expression of SOX11 and ELAVL2 in NIP<sup>high</sup> versus NIP<sup>low</sup> tumors ( $n_{NIP^{high}}=12$ ,  $n_{NIP^{low}}=16$ , mean score  $SOX11_{NIP^{high}}=273 \pm 46$ , mean score  $SOX11_{NIP^{low}}=248 \pm 74$ ,  $SOX11$   $p=0.53$ ; mean score  $ELAVL2_{NIP^{high}}=206 \pm 104$ , mean score  $ELAVL2_{NIP^{low}}=177 \pm 95$ ,  $ELAVL2$   $p=0.43$ , Mann-Whitney test). Tumor areas with INSM1 expression showed higher expression of SOX11 and ELAVL2 ( $n=6$ , Supplemental Fig. 7).

#### *NIP<sup>high</sup> O3<sup>id</sup> clinico-patho-biological characteristics compared to NIP<sup>low</sup> O3<sup>id</sup>*

Age, sex, brain location, mitotic activity, and INA expression were not significantly different between NIP<sup>high</sup> and NIP<sup>low</sup> O3<sup>id</sup> tumors or patients (Table 2). Necrosis was significantly more abundant in NIP<sup>high</sup> subgroup *versus* NIP<sup>low</sup> subgroup ( $p=0.0034$ ). Microvascular proliferation was significantly more frequent in NIP<sup>high</sup> subgroup *versus* NIP<sup>low</sup> subgroup with non adjusted  $p=0.0142$ . However, this difference was not significant if  $p$  is adjusted for multiple comparisons (threshold of significance  $p<0.0045$ ). Chromosome arm 9p and chromosome arm 10q losses occurred at similar rates in both subgroups. The analysis of overall survival showed no statistically significant difference between NIP<sup>high</sup> and NIP<sup>low</sup> subgroups ( $n_{NIP^{high}}=34$ ,  $n_{NIP^{low}}=52$ ,  $p=0.582$ , Supplemental Figure 8) but older age had a worse prognosis ( $n_{age<45y}=38$ ,  $n_{age>45y}=48$ ,  $p=0.013$ ) and necrosis and microvascular proliferation showed a trend for shorter survival ( $n_{no}$

necrosis=65,  $n_{\text{necrosis}}=21$ ,  $p=0.055$ , and  $n_{\text{no microvascular proliferation}}=16$ ,  $n_{\text{microvascular proliferation}}=70$ ,  $p=0.074$  respectively).

GSEA for GeneOntology lists found an enrichment in  $\text{NIP}^{\text{high}}$  subgroup *versus*  $\text{NIP}^{\text{low}}$  subgroup for genes involved in DNA metabolism, RNA metabolism, DNA methylation and histones methylation (Supplemental Table 5). GSEA for Oncogenic Signature lists found an enrichment in  $\text{NIP}^{\text{high}}$  subgroup in both training and validation sets for genes associated with: (i) activation of Sonic Hedgehog, MYC, E2F1 and, (ii) inactivation of retinoblastoma and EZH2.

A significant increase of the ratio of INSM1+ tumor cells/total tumors cells was observed in a cohort of 8  $\text{O3}^{\text{id}}$  compared to their paired newly-diagnosed 1p/19q co-deleted tumors (paired t test,  $p=0.03$ ) (Fig. 4).



## Discussion

Over the last years, significant advances have been accomplished in deciphering intertumor heterogeneity in anaplastic diffuse gliomas (71). In contrast, intratumor cell phenotypic heterogeneity has been less investigated. Transcriptomic classification of glioblastoma identified a “proneural” signature which is enriched in O3<sup>id</sup> (20, 76). Nevertheless, the “proneural” signature associates genes of oligodendroglial and neuronal lineages and thus does not correspond exactly to the proneural specification program governing neuronal *versus* glial lineages in the normal CNS. Therefore, the current work was focused in deciphering the intertumor and intratumor heterogeneity of tumor cell phenotype compared to CNS lineages.

It has been recently demonstrated that the cell of origin of oligodendroglioma is OPC (45, 61) and it is admitted that oligodendroglioma cells mimic normal oligodendroglial lineage (46). However, we have observed enrichment for gene expression of neuronal lineage (NIP, neuronal precursors and neurons) in O3<sup>id</sup>. Contamination of tumor tissue by infiltrative normal adult neurons cannot account for the expression of NIP markers as INSM1 which are downregulated after embryonic development and are not expressed by adult neurons (2, 22, 42) (Supplemental Fig. 6). In addition, the neuronal phenotype of some tumor cells was confirmed by INSM1 expression in IDH1 R132H immunoreactive cells. Nonetheless, contamination of tumor samples by residual neurons may explain the expression of the gene lists related to mature neurons. We also observed frequent expression of the NIP markers ELAVL2 and SOX11 by tumor cells of OD3<sup>id</sup>. SOX11 expression in high grade gliomas was reported (78) and SOX11 overexpression in xenografted human gliomas cells promoted neuronal differentiation (69). *ELAVL2* expression was reported in glioblastoma (65) but not in oligodendroglioma. We observed a co-expression of INSM1, ELAVL2 and SOX11 in the same tumor areas which supports the activation of a

neurogenesis gene network in a tumoral subpopulation rather than a random and uncoupled expression of these markers across the tumor bulk. INSM1 expression corresponds to the more immature step of NIP expansion in comparison to ELAVL2 and SOX11 which drive neuronal differentiation. Higher expression of INSM1 in NIP<sup>high</sup> versus NIP<sup>low</sup> favors a more immature phenotype of this subgroup whereas ELAVL2 and SOX11 are more widely expressed in both NIP<sup>high</sup> and NIP<sup>low</sup> subgroups.

Previous works reported neuronal features in O3<sup>id</sup> supporting a neuronal specification of some AOT cells: (i) a rare neurocytic morphology (48, 52, 54, 60), (ii) a rare gangliocytic morphology (29, 58, 72, 81), or (iii) frequent neuronal markers expression –e.g. INA in tumors with honeycomb “oligodendroglial” morphology (19-21) and see Supplemental Table 6 for the list of other neuronal markers expressed in AOT). The absence of neurocytic/gangliocytic histological variants in our series excludes that the enrichment of neuronal gene lists that we observed in O3<sup>id</sup> corresponds to these rare variants. As most of the gene lists were inferred by homology with mouse cell types, our comparisons need to be improved in the future using characteristics of human neural lineages. The comparison of O3<sup>id</sup> with the neuronal lineage opens new perspectives for investigating tumor biology. Genes recurrently mutated in O3<sup>id</sup> (*CIC*, *FUBP1*, *NOTCH2*, *TCF12*) are expressed in murine embryonic cortical SVZ at E13.5. These genes could be involved in cortical NIP biology although such a role has not been reported. Indeed, at E13.5, only neurogenesis occur in the cortical SVZ whereas oligodendroglialogenesis will occur at birth (36). As some tumor cells of O3<sup>id</sup> have a NIP phenotype, embryonic SVZ could be a model to test a specific functional effect of these mutations in NIP. Nevertheless, we did not find association between *CIC* mutation and NIP<sup>high</sup> subgroup and *CIC*, *FUBP1*, *NOTCH2*, *TCF12* could have roles in both neuronal and oligodendroglial lineages which require further studies. *CIC* and *NOTCH2* are expressed in cerebellar neuronal precursor and *NOTCH2* was

shown to inhibit differentiation and to maintain proliferation (44, 67). Notch signaling had a tumor suppressor role in a murine glioma model: the decrease of Notch signaling in this murine model mimicked glioblastoma with primitive neuronal component (25). Our analysis revealed an enrichment of MYC and Shh signaling in the NIP<sup>high</sup> subgroup which may be involved in NIP-like tumor cells proliferation. MYC pathway was shown to promote neurogenesis in the chick embryo (83) and *MYC* amplification transform gliomas into glioblastoma with primitive neuroectodermal tumor-like component/GBM-PNET-like (59) termed glioblastoma with primitive neuronal component in WHO 2016 (47). MYC activity was shown to be increased in a subgroup of OD3<sup>id</sup> by several mechanisms (32). The extracellular signal Shh was shown to promote proliferation of bipotent (neuronal and oligodendroglial) embryonic progenitors (82). Shh and MYC signaling pathways thus appear as putative therapeutic targets to treat OD3<sup>id</sup> with NIP<sup>high</sup> phenotype.

Based on gene expression profiling, we observed different phenotypes among AOT associated to the expression of the master genes controlling glial specification and to the tumor genotypes. SOX9 and NFIA together control a glial fate (17, 33, 57). Maintained NFIA expression determines astrocytic fate by inhibiting SOX10. By contrast, NFIA downregulation in OPC allows SOX10-induced oligodendroglial specification (27). SOX10 was previously shown to be expressed in all glioma subtypes, whereas NFIA expression was low in oligodendrogliomas and high in astrocytomas (5, 23, 26, 63, 68). We observed higher expression of SOX9 and NFIA, and significant enrichment of gene list related to astrocytes in non 1p/19q co-deleted AOT. These findings are consistent with SOX9 and NFIA controlling gliogenesis mainly along the astrocytic lineage in the integrated diagnosis of anaplastic astrocytoma, *IDH*-mutant. By contrast, OD3<sup>id</sup> showed lower expression of SOX9 and sparse NFIA expression consistent with rarer astrocytic cells. We showed, for the first time to the best of our knowledge, the possibility to distinguish

1p/19q co-deleted and non 1p/19q co-deleted AOT by the ratio of NFIA+ tumor cells with high sensitivity and specificity. Although loss of ATRX identified most of *IDH*-mutant non 1p/19q co-deleted tumors, NFIA could help detection of ATRX maintained, non 1p/19q co-deleted tumors. Its reliability waits for validation in larger series.

We described a new intertumor heterogeneity in OD3<sup>id</sup> based on the NIP phenotype: NIP<sup>high</sup> and NIP<sup>low</sup> subgroups. The NIP<sup>high</sup> subgroup accounted for 54% and 37% of training set and validation set, respectively. The two subgroups could correspond to different cell of origin or oncogenic pathways but we did not observe significant differences in genetic alterations between both subgroups. The enrichment in the NIP<sup>high</sup> subgroup of lists involved in DNA methylation and EZH2 function suggests that methylation profiles could also distinguish the two subgroups and will require further studies. Alternatively, NIP<sup>high</sup> subgroup could result from the progression of NIP<sup>low</sup> subgroup as suggested by: (i) more frequent necrosis and microvascular proliferation in NIP<sup>high</sup> subgroup, and (ii) increase of INSM1 expression in relapses. The increase of the NIP<sup>high</sup> phenotype during tumor progression could result from tumor dedifferentiation and increased plasticity between glial and neuronal lineages. Differently, a small subpopulation of progenitor-like tumor cells that lack differentiation and harbor higher lineage plasticity could exist in the initial tumor and would increase during tumor progression.

Microvascular proliferation and necrosis were associated to shorter survival in OD3<sup>id</sup> (24). In our series, these parameters showed a non statistically significant trend for worse prognosis probably because of the limited number of cases. NIP<sup>high</sup> subgroup showed more frequent microvascular proliferation (94%) and necrosis (41%) than NIP<sup>low</sup> subgroup (26% and 12% respectively) but NIP<sup>high</sup> phenotype did not have prognostic value. We propose that NIP<sup>high</sup> phenotype is associated to more aggressive OD3<sup>id</sup> rather than an independent prognostic factor.

Accepted Article

Finally, our work identifies novel intertumor and intratumor tumor cell heterogeneities in OD3<sup>id</sup> based on the presence of tumor cells with NIP phenotype. These findings will help the understanding of OD3<sup>id</sup> biology and open new therapeutic avenues considering neuronal cell lineage.

### **Supplementary Material**

Supplementary material (supplemental figures) is available.

## References

1. Akamatsu W, Okano HJ, Osumi N, Inoue T, Nakamura S, Sakakibara S, Miura M, Matsuo N, Darnell RB, Okano H (1999) Mammalian ELAV-like neuronal RNA-binding proteins HuB and HuC promote neuronal development in both the central and the peripheral nervous systems. *Proc Natl Acad Sci U S A*.96(17):9885-90.
2. Akerstrom V, Chen C, Lan MS, Breslin MB (2013) Adenoviral insulinoma-associated protein 1 promoter-driven suicide gene therapy with enhanced selectivity for treatment of neuroendocrine cancers. *Ochsner J*.13(1):91-9.
3. Alentorn A, Marie Y, Carpentier C, Boisselier B, Giry M, Labussiere M, Mokhtari K, Hoang-Xuan K, Sanson M, Delattre JY, Idhah A (2012) Prevalence, clinico-pathological value, and co-occurrence of PDGFRA abnormalities in diffuse gliomas. *Neuro Oncol*.14(11):1393-403.
4. Alentorn A, Sanson M, Idhah A (2012) Oligodendrogliomas: new insights from the genetics and perspectives. *Curr Opin Oncol*.24(6):687-93.
5. Bannykh SI, Stolt CC, Kim J, Perry A, Wegner M (2006) Oligodendroglial-specific transcriptional factor SOX10 is ubiquitously expressed in human gliomas. *J Neurooncol*.76(2):115-27.
6. Beckervordersandforth R, Tripathi P, Ninkovic J, Bayam E, Lepier A, Stempfhuber B, Kirchhoff F, Hirrlinger J, Haslinger A, Lie DC, Beckers J, Yoder B, Irmeler M, Gotz M (2010) In vivo fate mapping and expression analysis reveals molecular hallmarks of prospectively isolated adult neural stem cells. *Cell Stem Cell*.7(6):744-58.
7. Beier D, Wischhusen J, Dietmaier W, Hau P, Proescholdt M, Brawanski A, Bogdahn U, Beier CP (2008) CD133 expression and cancer stem cells predict prognosis in high-grade oligodendroglial tumors. *Brain Pathol*.18(3):370-7.
8. Bergsland M, Ramskold D, Zaouter C, Klum S, Sandberg R, Muhr J (2011) Sequentially acting Sox transcription factors in neural lineage development. *Genes Dev*.25(23):2453-64.
9. Bettgowda C, Agrawal N, Jiao Y, Sausen M, Wood LD, Hruban RH, Rodriguez FJ, Cahill DP, McLendon R, Riggins G, Velculescu VE, Oba-Shinjo SM, Marie SK, Vogelstein B, Bigner D, Yan H, Papadopoulos N, Kinzler KW (2011) Mutations in CIC and FUBP1 contribute to human oligodendroglioma. *Science*.333(6048):1453-5.

10. Boutin C, Hardt O, de Chevigny A, Core N, Goebbels S, Seidenfaden R, Bosio A, Cremer H (2010) NeuroD1 induces terminal neuronal differentiation in olfactory neurogenesis. *Proc Natl Acad Sci U S A*.107(3):1201-6.
11. Cahoy JD, Emery B, Kaushal A, Foo LC, Zamanian JL, Christopherson KS, Xing Y, Lubischer JL, Krieg PA, Krupenko SA, Thompson WJ, Barres BA (2008) A transcriptome database for astrocytes, neurons, and oligodendrocytes: a new resource for understanding brain development and function. *J Neurosci*.28(1):264-78.
12. Cairncross G, Wang M, Shaw E, Jenkins R, Brachman D, Buckner J, Fink K, Souhami L, Laperriere N, Curran W, Mehta M (2013) Phase III trial of chemoradiotherapy for anaplastic oligodendroglioma: long-term results of RTOG 9402. *J Clin Oncol*.31(3):337-43.
13. Chen C, Lee GA, Pourmorady A, Sock E, Donoghue MJ (2015) Orchestration of Neuronal Differentiation and Progenitor Pool Expansion in the Developing Cortex by SoxC Genes. *J Neurosci*.35(29):10629-42.
14. De Smaele E, Fragomeli C, Ferretti E, Pelloni M, Po A, Canettieri G, Coni S, Di Marcotullio L, Greco A, Moretti M, Di Rocco C, Pazzaglia S, Maroder M, Screpanti I, Giannini G, Gulino A (2008) An integrated approach identifies Nhlh1 and Insm1 as Sonic Hedgehog-regulated genes in developing cerebellum and medulloblastoma. *Neoplasia*.10(1):89-98.
15. Dehghani F, Maronde E, Schachenmayr W, Korf HW (2000) Neurofilament H immunoreaction in oligodendrogliomas as demonstrated by a new polyclonal antibody. *Acta Neuropathol*.100(2):122-30.
16. Dehghani F, Schachenmayr W, Laun A, Korf HW (1998) Prognostic implication of histopathological, immunohistochemical and clinical features of oligodendrogliomas: a study of 89 cases. *Acta Neuropathol*.95(5):493-504.
17. Deneen B, Ho R, Lukaszewicz A, Hochstim CJ, Gronostajski RM, Anderson DJ (2006) The transcription factor NFIA controls the onset of gliogenesis in the developing spinal cord. *Neuron*.52(6):953-68.
18. Dougherty JD, Fomchenko EI, Akuffo AA, Schmidt E, Helmy KY, Bazzoli E, Brennan CW, Holland EC, Milosevic A (2012) Candidate pathways for promoting differentiation or quiescence of oligodendrocyte progenitor-like cells in glioma. *Cancer Res*.72(18):4856-68.

19. Ducray F, Criniere E, Idbaih A, Mokhtari K, Marie Y, Paris S, Navarro S, Laigle-Donadey F, Dehais C, Thillet J, Hoang-Xuan K, Delattre JY, Sanson M (2009) alpha-Internexin expression identifies 1p19q codeleted gliomas. *Neurology*.72(2):156-61.
20. Ducray F, Idbaih A, de Reynies A, Bieche I, Thillet J, Mokhtari K, Lair S, Marie Y, Paris S, Vidaud M, Hoang-Xuan K, Delattre O, Delattre JY, Sanson M (2008) Anaplastic oligodendrogliomas with 1p19q codeletion have a proneural gene expression profile. *Mol Cancer*.7:41.
21. Ducray F, Mokhtari K, Criniere E, Idbaih A, Marie Y, Dehais C, Paris S, Carpentier C, Dieme MJ, Adam C, Hoang-Xuan K, Duyckaerts C, Delattre JY, Sanson M (2011) Diagnostic and prognostic value of alpha internexin expression in a series of 409 gliomas. *Eur J Cancer*.47(5):802-8.
22. Farkas LM, Haffner C, Giger T, Khaitovich P, Nowick K, Birchmeier C, Paabo S, Huttner WB (2008) Insulinoma-associated 1 has a panneurogenic role and promotes the generation and expansion of basal progenitors in the developing mouse neocortex. *Neuron*.60(1):40-55.
23. Ferletta M, Uhrbom L, Olofsson T, Ponten F, Westermarck B (2007) Sox10 has a broad expression pattern in gliomas and enhances platelet-derived growth factor-B--induced gliomagenesis. *Mol Cancer Res*.5(9):891-7.
24. Figarella-Branger D, Mokhtari K, Dehais C, Carpentier C, Colin C, Jouvet A, Uro-Coste E, Forest F, Maurage CA, Vignaud JM, Polivka M, Lechapt-Zalcman E, Eimer S, Viennet G, Quintin-Roue I, Aubriot-Lorton MH, Diebold MD, Loussouarn D, Lacroix C, Rigau V, Laquerriere A, Vandenbos F, Michalak S, Sevestre H, Peoch M, Labrousse F, Christov C, Kemeny JL, Chenard MP, Chiforeanu D, Ducray F, Idbaih A, Delattre JY, Network P (2016) Mitotic index, microvascular proliferation, and necrosis define 3 pathological subgroups of prognostic relevance among 1p/19q co-deleted anaplastic oligodendrogliomas. *Neuro Oncol*.18(6):888-90.
25. Giachino C, Boulay JL, Ivanek R, Alvarado A, Tostado C, Lugert S, Tchorz J, Coban M, Mariani L, Bettler B, Lathia J, Frank S, Pfister S, Kool M, Taylor V (2015) A Tumor Suppressor Function for Notch Signaling in Forebrain Tumor Subtypes. *Cancer Cell*.28(6):730-42.
26. Glasgow SM, Laug D, Brawley VS, Zhang Z, Corder A, Yin Z, Wong ST, Li XN, Foster AE, Ahmed N, Deneen B (2013) The miR-223/nuclear factor I-A axis regulates glial precursor proliferation and tumorigenesis in the CNS. *J Neurosci*.33(33):13560-8.



27. Glasgow SM, Zhu W, Stolt CC, Huang TW, Chen F, LoTurco JJ, Neul JL, Wegner M, Mohila C, Deneen B (2014) Mutual antagonism between Sox10 and NFIA regulates diversification of glial lineages and glioma subtypes. *Nat Neurosci.*17(10):1322-9.
28. Hirsch FR, Varella-Garcia M, Bunn PA, Jr., Di Maria MV, Veve R, Bremmes RM, Baron AE, Zeng C, Franklin WA (2003) Epidermal growth factor receptor in non-small-cell lung carcinomas: correlation between gene copy number and protein expression and impact on prognosis. *J Clin Oncol.*21(20):3798-807.
29. Horbinski C, Kofler J, Yeane G, Camelo-Piragua S, Venneti S, Louis DN, Perry A, Murdoch G, Nikiforova M (2011) Isocitrate dehydrogenase 1 analysis differentiates gangliogliomas from infiltrative gliomas. *Brain Pathol.*21(5):564-74.
30. Houillier C, Wang X, Kaloshi G, Mokhtari K, Guillevin R, Laffaire J, Paris S, Boisselier B, Idbaih A, Laigle-Donadey F, Hoang-Xuan K, Sanson M, Delattre JY (2010) IDH1 or IDH2 mutations predict longer survival and response to temozolomide in low-grade gliomas. *Neurology.*75(17):1560-6.
31. Javaherian A, Kriegstein A (2009) A stem cell niche for intermediate progenitor cells of the embryonic cortex. *Cereb Cortex.*19 Suppl 1:i70-7.
32. Kamoun A, Idbaih A, Dehais C, Elarouci N, Carpentier C, Letouze E, Colin C, Mokhtari K, Jouvret A, Uro-Coste E, Martin-Duverneuil N, Sanson M, Delattre JY, Figarella-Branger D, de Reynies A, Ducray F, network P (2016) Integrated multi-omics analysis of oligodendroglial tumours identifies three subgroups of 1p/19q co-deleted gliomas. *Nat Commun.*7:11263.
33. Kang P, Lee HK, Glasgow SM, Finley M, Donti T, Gaber ZB, Graham BH, Foster AE, Novitsch BG, Gronostajski RM, Deneen B (2012) Sox9 and NFIA Coordinate a Transcriptional Regulatory Cascade during the Initiation of Gliogenesis. *Neuron.*74(1):79-94.
34. Katsetos CD, Del Valle L, Geddes JF, Aldape K, Boyd JC, Legido A, Khalili K, Perentes E, Mork SJ (2002) Localization of the neuronal class III beta-tubulin in oligodendrogliomas: comparison with Ki-67 proliferative index and 1p/19q status. *J Neuropathol Exp Neurol.*61(4):307-20.
35. Kawaguchi A, Ikawa T, Kasukawa T, Ueda HR, Kurimoto K, Saitou M, Matsuzaki F (2008) Single-cell gene profiling defines differential progenitor subclasses in mammalian neurogenesis. *Development.*135(18):3113-24.

36. Kessar N, Fogarty M, Iannarelli P, Grist M, Wegner M, Richardson WD (2006) Competing waves of oligodendrocytes in the forebrain and postnatal elimination of an embryonic lineage. *Nat Neurosci*.9(2):173-9.
37. Khodosevich K, Seeburg PH, Monyer H (2009) Major signaling pathways in migrating neuroblasts. *Frontiers in molecular neuroscience*.2.
38. Koperek O, Gelpi E, Birner P, Haberler C, Budka H, Hainfellner JA (2004) Value and limits of immunohistochemistry in differential diagnosis of clear cell primary brain tumors. *Acta Neuropathol*.108(1):24-30.
39. Kriegstein A, Alvarez-Buylla A (2009) The glial nature of embryonic and adult neural stem cells. *Annu Rev Neurosci*.32:149-84.
40. Labreche K, Simeonova I, Kamoun A, Gleize V, Chubb D, Letouze E, Riazalhosseini Y, Dobbins SE, Elarouci N, Ducray F, de Reynies A, Zelenika D, Wardell CP, Frampton M, Saulnier O, Pastinen T, Hallout S, Figarella-Branger D, Dehais C, Idhah A, Mokhtari K, Delattre JY, Huillard E, Mark Lathrop G, Sanson M, Houlston RS, Network P (2015) TCF12 is mutated in anaplastic oligodendroglioma. *Nat Commun*.6:7207.
41. Labussiere M, Idhah A, Wang XW, Marie Y, Boisselier B, Falet C, Paris S, Laffaire J, Carpentier C, Criniere E, Ducray F, El Hallani S, Mokhtari K, Hoang-Xuan K, Delattre JY, Sanson M (2010) All the 1p19q codeleted gliomas are mutated on IDH1 or IDH2. *Neurology*.74(23):1886-90.
42. Lan MS, Russell EK, Lu J, Johnson BE, Notkins AL (1993) IA-1, a new marker for neuroendocrine differentiation in human lung cancer cell lines. *Cancer Res*.53(18):4169-71.
43. Lariviere RC, Julien JP (2004) Functions of intermediate filaments in neuronal development and disease. *J Neurobiol*.58(1):131-48.
44. Lee CJ, Chan WI, Cheung M, Cheng YC, Appleby VJ, Orme AT, Scotting PJ (2002) CIC, a member of a novel subfamily of the HMG-box superfamily, is transiently expressed in developing granule neurons. *Brain Res Mol Brain Res*.106(1-2):151-6.
45. Liu C, Sage JC, Miller MR, Verhaak RG, Hippenmeyer S, Vogel H, Foreman O, Bronson RT, Nishiyama A, Luo L, Zong H (2011) Mosaic Analysis with Double Markers Reveals Tumor Cell of Origin in Glioma. *Cell*.

46. Louis DN, Ohgaki H, Wiestler OD, Cavenee WK (2007) WHO classification of tumours of the central nervous system. 4ème Edition, International Agency for Research On Cancer: Lyon.
47. Louis DN, Ohgaki H, Wiestler OD, Cavenee WK (2016) WHO classification of tumours of the central nervous system, Revised. 4th update Edition, International Agency for Research On Cancer: Lyon.
48. Makuria AT, Henderson FC, Rushing EJ, Hartmann D-P, Azumi N, Ozdemirli M (2007) Oligodendroglioma with neurocytic differentiation versus atypical extraventricular neurocytoma: a case report of unusual pathologic findings of a spinal cord tumor. *Journal of neuro-oncology*.82(2):199-205.
49. Marucci G, Di Oto E, Farnedi A, Panzacchi R, Ligorio C, Foschini MP (2012) Nogo-A: a useful marker for the diagnosis of oligodendroglioma and for identifying 1p19q codeletion. *Hum Pathol*.43(3):374-80.
50. Medina I, Carbonell J, Pulido L, Madeira SC, Goetz S, Conesa A, Tarraga J, Pascual-Montano A, Nogales-Cadenas R, Santoyo J, Garcia F, Marba M, Montaner D, Dopazo J (2010) Babelomics: an integrative platform for the analysis of transcriptomics, proteomics and genomic data with advanced functional profiling. *Nucleic Acids Res*.38(Web Server issue):W210-3.
51. Mootha VK, Lindgren CM, Eriksson KF, Subramanian A, Sihag S, Lehar J, Puigserver P, Carlsson E, Ridderstrale M, Laurila E, Houstis N, Daly MJ, Patterson N, Mesirov JP, Golub TR, Tamayo P, Spiegelman B, Lander ES, Hirschhorn JN, Altshuler D, Groop LC (2003) PGC-1alpha-responsive genes involved in oxidative phosphorylation are coordinately downregulated in human diabetes. *Nat Genet*.34(3):267-73.
52. Mrak RE, Yasargil MG, Mohapatra G, Earel J, Jr., Louis DN (2004) Atypical extraventricular neurocytoma with oligodendroglioma-like spread and an unusual pattern of chromosome 1p and 19q loss. *Human pathology*.35(9):1156-9.
53. Mudunuri U, Che A, Yi M, Stephens RM (2009) bioDBnet: the biological database network. *Bioinformatics*.25(4):555-6.
54. Mueller W, Lass U, Veelken J, Reuter F, von Deimling A (2006) 45-year-old male with symptomatic mass in the frontal lobe. *Brain pathology (Zurich, Switzerland)*.16(1):89-90, 3.

55. Mukasa A, Ueki K, Matsumoto S, Tsutsumi S, Nishikawa R, Fujimaki T, Asai A, Kirino T, Aburatani H (2002) Distinction in gene expression profiles of oligodendrogliomas with and without allelic loss of 1p. *Oncogene*.21(25):3961-8.
56. Mut M, Gv<sup>o</sup>ler-Tezel G, Lopes MBS, Bilginer B, Ziyal I, Ozcan OE (2005) Challenging diagnosis: oligodendroglioma versus extraventricular neurocytoma. *Clinical neuropathology*.24(5):225-9.
57. Namihira M, Kohyama J, Semi K, Sanosaka T, Deneen B, Taga T, Nakashima K (2009) Committed neuronal precursors confer astrocytic potential on residual neural precursor cells. *Dev Cell*.16(2):245-55.
58. Perry A, Burton SS, Fuller GN, Robinson CA, Palmer CA, Resch L, Bigio EH, Gujrati M, Rosenblum MK (2010) Oligodendroglial neoplasms with ganglioglioma-like maturation: a diagnostic pitfall. *Acta neuropathologica*.120(2):237-52.
59. Perry A, Miller CR, Gujrati M, Scheithauer BW, Zambrano SC, Jost SC, Raghavan R, Qian J, Cochran EJ, Huse JT, Holland EC, Burger PC, Rosenblum MK (2009) Malignant gliomas with primitive neuroectodermal tumor-like components: a clinicopathologic and genetic study of 53 cases. *Brain Pathol*.19(1):81-90.
60. Perry A, Scheithauer BW, Macaulay RJ, Raffel C, Roth KA, Kros JM (2002) Oligodendrogliomas with neurocytic differentiation. A report of 4 cases with diagnostic and histogenetic implications. *J Neuropathol Exp Neurol*.61(11):947-55.
61. Persson AI, Petritsch C, Swartling FJ, Itsara M, Sim FJ, Auvergne R, Goldenberg DD, Vandenberg SR, Nguyen KN, Yakovenko S, Ayers-Ringler J, Nishiyama A, Stallcup WB, Berger MS, Bergers G, McKnight TR, Goldman SA, Weiss WA (2010) Non-stem cell origin for oligodendroglioma. *Cancer Cell*.18(6):669-82.
62. Reyes-Botero G, Dehais C, Idbaih A, Martin-Duverneuil N, Lahutte M, Carpentier C, Letouze E, Chinot O, Loiseau H, Honnorat J, Ramirez C, Moyal E, Figarella-Branger D, Ducray F (2013) Contrast enhancement in 1p/19q-codeleted anaplastic oligodendrogliomas is associated with 9p loss, genomic instability, and angiogenic gene expression. *Neuro Oncol*.
63. Rousseau A, Nutt CL, Betensky RA, Iafrate AJ, Han M, Ligon KL, Rowitch DH, Louis DN (2006) Expression of oligodendroglial and astrocytic lineage markers in diffuse gliomas: use of YKL-40, ApoE, ASCL1, and NKX2-2. *J Neuropathol Exp Neurol*.65(12):1149-56.

64. Sahm F, Reuss D, Koelsche C, Capper D, Schittenhelm J, Heim S, Jones DT, Pfister SM, Herold-Mende C, Wick W, Mueller W, Hartmann C, Paulus W, von Deimling A (2014) Farewell to oligoastrocytoma: in situ molecular genetics favor classification as either oligodendroglioma or astrocytoma. *Acta Neuropathol.*128(4):551-9.
65. Schramm M, Falkai P, Pietsch T, Neidt I, Egensperger R, Bayer TA (1999) Neural expression profile of Elav-like genes in human brain. *Clin Neuropathol.*18(1):17-22.
66. Sim FJ, McClain CR, Schanz SJ, Protack TL, Windrem MS, Goldman SA (2011) CD140a identifies a population of highly myelinogenic, migration-competent and efficiently engrafting human oligodendrocyte progenitor cells. *Nat Biotechnol.*29(10):934-41.
67. Solecki DJ, Liu XL, Tomoda T, Fang Y, Hatten ME (2001) Activated Notch2 signaling inhibits differentiation of cerebellar granule neuron precursors by maintaining proliferation. *Neuron.*31(4):557-68.
68. Song HR, Gonzalez-Gomez I, Suh GS, Commins DL, Sposto R, Gilles FH, Deneen B, Erdreich-Epstein A (2010) Nuclear factor IA is expressed in astrocytomas and is associated with improved survival. *Neuro Oncol.*12(2):122-32.
69. Su Z, Zang T, Liu ML, Wang LL, Niu W, Zhang CL (2014) Reprogramming the fate of human glioma cells to impede brain tumor development. *Cell Death Dis.*5:e1463.
70. Subramanian A, Tamayo P, Mootha VK, Mukherjee S, Ebert BL, Gillette MA, Paulovich A, Pomeroy SL, Golub TR, Lander ES, Mesirov JP (2005) Gene set enrichment analysis: a knowledge-based approach for interpreting genome-wide expression profiles. *Proc Natl Acad Sci U S A.*102(43):15545-50.
71. Suzuki H, Aoki K, Chiba K, Sato Y, Shiozawa Y, Shiraishi Y, Shimamura T, Niida A, Motomura K, Ohka F, Yamamoto T, Tanahashi K, Ranjit M, Wakabayashi T, Yoshizato T, Kataoka K, Yoshida K, Nagata Y, Sato-Otsubo A, Tanaka H, Sanada M, Kondo Y, Nakamura H, Mizoguchi M, Abe T, Muragaki Y, Watanabe R, Ito I, Miyano S, Natsume A, Ogawa S (2015) Mutational landscape and clonal architecture in grade II and III gliomas. *Nat Genet.*47(5):458-68.
72. Tanaka Y, Nobusawa S, Yagi S, Ikota H, Yokoo H, Nakazato Y (2012) Anaplastic oligodendroglioma with ganglioglioma-like maturation. *Brain tumor pathology.*29(4):221-8.
73. Vallat-Decouvelaere AV, Gauchez P, Varlet P, Delisle MB, Popovic M, Boissonnet H, Gigaud M, Mikol J, Hassoun J (2000) So-called malignant and extra-ventricular neurocytomas:

reality or wrong diagnosis? A critical review about two overdiagnosed cases. *Journal of neuro-oncology*.48(2):161-72.

74. van den Bent MJ, Brandes AA, Taphoorn MJ, Kros JM, Kouwenhoven MC, Delattre JY, Bernsen HJ, Frenay M, Tijssen CC, Grisold W, Sipos L, Enting RH, French PJ, Dinjens WN, Vecht CJ, Allgeier A, Lacombe D, Gorlia T, Hoang-Xuan K (2013) Adjuvant procarbazine, lomustine, and vincristine chemotherapy in newly diagnosed anaplastic oligodendroglioma: long-term follow-up of EORTC brain tumor group study 26951. *J Clin Oncol*.31(3):344-50.

75. Vasudevan A, Long JE, Crandall JE, Rubenstein JL, Bhide PG (2008) Compartment-specific transcription factors orchestrate angiogenesis gradients in the embryonic brain. *Nat Neurosci*.11(4):429-39.

76. Verhaak RG, Hoadley KA, Purdom E, Wang V, Qi Y, Wilkerson MD, Miller CR, Ding L, Golub T, Mesirov JP, Alexe G, Lawrence M, O'Kelly M, Tamayo P, Weir BA, Gabriel S, Winckler W, Gupta S, Jakkula L, Feiler HS, Hodgson JG, James CD, Sarkaria JN, Brennan C, Kahn A, Spellman PT, Wilson RK, Speed TP, Gray JW, Meyerson M, Getz G, Perou CM, Hayes DN (2010) Integrated genomic analysis identifies clinically relevant subtypes of glioblastoma characterized by abnormalities in PDGFRA, IDH1, EGFR, and NF1. *Cancer Cell*.17(1):98-110.

77. Vyberg M, Ulhøi BP, Teglbejaerg PS (2007) Neuronal features of oligodendrogliomas--an ultrastructural and immunohistochemical study. *Histopathology*.50(7):887-96.

78. Weigle B, Ebner R, Temme A, Schwind S, Schmitz M, Kiessling A, Rieger MA, Schackert G, Schackert HK, Rieber EP (2005) Highly specific overexpression of the transcription factor SOX11 in human malignant gliomas. *Oncol Rep*.13(1):139-44.

79. Wharton SB, Chan KK, Hamilton FA, Anderson JR (1998) Expression of neuronal markers in oligodendrogliomas: an immunohistochemical study. *Neuropathol Appl Neurobiol*.24(4):302-8.

80. Wolf HK, Buslei R, Blömmcke I, Wiestler OD, Pietsch T (1997) Neural antigens in oligodendrogliomas and dysembryoplastic neuroepithelial tumors. *Acta neuropathologica*.94(5):436-43.

81. Yamashita S, Yokogami K, Niibo T, Takeishi G, Ikeda T, Miyata S, Uehara H, Fukushima T, Nakazato Y, Takeshima H (2011) Oligodendroglial ganglioglioma. *Brain Tumor Pathol*.28(4):311-6.

82. Yung SY, Gokhan S, Jurcsak J, Molero AE, Abrajano JJ, Mehler MF (2002) Differential modulation of BMP signaling promotes the elaboration of cerebral cortical GABAergic neurons or oligodendrocytes from a common sonic hedgehog-responsive ventral forebrain progenitor species. *Proc Natl Acad Sci U S A*.99(25):16273-8.

83. Zinin N, Adameyko I, Wilhelm M, Fritz N, Uhlen P, Ernfors P, Henriksson MA (2014) MYC proteins promote neuronal differentiation by controlling the mode of progenitor cell division. *EMBO Rep*.15(4):383-91.

## Figure legends

### Figure 1. Expression of cell lineage signatures according to 1p/19q co-deletion status in anaplastic oligodendroglial tumors

**a**, schematic representation of embryonic central nervous system lineages. Neural stem cells produce neurons, becomes gliogenic progenitors after the glial switch and then produce oligodendrocytes and astrocytes. **b**, Normalized Enrichment Score obtained by Gene Set Enrichment Analysis for cell lineage signatures is presented by a color scale. Significant enrichments (False Discovery Rate<0.25) are indicated by an asterisk. **c**, human cerebral cortex at gestational week 19 (GW19) (H&E). **d**, schema of the embryonic mammalian cerebral cortex with its layers: ventricular zone containing neural stem cells, subventricular zone containing neuronal intermediate progenitors, intermediate zone containing neuronal precursors and cortical plate containing differentiating neurons. **e**, neuronal intermediate progenitors (arrowhead) in the human fetal GW19 SVZ (H&E) are identified by INSM1 immunostaining (inset in **e**). **f, g**, adult human anaplastic oligodendroglioma with tumor cell (arrowhead in **f**, H&E) and residual oligodendrocyte (arrowhead in **g**, H&E). **h**, murine cerebral cortex SVZ at embryonic day 15 and **i**, human anaplastic oligodendroglioma: both presented honey comb aspect and branched vessels.

Abbreviations. 1p/19q co-del.: 1p/19q co-deletion, APC: astrocyte precursor cell, CP: cortical plate, CTX: cerebral cortex, GE: ganglionic eminence, gliogenic prog.: gliogenic progenitors, IZ: intermediate zone, NES: Normalized Enrichment Score, NIP: neuronal intermediate progenitor, NP: neuronal precursor, NSC: neural stem cells, OPC: oligodendrocyte progenitor cell, OD3: anaplastic oligodendroglioma (grade III), SVZ: subventricular zone, VL: lateral ventricle, VZ: ventricular zone. Scale bars. C: 250  $\mu$ m, E-G: 5  $\mu$ m, H: 25  $\mu$ m, I: 50  $\mu$ m.

**Figure 2. Hierarchical clustering of tumors according to the expression of genes of the gliogenic progenitor versus NIP.**

**a**, columns correspond to tumors and lines correspond to genes.  $NIP^{high}$  subgroup contained 1p/19q co-deleted AOT clustering together with higher expression of NIP genes.  $NIP^{low}$  subgroup contained the other 1p/19q co-deleted AOT. **b**, WHO 2016 histological and integrated diagnoses and molecular markers are indicated for each tumor. Abbreviations: A3, IDH-mutant: anaplastic astrocytoma, IDH-mutant; GBM, IDH-mutant: glioblastoma, IDH-mutant; GBM, IDH-wildtype: glioblastoma, IDH-wildtype; IHC: immunohistochemical; OA3: anaplastic oligo-astrocytoma; OD3: anaplastic oligodendroglioma.

**Figure 3. INSM1 immunolabelling in anaplastic oligodendroglial tumors**

**a-c**, three sections of the same anaplastic oligodendroglial tumor of the  $NIP^{high}$  subgroup were immunolabeled for IDH1 R132H (brown signal in **a**, **c**), and INSM1 (blue signal in **b**, **c**). Some tumor cells showed cytoplasmic immunolabeling for IDH1 R132H and nuclear immunolabeling for INSM1 (**c**). **d**, **e**, immunolabeling of INSM1 (brown signal) and counterstaining (blue signal) in anaplastic oligodendroglioma of the  $NIP^{high}$  and  $NIP^{low}$  subgroups. **f**, quantification of INSM1 immunolabeling in  $NIP^{high}$  versus  $NIP^{low}$  and non 1p/19q co-deleted tumors with significant



difference ( $p=0.0163$  Kruskal-Wallis test; asterisk  $NIP^{high}$  versus  $NIP^{low}$   $p=0.0454$ ; asterisk  $NIP^{high}$  versus non 1p/19q co-deleted AOT  $p=0.0143$ ; Mann-Whitney test).

**g-i**, double immunolabelling of an anaplastic oligodendroglial tumors of the  $NIP^{high}$  subgroup by INSM1 (green, **g, i**) and SOX9 (red, **h, i**) with quantification (**j**). Both markers are expressed by two mainly exclusive tumor cell populations. **k-m**, double immunolabeling of an anaplastic oligodendroglial tumors of the  $NIP^{high}$  subgroup by INSM1 (green, **k, m**) and Ki-67 (red, **l, m**) with quantification (**n**). Most INSM1+ cells are negative for Ki-67 (open arrowhead, **f-h**) and a minority of INSM1+ cells are positive for Ki-67 (solid arrowhead, **f-h**).

Scale bars. A-C: 10 $\mu$ m, D-E: 50  $\mu$ m. G-I, K-M: 20  $\mu$ m.

**Figure 4. INSM1 expression in newly-diagnosed tumors and their relapse.**

**a, b**, H&E of a newly-diagnosed anaplastic oligodendroglioma (**a**) and its relapse (**b**). **c**, quantification of the ratio of INSM1 positive tumor cells among the total tumor cells in initial tumors and their relapse. Pairs of tumors are linked by a line. Asterisk correspond to  $p=0.03$ , paired t test. **d, e**, INSM1 immunolabeling (brown) and blue counterstaining of the newly-diagnosed (**d**) and relapsing (**e**) tumors. Scale bar: **a, b, d, e**: 100  $\mu$ m.

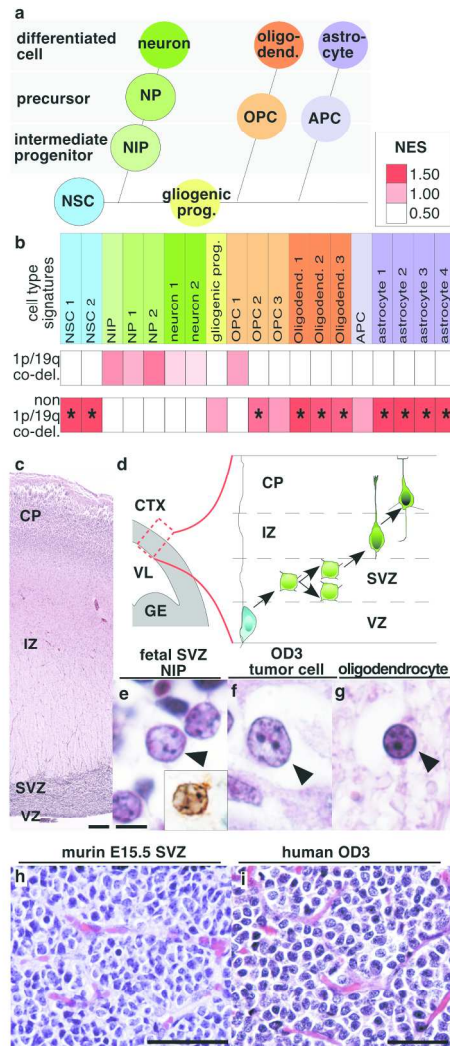

Figure 1

Figure 1

123x241mm (300 x 300 DPI)

AC

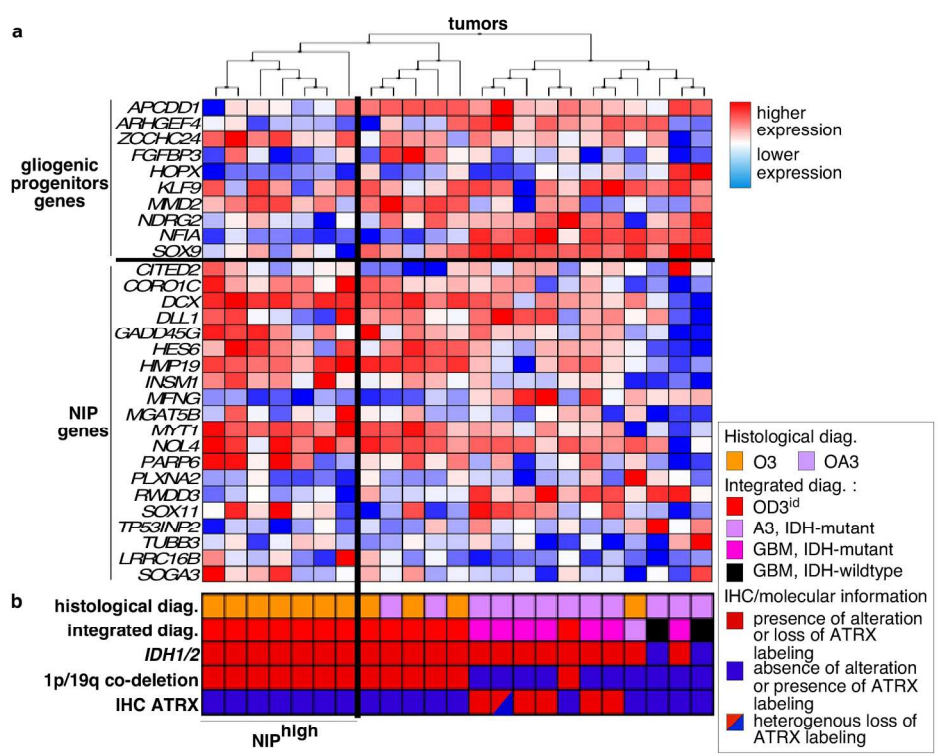

Figure 2

Figure 2

180x178mm (300 x 300 DPI)

ACCF

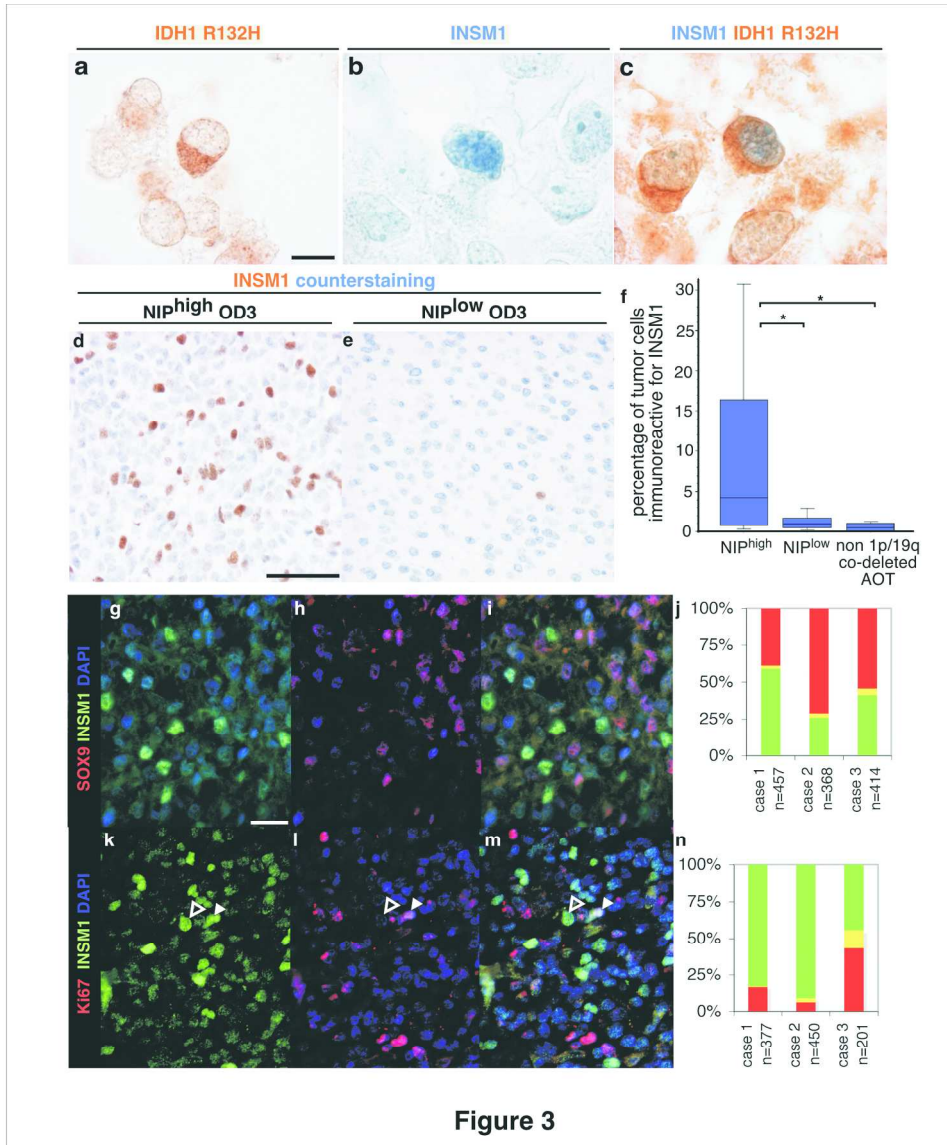

Figure 3

189x216mm (300 x 300 DPI)

AC

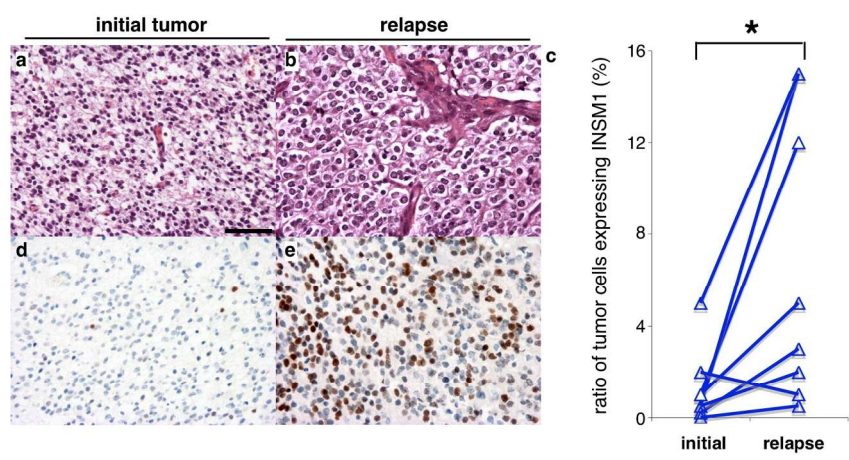

Figure 4

Figure 4

181x105mm (300 x 300 DPI)

Accepted

species	antigen	dilution	reference	provider
rabbit polyclonal	ELAVL2	1/500	14008-1-AP	Proteintech
mouse monoclonal H09	IDH1 R132H	1/50	DIA-H09	Dianova
mouse monoclonal 2E3	INA	1/100	NB300-140	Novus Biologicals
goat polyclonal	Ki67	1/80	sc-7844	Santa Cruz
mouse monoclonal	INSM1	1/250	sc-271408	Santa Cruz
rabbit polyclonal	NFIA	1/400	NBP1-81406	Novus Biological
rabbit polyclonal	SOX9	1/50	sc-20095	Santa Cruz
rabbit polyclonal	SOX11	1/100	HPA000356	Sigma-Aldrich

**Table 1.** List of primary antibodies used for immunohistochemistry

	NIP <sup>high</sup>	NIP <sup>low</sup>		
n	34	52		
age (y)	48.7 (11.1 n=34)	44.9 (11.0 n=52)	p=0.121	NS, t test
male	20	31	p=0.941	NS, chi 2
female	14	21		
frontal lobe involved	28	43	p=0.811	NS, chi 2
frontal lobe not involved	6	8		
OD3	32	45	p=0.470	NS, Fisher
OA3	2	7		
Mitoses per 10 high power fields	11.3 (7.7 n=30)	9.5 (7.0 n=47)	p=0.210	NS, Mann-Whitney
microvasc. proliferation	32	38	p=0.0142	NS, chi 2
no microvasc. proliferation	2	14		
necrosis	14	6	P=0.0034*	S, chi 2
no necrosis	20	46		
INA IHC +	33	46	p=0.236	NS, Fisher exact test
INA IHC -	1	6		
IDH mutant	30	51		(by definition)
IDH wt	1	1		
CIC mutated	14	15	p=0.244	NS, chi 2 test
CIC wt	7	16		
1p/19q co-del	34	52		(by definition)
non 1p/19q co-del.	0	0		
9p loss	9	14	p=0.963	NS, chi 2 test
9p retained	25	38		
10q loss	5	4	p=0.146	NS, Fisher test
10q retained	26	51		

**Table 2. Clinico-patho-biological characteristics of NIP<sup>high</sup> and NIP<sup>low</sup> subgroups of oligodendrogliomas**

Cases of training and validation series were gathered. Standard deviation is indicated between brackets. Number of cases is precised between brackets. The threshold of significance  $p < 0,05$  was adjusted for multiple comparison by Bonferroni method. The adjusted threshold is  $p < 0,0045$ . Abbreviations: co-del., co-deletion; IHC, immunohistochemistry ; microvasc., microvascular; NS, non significant; S, significant; wt, wildtype, y: years.

Accepted Article



Gene Symbols	Protein Names	F	R	UPL
APCDD1	Adenomatosis polyposis coli down-regulated 1 protein	cgctcctgctcagatacc	gatgaaggaggcgagaacc	23
CD44	CD44 antigen	gacaccatggacaagtttgg	cggcaggttatattcaaatcg	13
NG2	Chondroitin sulfate proteoglycan 4	gagaggcagctgagatcagaa	tgagaatacagatgtctcaggt	78
DCX	Neuronal migration protein doublecortin	aagagccctggctctatgc	tagagagctggctgctgga	78
GCSFR	Granulocyte colony-stimulating factor receptor	ccacactcaggcctttctct	tgtggggtatggctggag	27
GFAP	Glial fibrillary acidic protein	agagggacaactcggcaca	cagcctcaggttggttcat	29
IQGAP1	Ras GTPase-activating-like protein IQGAP1	tgtgcaaaattctatgcagctt	ggcagtcaccccagagatag	52
MMD2	Monocyte to macrophage differentiation factor 2	accatctcctggaagaagagc	catccggtcgaacatgtgta	31
MYC	Myc proto-oncogene protein	gctgcttagacgctggattt	taacgttgaggggcatcg	66
NANOG	Homeobox protein NANOG	agatgcctcacacggagact	tttgcgacactcttctctgc	31
NES	Nestin	tccgggctactgaaaagttc	tgtaggccctgtttctctctg	76
NFIA	Nuclear factor 1 A-type	tcgatttatattggcatactttgtg	ggctcctaattgacagctcac	20
OLIG2	Oligodendrocyte transcription factor 2	agctcctcaaatcgcaccc	atagctcgcgacgtttcg	12
PDPN	Podoplanin	aaatgtcgggaagggtactcg	agggcacagagtcagaaacg	74
POU5F1	POU domain, class 5, transcription factor 1	caatttgccaagctcctga	agatggctgtttggctgaat	35
PROM1	Prominin-1	tccacagaaatttacctacattgg	cagcagagagcagatgacca	83
SMAD1	Mothers against decapentaplegic homolog 1	tgtgtactatagctatgagctttgtga	taacatcctggcggtgta	32
SOX2	Transcription factor SOX-2	ctccgggacatgatcagc	ggtagtgtctgggacatgtgaa	3
SOX9	Transcription factor SOX-9	gtaccgcacttgacacaac	tcgtctcgttcagaagtctc	61
STAT3	Signal transducer and activator of transcription 3	ccctggattgagagtaaga	aagcggctactactgctggtc	14
TCF7L1	Transcription factor 7-like 1	ccatgaacgcctcagatgt	gagccaccatgtgaggaga	54
ZCCHC24	Zinc finger CCHC domain-containing protein 24	cctgcaactccagctatctca	gccctgtacacactgttgc	11
HPRT1	Hypoxanthine-guanine phosphoribosyltransferase	tgacctgatttatttgcatacc	cgagcaagacgttcagctct	73
TBP	TATA-box-binding protein	cggctgttaactcgtctc	cacacccaagaacagtga	3

**Supplemental Table 1. List of genes and primers for analysis of gene expression by reverse transcription and PCR.**

Gene list names	Number of genes	Cell types	References
NSC 1	243	Adult neural stem cells	(6)
NSC 2	25	Embryonic neural stem cells	(35)
NIP	39	Neuronal intermediate progenitors	(35)
NP 1	469	Neuronal precursors	(37)
NP 2	10	Neuronal precursors	(10)
Neurons 1	1717	Neurons	(11)
Neurons 2	518	Neurons	(18)
Gliogenic progenitors	9	Gliogenic neural stem cells	(33)
OPC 1	314	Oligodendroglial Progenitor cells	(18)
OPC 2	408	Oligodendroglial Progenitor cells	(66)
OPC 3	3873	Oligodendroglial Progenitor cells	(11)
Oligodend. 1	1640	Mature Oligodendrocytes	(11)
Oligodend. 2	444	Oligodendrocytes	(18)
Oligodend. 3	1857	Oligodendrocytes	(11)
APC	1030	Astrocyte precursor cells	(11)
Astrocyte 1	126	Astrocytes	(6)
Astrocyte 2	2264	Astrocytes	(11)
Astrocyte 3	919	Mature Astrocytes	(11)
Astrocyte 4	615	Astrocytes	(18)

**Supplemental Table 2.** References of gene lists used for GSEA

**Lists enriched in 1p/19q codeleted anaplastic oligodendroglial tumors**

Gene list Names	ES	NES	NOM p-val	FDR q-val	FWER p-val	RANK AT MAX
NP 2	0.812	1.196	0.274	1.000	0.638	3599
NIP	0.558	1.127	0.352	0.802	0.728	1922
OPC 1	0.356	1.067	0.318	0.679	0.787	2522
NP 1	0.309	1.008	0.449	0.624	0.839	3105
Neurons 1	0.322	0.845	0.660	0.782	0.928	2639
Neurons 2	0.327	0.771	0.725	0.767	0.960	1987

**Lists enriched in non 1p/19q codeleted anaplastic oligodendroglial tumors**

Gene list Names	ES	NES	NOM p-val	FDR q-val	FWER p-val	RANK AT MAX
Astrocyte 2	-0.560	-1.488	0.021	0.159	0.093	3945
Astrocyte 3	-0.536	-1.439	0.025	0.152	0.172	3918
Oligodend. 1	-0.440	-1.438	0.034	0.102	0.172	4115
NSC 2	-0.847	-1.432	0.014	0.082	0.182	2756
Astrocyte 4	-0.675	-1.422	0.030	0.073	0.191	2891
Astrocyte 1	-0.651	-1.415	0.012	0.065	0.201	3125
NSC 1	-0.581	-1.401	0.047	0.068	0.226	3178
Oligodend. 2	-0.538	-1.323	0.154	0.127	0.358	3741
Oligodend. 3	-0.354	-1.276	0.155	0.165	0.447	4285
OPC 2	-0.445	-1.222	0.066	0.213	0.554	1971
OPC 3	-0.304	-1.083	0.290	0.371	0.760	3540
Gliogenic progenitors	-0.562	-1.061	0.404	0.371	0.788	4590
APC	-0.343	-1.060	0.333	0.344	0.788	2988

**Supplemental Table 3.** Detailed results of GSEA analysis in the training series

Abbreviations. ES, Enrichment Score; NES, Normalized Enrichment Score; NOM p-val, Nominal p value; FDR q-val, False Discovery Rate q value; FWER p-val, Familywise-error rate p value.

**Lists enriched in 1p/19q codeleted anaplastic oligodendroglial tumors**

Gene list Names	ES	NES	NOM p-val	FDR q-val	FWER p-val	RANK AT MAX
NP 1	0.422	1.252	0.188	0.713	0.544	2224
NIP	0.626	1.192	0.285	0.490	0.645	1045
NP 2	0.775	1.191	0.296	0.327	0.645	2276
Neurons 1	0.373	0.909	0.567	0.687	0.912	2476
Neurons 2	0.336	0.740	0.777	0.807	0.972	2274

**Lists enriched in non 1p/19q codeleted anaplastic oligodendroglial tumors**

Gene list Names	ES	NES	NOM p-val	FDR q-val	FWER p-val	RANK AT MAX
APC	-0.474	-1.326	0.070	1.000	0.393	3276
NSC 1	-0.484	-1.318	0.119	0.647	0.411	3086
Astrocyte 2	-0.434	-1.227	0.206	0.748	0.558	3743
Astrocyte 4	-0.512	-1.168	0.299	0.765	0.655	3705
NSC 2	-0.643	-1.147	0.339	0.678	0.687	2321
OPC 3	-0.313	-1.027	0.391	0.889	0.813	3350
Oligodend. 2	-0.439	-1.019	0.452	0.786	0.821	4400
Oligodend. 1	-0.329	-1.018	0.446	0.689	0.821	4292
Oligodend. 3	-0.298	-1.008	0.426	0.638	0.831	4289
Astrocyte 3	-0.335	-0.885	0.635	0.801	0.914	3705
OPC 2	-0.363	-0.884	0.712	0.730	0.914	2551
Astrocyte 1	-0.395	-0.866	0.692	0.704	0.925	2000
OPC 1	-0.343	-0.846	0.692	0.687	0.943	3461
Gliogenic progenitors	-0.409	-0.703	0.830	0.853	0.976	1412

**Supplemental Table 4.** Detailed results of GSEA analysis in the validation series

Abbreviations. ES, Enrichment Score; NES, Normalized Enrichment Score; NOM p-val, Nominal p value; FDR q-val, False Discovery Rate q value; FWER p-val, Familywise-error rate p value.

**i. Gene Ontology gene lists significantly enriched in NIP<sup>high</sup> subgroup versus NIP<sup>low</sup> subgroup**

NAME	ES	NES	NOM p-val	FDR q-val	FWER p-val	RANK AT MAX
HELICASE ACTIVITY	0.622	1.982	0.002	0.008	0.010	5534
ATP DEPENDENT HELICASE ACTIVITY	0.643	1.857	0.004	0.032	0.077	5443
RNA_HELICASE_ACTIVITY	0.599	1.822	0.004	0.034	0.115	5534
DNA_HELICASE_ACTIVITY	0.711	1.782	0.000	0.047	0.199	5443
RIBONUCLEOPROTEIN_BINDING	0.687	1.737	0.010	0.065	0.321	3019
TRANSLATION_FACTOR_ACTIVITY_NUCLEIC_ACID_BINDING	0.541	1.710	0.038	0.078	0.409	6421
RNA_BINDING	0.393	1.687	0.014	0.087	0.477	6066
RNA_DEPENDENT_ATPASE_ACTIVITY	0.606	1.667	0.014	0.098	0.559	4894
HORMONE_RECEPTOR_BINDING	0.555	1.656	0.025	0.098	0.594	5966
ATP_DEPENDENT_DNA_HELICASE_ACTIVITY	0.736	1.655	0.002	0.089	0.594	5443
ATP_DEPENDENT_RNA_HELICASE_ACTIVITY	0.613	1.648	0.014	0.086	0.623	4894
NUCLEAR_HORMONE_RECEPTOR_BINDING	0.562	1.636	0.027	0.090	0.666	5966
METHYLTRANSFERASE_ACTIVITY	0.521	1.633	0.004	0.086	0.674	2924
RNA_POLYMERASE_ACTIVITY	0.634	1.625	0.032	0.087	0.704	4718
HYDROLASE_ACTIVITY_HYDROLYZING_N_GLYCOSYL_COMPOUNDS	0.652	1.588	0.029	0.118	0.818	2554
DAMAGED_DNA_BINDING	0.611	1.559	0.054	0.148	0.878	2590
TRANSLATION_REGULATOR_ACTIVITY	0.463	1.556	0.076	0.143	0.883	6421
BETA_TUBULIN_BINDING	0.574	1.555	0.027	0.136	0.885	1945
CHROMATIN_BINDING	0.626	1.548	0.026	0.138	0.899	3802
STRUCTURAL_CONSTITUENT_OF_RIBOSOME	0.577	1.541	0.082	0.140	0.920	6597
SINGLE_STRANDED_DNA_BINDING	0.510	1.541	0.065	0.134	0.920	6535
ENDONUCLEASE_ACTIVITY_GO_0016893	0.702	1.526	0.028	0.147	0.934	1929
DNA_DEPENDENT_ATPASE_ACTIVITY	0.703	1.525	0.027	0.141	0.935	5443
PROTEIN_METHYLTRANSFERASE_ACTIVITY	0.622	1.516	0.044	0.146	0.947	2843
HISTONE_METHYLTRANSFERASE_ACTIVITY	0.670	1.501	0.045	0.160	0.964	2843
TRANSLATION_INITIATION_FACTOR_ACTIVITY	0.500	1.490	0.092	0.168	0.967	6919
3_5_EXONUCLEASE_ACTIVITY	0.564	1.478	0.103	0.179	0.976	3858
RNA_SPLICING_FACTOR_ACTIVITYTRANSESTERIFICATION_MECHANISM	0.532	1.473	0.100	0.180	0.979	4610
MOTOR_ACTIVITY	0.605	1.467	0.073	0.182	0.982	455
NUCLEOTIDYLTRANSFERASE_ACTIVITY	0.438	1.463	0.057	0.182	0.984	2244
DOUBLE_STRANDED_DNA_BINDING	0.505	1.447	0.078	0.199	0.990	2590
METALLOENDOPEPTIDASE_ACTIVITY	0.579	1.446	0.061	0.195	0.990	4329
S_ADENOSYLMETHIONINE_DEPENDENT_METHYLTRANSFERASE_ACTIVITY	0.501	1.443	0.057	0.192	0.990	2843
DEOXYRIBONUCLEASE_ACTIVITY	0.500	1.442	0.091	0.188	0.991	5166
STRUCTURE_SPECIFIC_DNA_BINDING	0.446	1.436	0.066	0.191	0.992	5253
MICROTUBULE_MOTOR_ACTIVITY	0.747	1.419	0.076	0.210	0.995	455
HISTONE_ACETYLMETHYLTRANSFERASE_ACTIVITY	0.646	1.418	0.081	0.206	0.995	4837
DNA_DIRECTED_DNA_POLYMERASE_ACTIVITY	0.598	1.408	0.111	0.214	0.998	3774

**ii. Oncogenic Signalling gene lists significantly enriched in NIP<sup>high</sup> subgroup versus NIP<sup>low</sup> subgroup**

NAME	ES	NES	NOM p-val	FDR q-val	FWER p-val	RANK AT MAX
RPS14_DN.V1_DN	0.534	1.477	0.049	0.362	0.404	2383

MYC_UP.V1_UP	0.467	1.458	0.066	0.221	0.461	2441
GCNP_SHH_UP_LATE.V1_UP	0.441	1.404	0.090	0.256	0.585	2430
CSR_LATE_UP.V1_UP	0.502	1.399	0.081	0.200	0.591	3078
PRC2_EZH2_UP.V1_UP	0.479	1.376	0.078	0.200	0.640	899
GCNP_SHH_UP_EARLY.V1_UP	0.407	1.368	0.097	0.178	0.663	1138
RB_P107_DN.V1_UP	0.507	1.314	0.152	0.233	0.750	3329
RB_P130_DN.V1_UP	0.389	1.309	0.089	0.214	0.757	2034
VEGF_A_UP.V1_DN	0.457	1.281	0.140	0.231	0.798	2951
E2F1_UP.V1_UP	0.385	1.272	0.162	0.222	0.808	1756

**Supplemental Table 5. GSEA analysis of NIP<sup>high</sup> versus NIP<sup>low</sup> subgroup for Gene Ontology and Oncogenic Signalling in the validation series.**

Abbreviations. ES, Enrichment Score; NES, Normalized Enrichment Score; NOM p-val, Nominal p value; FDR q-val, False Discovery Rate q value; FWER p-val, Familywise-error rate p value.

Neuronal markers	References
INA/internexine alpha	(20, 21)
synaptophysin	(16, 38, 49, 56, 79)
chromogranin	(77)
neurofilament H	(15, 73, 79)
bêta-tubulin class III	(34),
subunit 1 of NMDAR	(80)
MYT1L, RIMS2, SNAP97, SNCB	(55)

**Supplemental Table 6. Neuronal Markers expressed in oligodendroglial tumors**

## Supplemental Figure Legends

### Supplemental Figure 1. RT-qPCR and immunohistochemistry for lineage markers of central nervous system in anaplastic oligodendroglial tumors.

**a**, schematic representation of embryonic central nervous system lineages. Neural stem cells produce neurons, becomes gliogenic progenitors after the glial switch and then produce oligodendrocytes and astrocytes. **b,c**, RT-qPCR in anaplastic oligodendroglial tumors (AOT) with or without 1p/19q co-deletion, and in control (non tumoral cerebral tissue). **b**, genes correspond to markers of the different cell types: embryonic stem cells (cyan), NSC (blue), neuronal precursors (green), gliogenic progenitors (yellow), oligodendroglial lineages (orange), and astrocytic lineage (purple). Asterisk correspond to significant Kruskal-Wallis test for global alpha risk < 0,05. **c**, pairwise comparison by Wilcoxon rank sum test of the level of expression for the markers with significant Kruskal-Wallis test. \*:  $p < 0,05$ ; \*\*:  $p < 0,01$ ; \*\*\*  $p < 0,001$ . **d-f**, NFIA immunolabeling in 1p/19q co-deleted and non 1p/19q codeleted AOT. Nuclear labeling (brown) of few cells in 1p/19q co-deleted AOT (**d**) and of most of the cells in non 1p/19q codeleted AOT (**e**). **f**, quantification of the ratio of NFIA immunolabeled tumor cells. 1p/19q co-deleted AOT have significantly lower ratio than non 1p/19q co-deleted AOT,  $p = 0.0007$ , t test. A threshold of 50% NFIA positive tumor cells predicted 1p/19q co-deletion with sensibility 89% and specificity of 92% in  $n = 33$  AOT.

Abbreviations. APC: astrocyte precursor cell, 1p/19q co-del.: 1p/19q co-deletion, ESC: embryonic stem cell, gliogenic prog.: gliogenic progenitors, NIP: neuronal intermediate progenitors, NP: neuronal precursor, NSC: neural stem cells, OPC: oligodendrocyte progenitor cell.



**Supplemental Figure 2. Internexin alpha immunolabeling.**

Internexin alpha (INA) immunolabeling was positive in adult human neurons (**a,c**), negative in adult human oligodendrocytes (**b,d**). **e,f**, double immunolabeling of INA and OLIG2 showed that oligodendrocytes are OLIG2 positive and INA negative. Embryonic murine neuronal precursors (**g**) showed INA immunolabeling as a dot (arrowhead in **g**) similarly to some tumor cells of 1p/19q co-deleted anaplastic oligodendroglial tumors (arrowhead in **h**).

**Supplemental Figure 3. Murin homologs of genes frequently mutated in 1p/19q co-deleted oligodendroglial tumors are expressed in the embryonic subventricular zone.**

**a-f**, in situ hybridization on sagittal sections were retrieved from: (i) Genepaint (Visel et al., 2004), (ii) Allen Brain Atlas (©2012 Allen Institute for Brain Science. Allen Developing Mouse Brain Atlas [Internet]. Available from: <http://developingmouse.brain-map.org>), and (iii) Brain Gene Expression Map (<http://www.stjudebgem.org>) (Magdaleno et al., 2006).

Sections are shown with rostral on the left, dorsal on the top, ventricular zone (solid arrowhead) and subventricular zone (open arrowhead) for *Cic* (**a**), *Olig2* (**b**), *Notch2* (**c**), *Tcf12* (**d**), *Fubp1* (**e**) and *Cux2* (**f**). *Olig2* and *Cux2* are shown to localize the subventricular zone. *Cic*, *Notch2*, *Fubp1* and *Tcf2* were expressed in embryonic subventricular zone. **g**, level and expression pattern of genes shown in **a-f** are summarized with gray scale (low expression in light grey and high expression in dark grey). Abbreviations: svz, subventricular zone; vz, ventricular zone.

**Supplemental Figure 4. Lineage signature expression according to 1p/19q co-deletion status in anaplastic oligodendroglial tumors of the validation series**

**a**, schematic representation of embryonic central nervous system lineages. Neural stem cells produce neurons, becomes gliogenic progenitors after the glial switch and then produce oligodendrocytes and astrocytes. **b**, Normalized Enrichment Score obtained by Gene Set Enrichment analysis for cell lineage signatures is presented by a color scale. Abbreviations. APC: astrocyte precursor cell, *codel.1p/19q*: co-deletion 1p/19q, ESC: embryonic stem cell, gliogenic prog.: gliogenic progenitors, NES: Normalized Enrichment Score, NIP: neuronal intermediate progenitors, NP: neuronal precursor, NSC: neural stem cells, OPC: oligodendrocyte progenitor cell.

**Supplemental Figure 5. Hierarchical clustering of anaplastic oligodendroglial tumors of the validation series.**

**a**, tumors were clustered according to the differential expression of genes of the gliogenic progenitor signature and neuronal intermediate progenitor signature. Columns correspond to tumors and lines correspond to genes. *NIP<sup>high</sup>* subgroup corresponded to 1p/19q co-deleted AOT clustering together with higher expression of NIP genes. *NIP<sup>low</sup>* subgroup corresponded to other 1p/19q co-deleted AOT. **b**, histology and molecular of each tumor is indicated. Abbreviations: A3, IDH-mutant: anaplastic astrocytoma, IDH-mutant; GBM, IDH-mutant: glioblastoma, IDH-mutant; GBM, IDH-wildtype: glioblastoma, IDH-wildtype; OA3, anaplastic oligo-astrocytoma; OA3, NOS: anaplastic oligo-astrocytoma, NOS; O3id: integrated diagnosis of anaplastic oligodendroglioma, IDH-mutant and 1p/19q co-deleted; OD3, anaplastic oligodendroglioma.

**Supplemental Figure 6. INSM1 immunolabeling in non tumor and tumor human tissues.**

INSM1 immunolabeling was negative in adult human cerebral cortex (**a**) and white matter (**b**). It was diffusely positive as a nuclear staining in medulloblastoma (**c**), and neuroendocrine carcinoma (**d**).

**Supplemental Figure 7.**

**a**, schema of the fetal cerebral cortex. Neural stem cells in the ventricular zone (VZ) produce neuronal intermediate progenitor (NIP) which migrate to the subventricular zone (SVZ). NIP proliferate and produce neuronal precursor which migrate through the intermediate zone (IZ) to the cortical plate (CP). In the CP, neuronal precursors differentiate into neurons. INSM1 is expressed in NIP. SOX11 and ELAVL2 are expressed from NIP to neurons.

**B**, SOX11 immunolabeling of the human fetal cerebral cortex at 13 gestation week showed prominent expression in the SVZ containing NIP (**c**), and maintained expression in neuronal precursor of IZ and neurons of CP (**d**). Scarce SOX11 immunolabeling in adult white matter (**e**) and cerebral cortex (**f**). Weak ELAVL2 immunolabeling in adult white matter glial cells (**g**) and high expression in adult cerebral cortex neurons (**h**). **i**, high expression of SOX11 in a NIP<sup>high</sup> tumor. **j**, expression score of SOX11 was non significantly higher in NIP<sup>high</sup> versus NIP<sup>low</sup> tumors ( $p=0.53$ , Mann-Whitney). **k**, high expression of ELAVL2 in a NIP<sup>high</sup> tumor. **l**, expression score of ELAVL2 was non significantly higher in NIP<sup>high</sup> versus NIP<sup>low</sup> tumors ( $p=0.43$ , Mann-Whitney test). **m-o**, consecutive sections of a NIP<sup>high</sup> tumor were immunolabeled for INSM1 (**m**), SOX11 (**n**) and ELAVL2 (**o**); some areas of the tumor showed a high co-expression of INSM1, SOX11 and ELAVL2 (arrowheads in **m-o**).

Abbreviations: CP: cortical plate, IZ: intermediate zone, SVZ: subventricular zone, VZ: ventricular zone.

**Supplemental Figure 8.**

Kaplan-Meier survival curves and p value of log-rank test are shown for the variables: (a) age ( $n_{\text{age}<45\text{y}}=38$ ,  $n_{\text{age}>45\text{y}}=48$ ), (b) necrosis ( $n_{\text{no necrosis}}=65$ ,  $n_{\text{necrosis}}=21$ ), (c) microvascular proliferation ( $n_{\text{no microvascular proliferation}}=16$ ,  $n_{\text{microvascular proliferation}}=70$ ), and (d) NIP<sup>high</sup> versus NIP<sup>low</sup> groups ( $n_{\text{NIPhigh}}=34$ ,  $n_{\text{NIPlow}}=52$ ).

Accepted Article



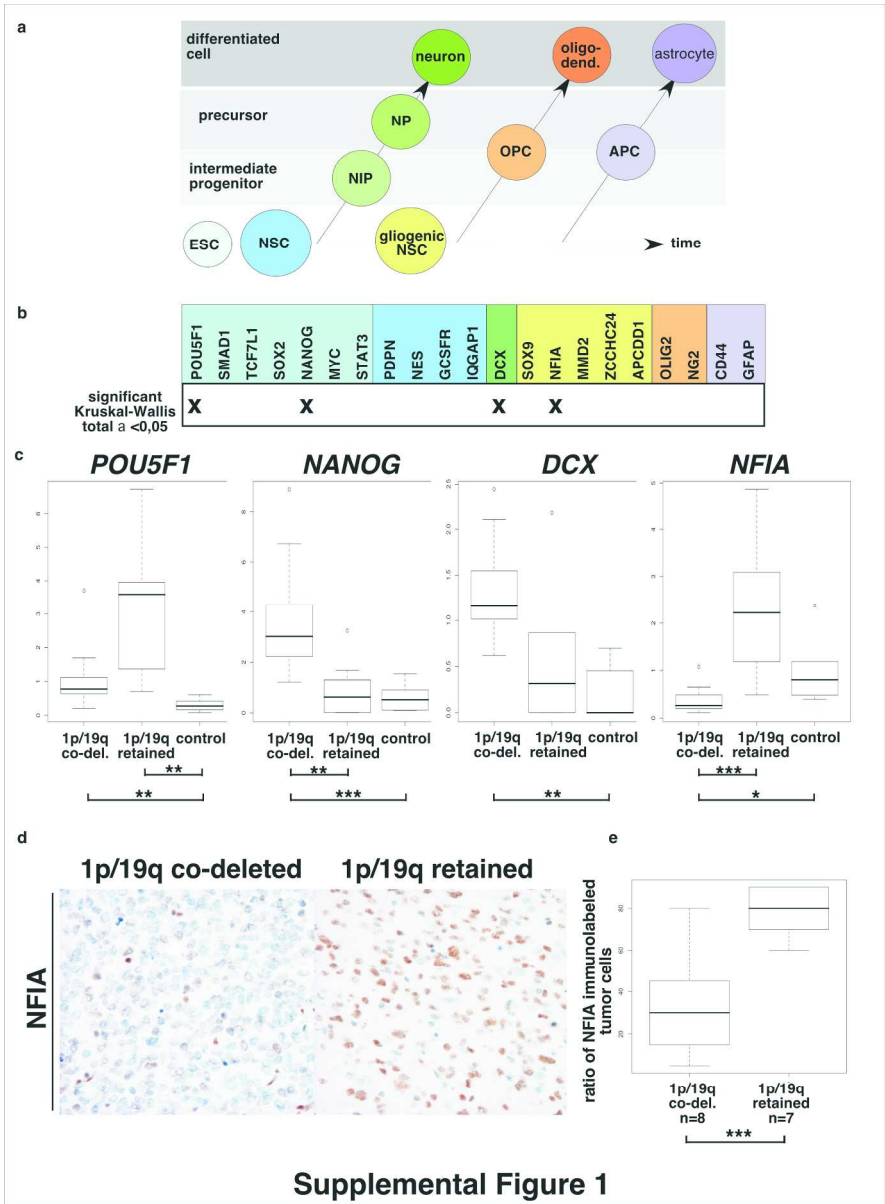

189x257mm (300 x 300 DPI)

AC



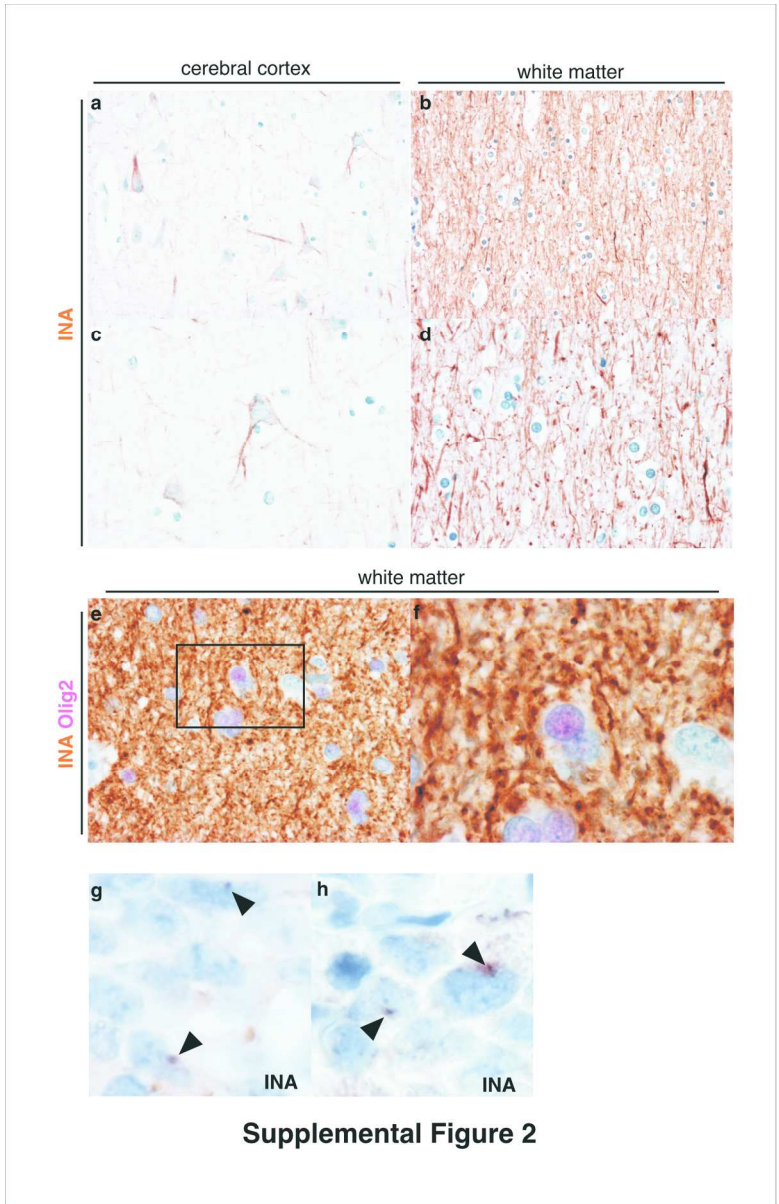

175x215mm (300 x 300 DPI)

AC



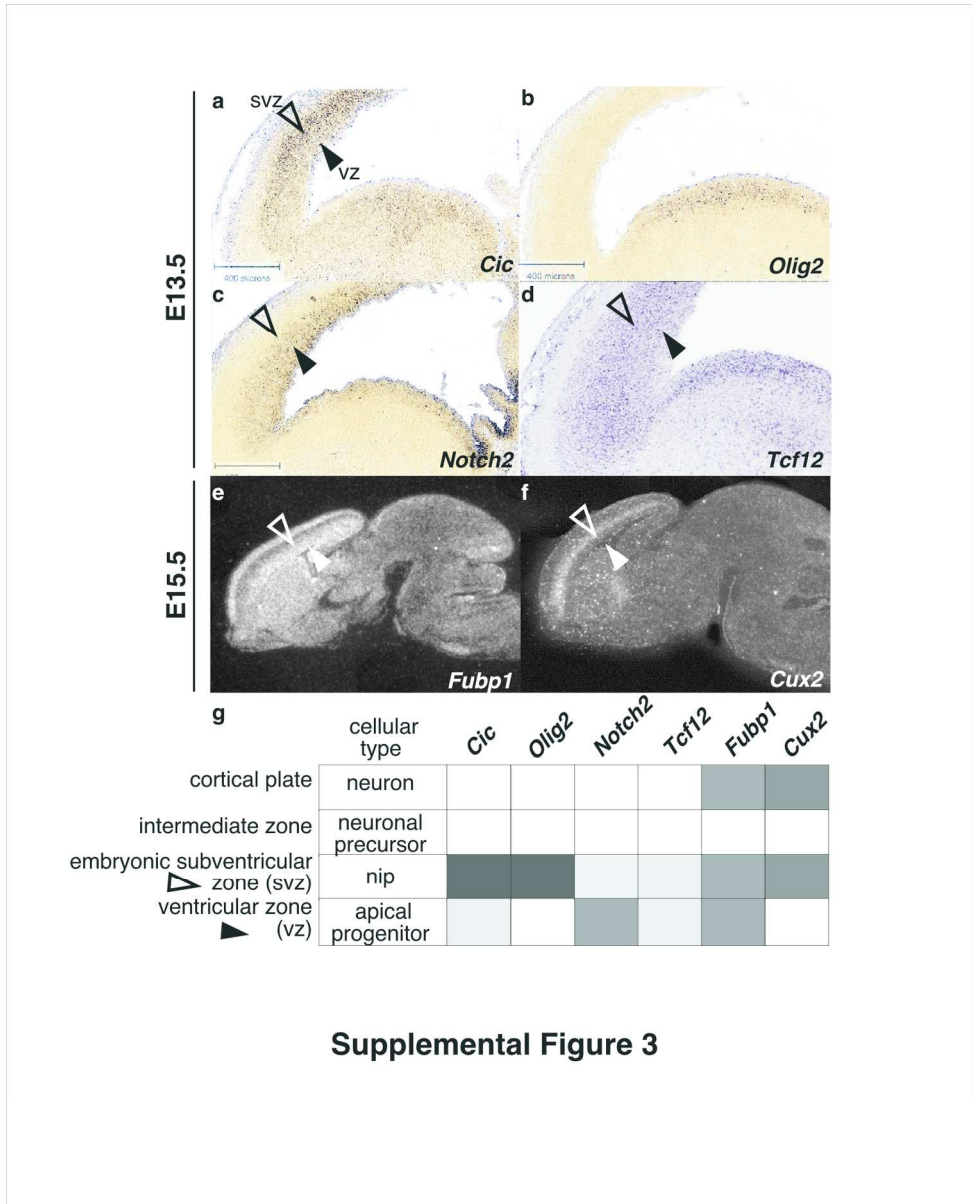

156x194mm (300 x 300 DPI)

AC



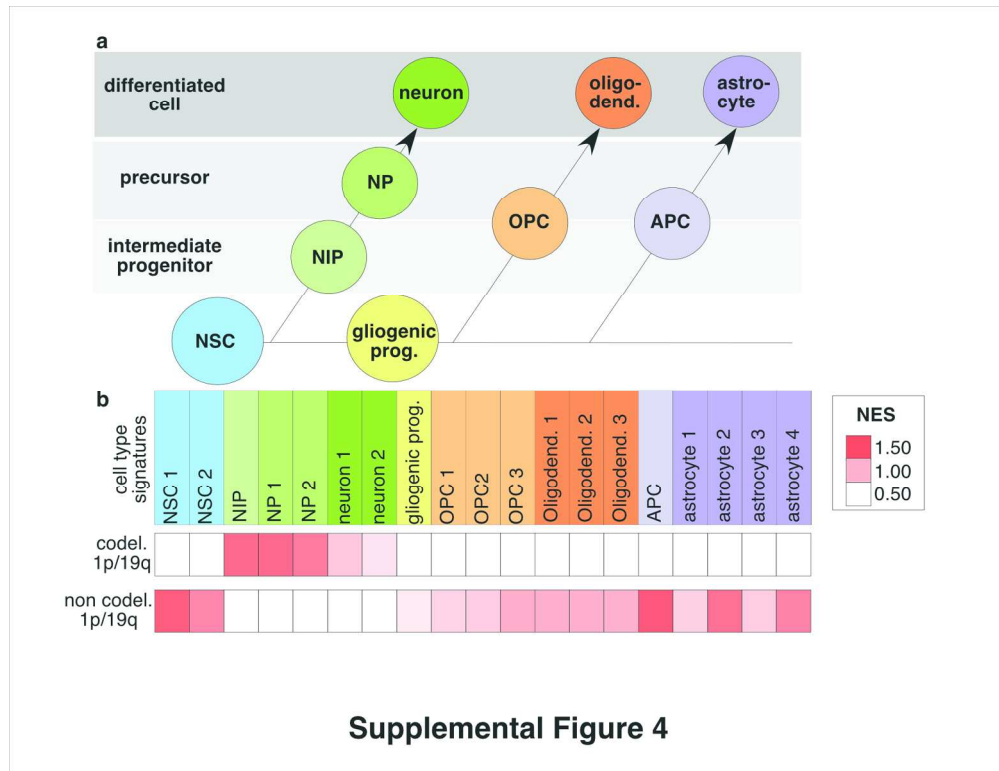

165x127mm (300 x 300 DPI)

Accep1

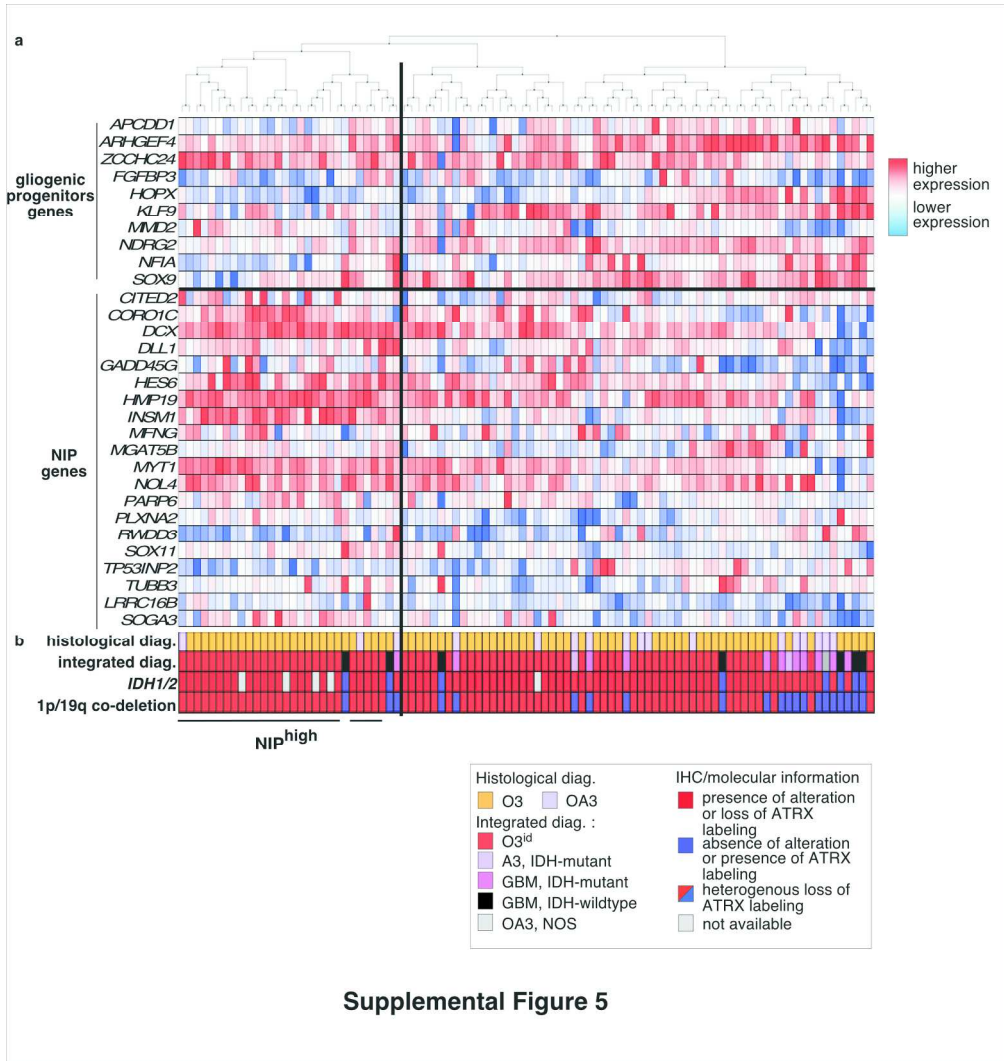

Supplemental Figure 5

199x210mm (300 x 300 DPI)

Acc



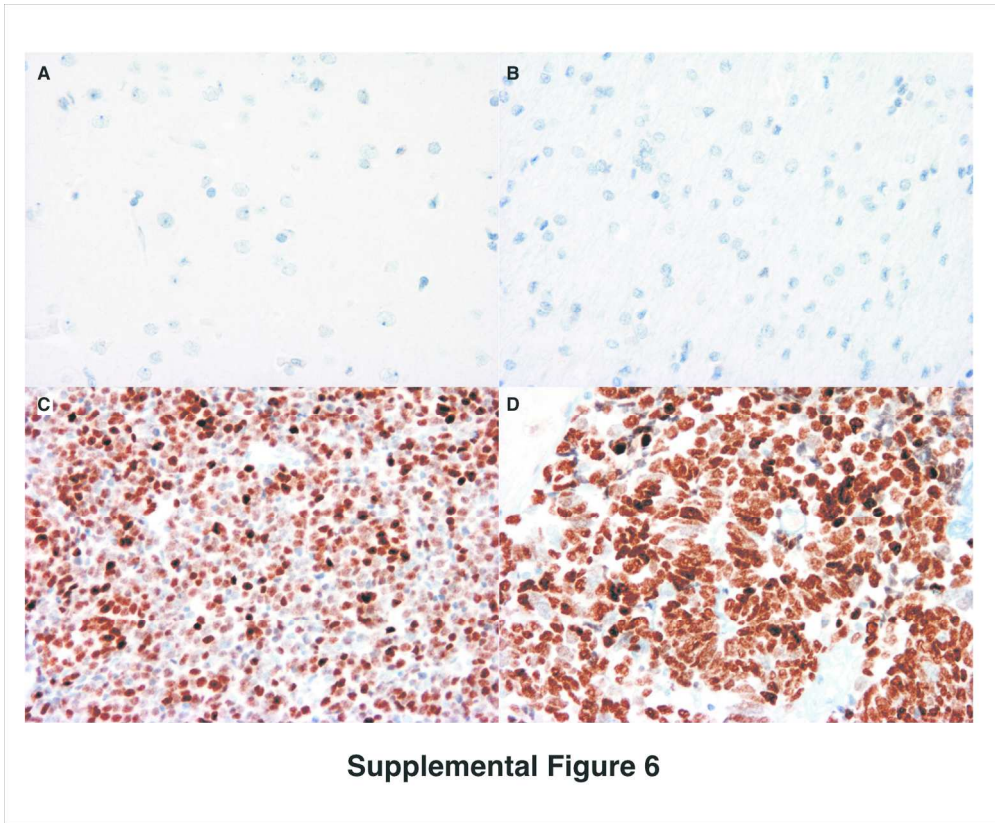

169x139mm (300 x 300 DPI)

Accep



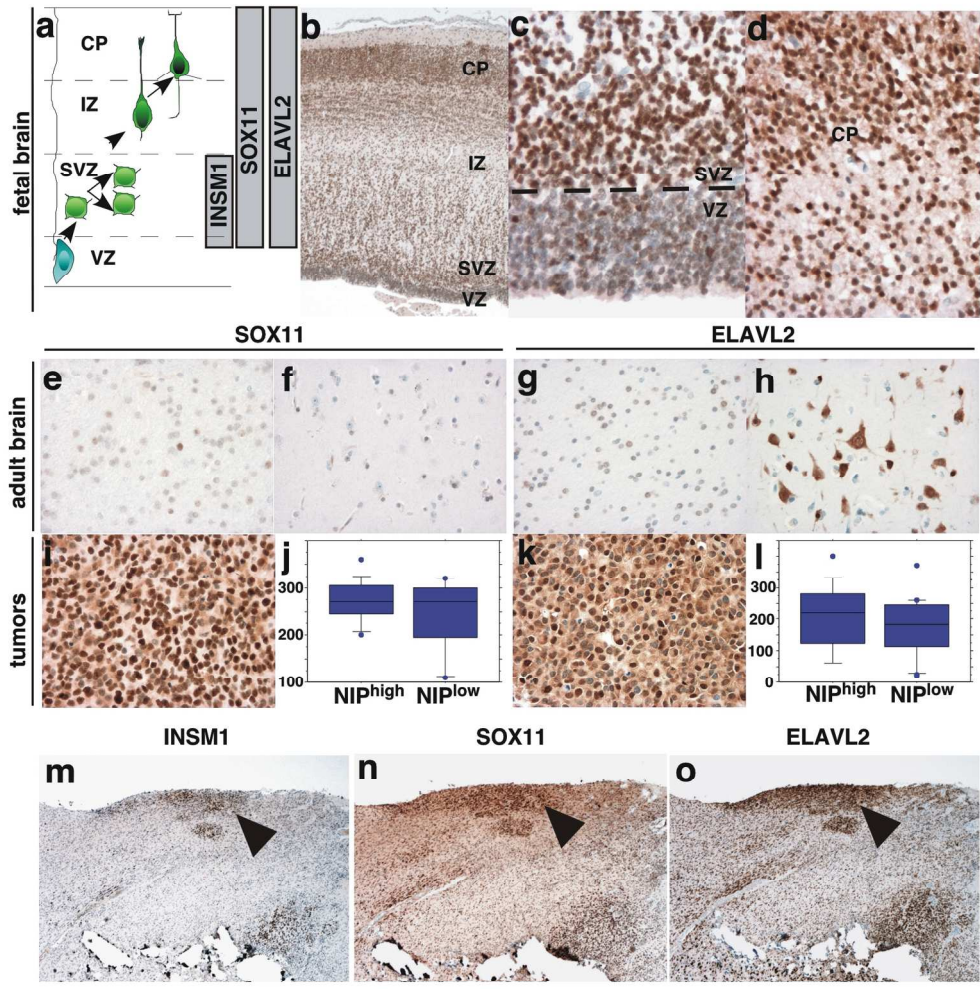

Supplemental Figure 7

161x178mm (300 x 300 DPI)

Acc



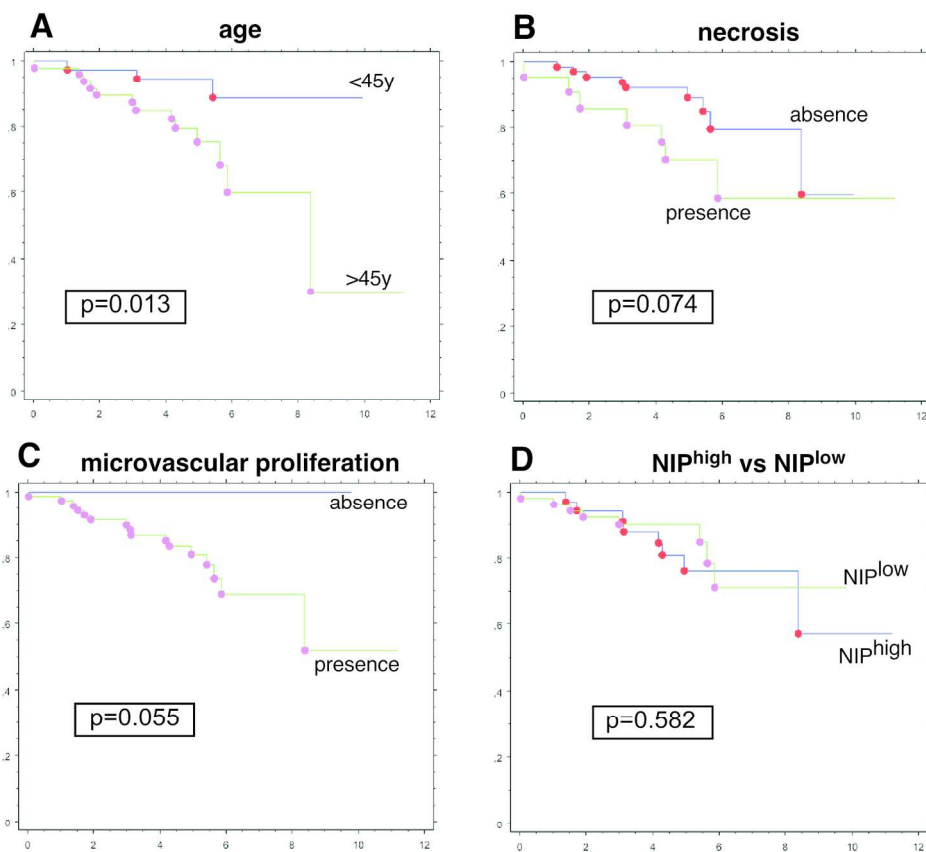

Supplemental Figure 8

169x178mm (300 x 300 DPI)

ACC