



HAL
open science

Interstitial lung disease-related pneumomediastinum in COVID-19 patients

Kim Blanc, Nicolas Bonnet, Elise Ouedraogo, Michel Arnaout, Maxime Patout, Yacine Tandjaoui-Lambiotte

► **To cite this version:**

Kim Blanc, Nicolas Bonnet, Elise Ouedraogo, Michel Arnaout, Maxime Patout, et al.. Interstitial lung disease-related pneumomediastinum in COVID-19 patients. ERJ Open Research, 2021, 7, pp.00014-2021. 10.1183/23120541.00014-2021 . hal-03170900

HAL Id: hal-03170900

<https://hal.sorbonne-universite.fr/hal-03170900>

Submitted on 16 Mar 2021

HAL is a multi-disciplinary open access archive for the deposit and dissemination of scientific research documents, whether they are published or not. The documents may come from teaching and research institutions in France or abroad, or from public or private research centers.

L'archive ouverte pluridisciplinaire **HAL**, est destinée au dépôt et à la diffusion de documents scientifiques de niveau recherche, publiés ou non, émanant des établissements d'enseignement et de recherche français ou étrangers, des laboratoires publics ou privés.



Interstitial lung disease-related pneumomediastinum in COVID-19 patients

To the Editor:

We read with interest the work of LEMMERS *et al.* [1] published recently in this journal. We also found that spontaneous pneumomediastinum is an uncommon presentation of severe coronavirus disease 2019 (COVID-19) patients. The mechanisms of pneumomediastinum remain unclear [2]. From March 2020 to November 2020 we identified eight patients with pneumomediastinum at intensive care unit admission among 401 COVID-19 patients in two Seine-Saint-Denis hospitals in the Paris (France) area. Neither risk factor nor underlying respiratory disease was identified in these patients. Spontaneous pneumomediastinum occurred without mechanical ventilation (neither noninvasive nor invasive) for four patients and on the day following tracheal intubation despite lung-protective invasive ventilation for the others. Tracheal and bronchial integrity was verified by direct bronchoscopic examination and high-resolution chest computed tomography. As reported by LEMMERS *et al.* [1], plateau pressure was constantly <25 cmH₂O in the four patients under invasive mechanical ventilation, suggesting that pneumomediastinum were not related to barotrauma or traumatic tracheal intubation.

A similar observation was made in patients with severe acute respiratory syndrome in 2003 [3], but no physiopathological mechanism was identified. We here propose a hypothesis to explain pneumomediastinum in severe acute respiratory syndrome coronavirus 2 (SARS-CoV-2) infection. Some patients with severe COVID-19 present extensive ground-glass opacities which contribute to hypoxaemia, but also reflect the intense inflammatory process occurring in the lung (figure 1). The inflammation can generate a retractive process illustrated by the bronchiectasis and the pneumomediastinum. Such a phenomenon is also seen in acute exacerbation of idiopathic pulmonary fibrosis [4], pleuroparenchymal fibroelastosis or melanoma-differentiation-associated protein 5 related interstitial lung diseases [5]. The high speed of inflammation installation and lung architectural change in these conditions could possibly explain the onset of pneumomediastinum.

In COVID-19 patients with pneumomediastinum, we believe that physicians should consider initiation of anti-inflammatory treatment to stop retractive processes and should not refrain from using steroids for SARS-CoV-2 pneumonia.

Kim Blanc^{1,2}, Nicolas Bonnet³, Elise Ouedraogo^{4,5}, Michel Arnaout⁶, Maxime Patout^{7,8} and Yacine Tandjaoui-Lambiotte^{3,9}

¹Intensive Care Unit, André Grégoire Hospital, Montreuil, France. ²Pulmonology Dept, André Grégoire Hospital, Montreuil, France. ³Intensive Care Unit, Avicenne Hospital, AP-HP, Bobigny, France. ⁴Sorbonne Paris Nord University, Bobigny, France. ⁵Infectious Diseases Dept, Avicenne Hospital, AP-HP, Bobigny, France. ⁶Intensive Care Unit, Antony Private Hospital, Antony, France. ⁷Sleep Diseases Dept R3S, Pitié-Salpêtrière Hospital, AP-HP, Paris, France. ⁸INSERM, UMRS1158 Experimental and Clinical Respiratory Neurophysiology, Paris, France. ⁹INSERM U1272 Hypoxia and Lung, Bobigny, France.



@ERSpublications

Pneumomediastinum in severe #COVID19 presentations could be due to a lung parenchymal retractive process generated by intense inflammation as in acute exacerbation of idiopathic pulmonary fibrosis or MDA-5 acute interstitial lung disease <https://bit.ly/3qzBYMW>

Cite this article as: Blanc K, Bonnet N, Ouedraogo E, *et al.* Interstitial lung disease-related pneumomediastinum in COVID-19 patients. *ERJ Open Res* 2021; 7: 00014-2021 [<https://doi.org/10.1183/23120541.00014-2021>].

Copyright ©The authors 2021. This version is distributed under the terms of the Creative Commons Attribution Non-Commercial Licence 4.0. For commercial reproduction rights and permissions contact permissions@ersnet.org





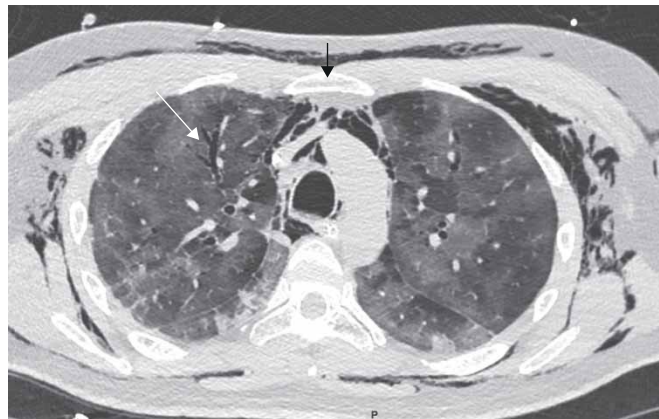

FIGURE 1 Ground-glass opacities in severe coronavirus disease 2019 reflect the intense inflammatory process occurring in the lung. The inflammation can generate a retractive process illustrated by the bronchiectasis (white arrow) and the pneumomediastinum (black arrow).

Correspondence: Yacine Tandjaoui-Lambiotte, Intensive Care Unit, Avicenne Hospital, AP-HP, 125 rue de Stalingrad, Bobigny 93000, France. E-mail: yacine.tandjaoui-lambiotte@aphp.fr

Received: 11 Jan 2021 | Accepted: 14 Jan 2021

Conflict of interest: K. Blanc has nothing to disclose. N. Bonnet has nothing to disclose. E. Ouedraogo has nothing to disclose. M. Arnaout has nothing to disclose. M. Patout reports personal fees and nonfinancial support from Resmed, Philips Respironics and Asten, outside the submitted work. Y. Tandjaoui-Lambiotte has nothing to disclose.

References

- 1 Lemmers DHL, Abu Hilal M, Bnà C, *et al.* Pneumomediastinum and subcutaneous emphysema in COVID-19: barotrauma or lung frailty? *ERJ Open Res* 2020; 6: 00385-2020.
- 2 Zhou C, Gao C, Xie Y, *et al.* COVID-19 with spontaneous pneumomediastinum. *Lancet Infect Dis* 2020; 20: 510.
- 3 Chu CM, Leung YY, Hui JYH, *et al.* Spontaneous pneumomediastinum in patients with severe acute respiratory syndrome. *Eur Respir J* 2004; 23: 802–804.
- 4 Colombi D, Ehlers-Tenenbaum S, Palmowski K, *et al.* Spontaneous pneumomediastinum as a potential predictor of mortality in patients with idiopathic pulmonary fibrosis. *Respiration* 2016; 92: 25–33.
- 5 Kotsiou OS, Daniil Z, Gourgoulialis KI. Pneumomediastinum in MDA5-associated clinically amyopathic dermatomyositis. *Rheumatol Adv Pract* 2017; 1: rlx003.