



HAL
open science

Multiparametric characterization of white matter alterations in early stage Huntington disease

Isaac M Adanyeguh, Francesca Branzoli, Cécile Delorme, Aurélie Méneret, Marie-Lorraine Monin, Marie-Pierre Luton, Alexandra Durr, Emanoel Sabidussi, Fanny Mochel

► **To cite this version:**

Isaac M Adanyeguh, Francesca Branzoli, Cécile Delorme, Aurélie Méneret, Marie-Lorraine Monin, et al.. Multiparametric characterization of white matter alterations in early stage Huntington disease. *Scientific Reports*, 2021, 11, pp.13101. 10.1038/s41598-021-92532-1 . hal-03272130

HAL Id: hal-03272130

<https://hal.sorbonne-universite.fr/hal-03272130v1>

Submitted on 28 Jun 2021

HAL is a multi-disciplinary open access archive for the deposit and dissemination of scientific research documents, whether they are published or not. The documents may come from teaching and research institutions in France or abroad, or from public or private research centers.

L'archive ouverte pluridisciplinaire **HAL**, est destinée au dépôt et à la diffusion de documents scientifiques de niveau recherche, publiés ou non, émanant des établissements d'enseignement et de recherche français ou étrangers, des laboratoires publics ou privés.



OPEN

Multiparametric characterization of white matter alterations in early stage Huntington disease

Isaac M. Adanyeguh^{1,5}, Francesca Branzoli^{1,2,5}, Cécile Delorme³, Aurélie Méneret^{1,3}, Marie-Lorraine Monin¹, Marie-Pierre Luton¹, Alexandra Durr¹, Emanuel Sabidussi¹ & Fanny Mochel^{1,4}✉

Huntington's disease (HD) is a monogenic, fully penetrant neurodegenerative disorder. Widespread white matter damage affects the brain of patients with HD at very early stages of the disease. Fixel-based analysis (FBA) is a novel method to investigate the contribution of individual crossing fibers to the white matter damage and to detect possible alterations in both fiber density and fiber-bundle morphology. Diffusion-weighted magnetic resonance spectroscopy (DW-MRS), on the other hand, quantifies the motion of brain metabolites *in vivo*, thus enabling the investigation of microstructural alteration of specific cell populations. The aim of this study was to identify novel specific microstructural imaging markers of white matter degeneration in HD, by combining FBA and DW-MRS. Twenty patients at an early stage of HD and 20 healthy controls were recruited in a monocentric study. Using diffusion imaging we observed alterations to the brain microstructure and their morphology in patients with HD. Furthermore, FBA revealed specific fiber populations that were affected by the disease. Moreover, the mean diffusivity of the intra-axonal metabolite *N*-acetylaspartate, co-measured with *N*-acetylaspartylglutamate (tNAA), was significantly reduced in the corpus callosum of patients compared to controls. FBA and DW-MRS of tNAA provided more specific information about the biological mechanisms underlying HD and showed promise for early investigation of white matter degeneration in HD.

Huntington disease (HD) is a rare and severe autosomal dominant neurodegenerative disorder caused by an expansion of cytosine–adenine–guanine trinucleotide (CAG) repeats in the Huntingtin (*HTT*) gene¹. One of the most targeted brain abnormalities in HD is gray matter atrophy, which mostly involves subcortical gray matter structures, but also several cortical regions including frontal and parietal lobes^{2,3}. In the last decade, several studies employing either structural or diffusion magnetic resonance imaging (MRI) have underscored the role of white matter (WM) degeneration in the pathophysiology of HD, showing evidence of widespread WM atrophy⁴, as well as abnormalities in several WM pathways, including striatal projection fibers and the corpus callosum^{5–7}.

Diffusion MRI enables the investigation of WM microstructural alterations and provides useful insights into the pathological processes underlying brain atrophy. Diffusion tensor imaging (DTI) has been widely used to explore WM microstructural changes in HD and alterations have been observed in several brain regions including the corpus callosum, corona radiata, internal and external capsules, thalamic radiations, corticospinal tract, the cingulate gyrus and longitudinal fasciculus^{8–11}. Most studies have reported reduced fractional anisotropy (FA) and elevated mean diffusivity (MD) in the WM of patients with HD compared to controls, suggesting axonal degeneration. Loss of axonal integrity has been linked with clinical disability and has been proposed to represent an early marker of neurodegeneration in HD^{12,13}. DTI metrics are nevertheless non-specific markers of WM degeneration and do not allow the identification of precise mechanisms of the underlying axonal pathology. In particular, DTI suffers from the confounding effect of crossing fibers, which may artificially reduce FA values. In addition, DTI does not enable the separation between intra- and extra-cellular water components; therefore, the observed changes cannot be attributed to specific biological processes¹⁴. Given that up to 90% of WM voxels may

¹INSERM U 1127, CNRS UMR 7225, Sorbonne Universités, UPMC Univ Paris 06 UMR S 1127, Institut du Cerveau Et de La Moelle Épineuse, ICM, 75013 Paris, France. ²Center for Neuroimaging Research (CENIR), Institut du Cerveau Et de La Moelle Épineuse, 75013 Paris, France. ³Department of Neurology, AP-HP, Pitié-Salpêtrière University Hospital, Paris, France. ⁴Department of Genetics, Center for Neurometabolic Diseases, AP-HP, La Pitié-Salpêtrière University Hospital, 47 Boulevard de l'Hôpital, 75013 Paris, France. ⁵These authors contributed equally: Isaac M. Adanyeguh and Francesca Branzoli. ✉email: fanny.mochel@upmc.fr

contain more than one fiber population¹⁵, assessing both microscopic fiber density and macroscopic changes in fiber bundle morphology can provide additional insights on the processes contributing to WM degeneration¹⁶. Fixel-based analysis (FBA) is a novel whole-brain higher-order model of fiber estimation that incorporates the constrained spherical deconvolution (CSD) approach to compare specific fiber population in a voxel, known as fixel¹⁶. Alterations in tissue microstructure evaluated with FBA can be attributed to a reduced amount of intra-axonal volume (fiber density, FD), to a similar fiber density but reduced total area occupied by the axons (fiber-bundle cross-section, FC), or to a combination of both processes (fiber density and cross-section, FDC)¹⁶. This method thus overcomes the limitations associated with other diffusion MRI approaches that cannot differentiate between multiple fiber populations in a single voxel^{15,17}, which is of crucial relevance especially in brain regions with crossing fibers. Remarkably, a previous study recently showed that FBA metrics may outperform DTI metrics in spinocerebellar ataxia, another group of polyglutamine disorders¹⁸.

A complementary approach to diffusion MRI for the investigation of WM alterations is diffusion-weighted MR spectroscopy (DW-MRS). DW-MRS is a promising technique that allows measuring the diffusivity of several intra-cellular metabolites *in vivo*^{19,20}. Thanks to the specific compartmentalization of brain metabolites in different cell types, this method provides information on microstructural and metabolic alterations of specific cell populations in brain tissue, notably neurons and glia, without confounding effects from the extra-cellular space. In particular, the diffusion of the intra-neuronal metabolite *N*-acetylaspartate was suggested as a marker of intra-axonal damage before irreversible loss in multiple sclerosis²¹.

In this study, we aimed at investigating WM degeneration in HD by combining two novel approaches for tissue microstructural characterization. For this purpose, we employed FBA at 3 T in a cohort of 20 patients with HD, compared with 20 age- and gender-matched healthy controls. Furthermore, because the corpus callosum was suggested to be one of the WM regions that is affected earlier in HD²², we quantified metabolite diffusivity in this region using DW-MRS.

Results

Alterations in DTI metrics. Diffusion data was not acquired for one patient with HD due to important motion artifact during data acquisition. The average motion and total outliers were comparable between patient and control groups (Supplementary Fig. 1). TBSS analyses of DTI metrics showed patterns of altered microstructure in the brain of patients with HD. Compared to controls, patients showed significantly ($p < 0.05$) reduced FA and increased MD and RD in several brain regions including the corpus callosum, corticospinal tract, pontine crossing and cerebellar peduncles (Fig. 1). These alterations significantly ($p < 0.05$) correlated with clinical metrics – UHDRS and CAP (Table 1).

Fixel-specific characterization. Compared to controls, patients showed significantly ($p < 0.05$) reduced fiber density especially in the corticospinal tract (Fig. 2). While fiber density changes were limited in patients with HD, FC and FDC were significantly reduced in the corticospinal tract, cerebellar peduncles, pontine crossing tracts, internal and external capsules, medial lemniscus, cerebral peduncles, sagittal stratum, and corona radiata (Fig. 2). Furthermore, patients with HD displayed decreased FDC in the fornix/stria terminalis and the corpus callosum. Moreover, FC and FDC showed significant ($p < 0.05$) correlations with clinical metrics – UHDRS and CAP (Table 1).

Metabolite diffusion. The average diffusivity of tNAA was reported in 13 controls and 15 patients, while the average diffusivity of tCho was reported in 7 controls and 10 patients. The average diffusivity of tNAA was significantly lower ($p = 0.017$) in the corpus callosum of patients with HD compared to healthy controls (Fig. 3a). There was no significant difference in the average diffusivity of tCho (Fig. 3a). Average tNAA diffusivity correlated negatively with CAG length ($r = -0.505$, $p = 0.046$) but did not correlate with the DTI and FBA metrics extracted from the corpus callosum. Average diffusivity of tCr was not reported since more than half of the data did not pass the quality check determined by the Cramér–Rao lower bounds estimated errors of metabolite quantification.

Discussion

In order to achieve a specific *in vivo* characterization of WM axonal pathology in patients with HD, we applied for the first time in this disease two innovative methods – FBA and DW-MRS. FBA allowed us to explore alterations in individual WM fiber populations within the imaging voxels, and revealed significant reductions in the fiber density (FD), fiber-bundle cross-section (FC) and the fiber density and cross-section (FDC) metrics in several WM regions, including the corpus callosum, of patients with HD compared to controls. On the other hand, DW-MRS enabled the evaluation of cell-specific intra-cellular damage contributing to WM degeneration in HD by quantifying the diffusion of brain metabolites in intra-cellular compartments. Using DW-MRS, we observed significantly lower tNAA diffusivity in the corpus callosum of HD patients, suggesting early axonal alterations in this region.

In this study, we focused on WM microstructural alterations in HD, as WM degeneration processes have been suggested as already on-going in premanifest HD subjects²². In particular, the corpus callosum has been proposed to play a crucial role in HD disability as the primary cortical projection system connecting the two hemispheres²³. Callosal microstructural abnormalities were observed in premanifest carriers and early symptomatic HD using both DTI and higher order diffusion models²², and these changes were correlated with clinical measures, thus pointing out the role of disrupted inter-hemispheric connection in the clinical disability in HD. However, the precise biological mechanisms of WM degeneration are still not fully understood.

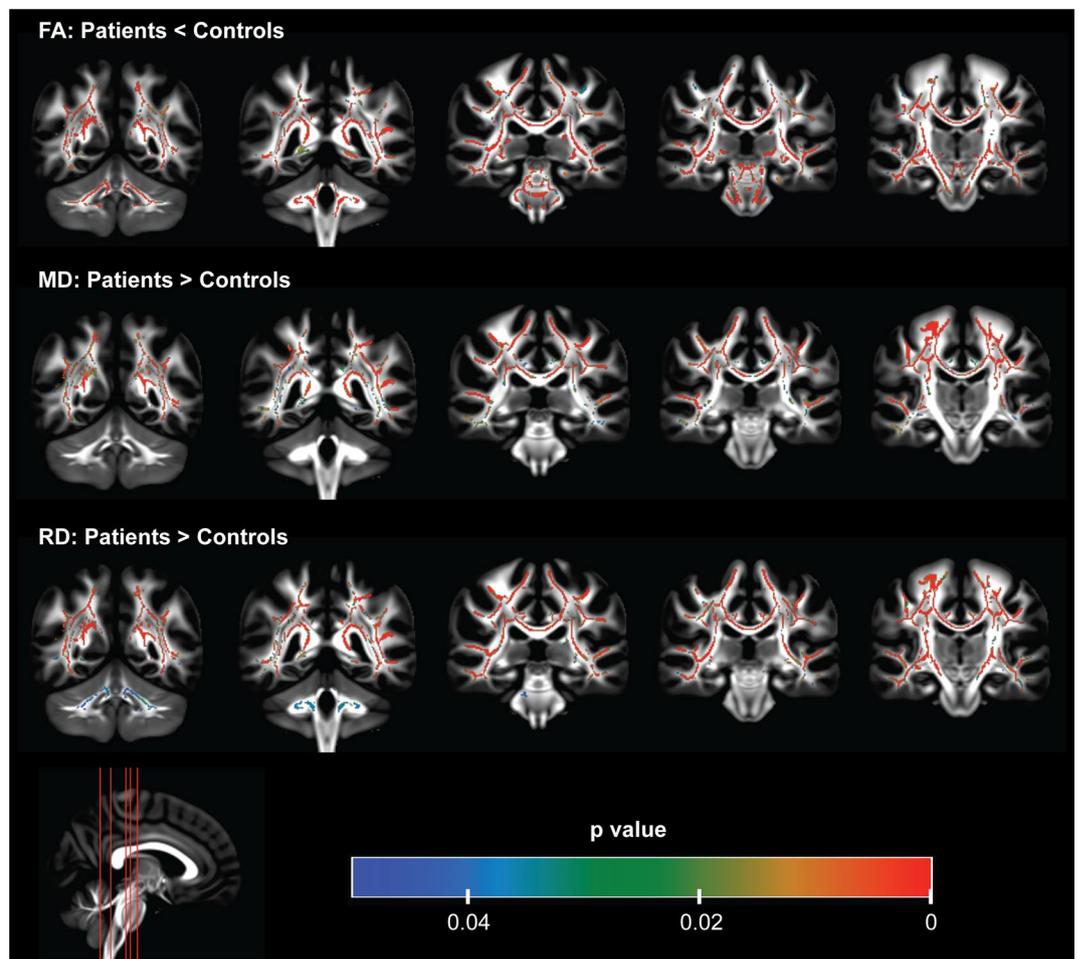

Figure 1. Diffusion tensor analysis showing altered brain white matter microstructure in patients with HD using tract-based spatial statistics. Reduced fractional anisotropy (FA), increased mean diffusivity (MD) and increased radial diffusivity (RD) were observed in the corpus callosum, sagittal stratum, thalamic radiation bundle, superior longitudinal fasciculus, external and internal capsules, corona radiata, and the cingulum. FA was also reduced in the corticospinal tract, and pontine crossing tract. FA and MD were also altered in the cerebellar and cerebral peduncles. The color bar represents significant regions ($p < 0.05$) of alterations in DTI metrics.

Decrease in FA and increase in MD and RD have been reported in patients with HD compared to controls in several WM regions, including the corpus callosum^{5,8,11}. Our DTI results are therefore in line with previous reports. Differences in DTI metrics may reflect several pathological abnormalities, such as demyelination, reduction in the number of axons, alterations in fiber organization, or a combination of different processes. The major disadvantage of DTI however is that it is prone to some level of uncertainty in its biological interpretation¹⁷. Also, the simplistic unimodal Gaussian approximation, which assumes a single fiber bundle in a voxel, presents several pitfalls such as stochastic and deterministic errors when it is used to reconstruct the fibers pathways¹⁷, making it difficult to attribute a specific biological meaning to the observed changes. Advanced methods based on higher-order modeling allow for a more specific characterization of WM microstructure. Among these, neurite orientation dispersion and density imaging (NODDI)²⁴ provides information on fiber density and dispersion, as well as free water component, within the imaging voxel, reducing the confounding effects associated with atrophy-related changes in extra-cellular compartments. Using the NODDI approach, reduced axonal density was recently observed in several WM regions of premanifest HD subjects compared to controls and these alterations were found to correlate with measures of disease progression in the corpus callosum²². However, results obtained using NODDI do not include information related to specific fiber populations within a voxel. In other words, it shares similar limitations as DTI.

In contrast, the CSD algorithm^{25,26} that is incorporated in the FBA pipeline accounts for non-WM tissue and allows the extraction of multiple fibers and their orientations. With this method, interconnected fixels are identified to show clusters of fiber pathways that are significantly different between the populations under investigation. In effect, FBA attributes observed changes to specific fiber populations within a voxel and it does so by describing the changes within a voxel and across voxels. In this study, FBA showed decrease in FD, FC and FDC in several regions in patients with HD, particularly in the corticospinal tract (CST). The CST is the pathway that is linked

Region	FA		MD		RD		FC		FDC	
	r	p	r	p	r	p	r	p	r	p
UHDRS										
CC	-0.82	0.001	0.82	<0.001	0.85	<0.001	-	-	-0.56	0.212
CR	-0.52	0.202	0.68	0.019	0.66	0.036	-0.28	1.44	-0.45	0.322
PTR	-0.67	0.039	0.63	0.037	0.72	0.012	-0.09	0.727	-	-
SST	-0.78	0.020	0.37	0.153	0.62	0.054	-0.45	0.631	-0.65	0.071
EC	-0.84	0.001	0.68	0.021	0.81	0.001	-0.67	0.044	-0.74	0.011
Cing	-0.73	0.015	0.46	0.150	0.66	0.005	-	-	-0.52	0.235
Fx_ST	-0.87	<0.001	-	-	0.8	0.002	-	-	-0.62	0.102
SLF	-0.72	0.002	0.77	0.003	0.8	0.002	-	-	-	-
CAP										
CP	-0.69	0.037	-	-	0.35	1.419	-0.52	0.223	-0.65	0.046
PCT	-0.56	0.244	-	-	-	-	-0.38	0.283	-0.53	0.205
mLEM	-0.69	0.039	-	-	0.47	0.646	-0.62	0.089	-0.76	0.006
IC	-0.15	1.152	0.25	1.741	0.24	1.473	-0.74	0.010	-0.70	0.020
SST	-0.40	0.766	-0.10	0.704	0.13	0.636	-0.61	0.080	-0.71	0.019
EC	-0.60	0.164	0.36	1.161	0.50	0.507	-0.77	0.005	-0.74	0.010
Fx_ST	-0.70	0.032	-	-	0.63	0.110	-	-	-0.80	0.002

Table 1. Correlation of DTI and FBA metrics to clinical scores. Dashes (-) represent regions that were not selected since they showed no differences between patients and controls. CC: corpus callosum, CR: corona radiata, PTR: posterior thalamic radiation, SST: sagittal stratum, EC: external capsule, Cing: cingulum, Fx_ST: fornix/stria terminalis, SLF: superior longitudinal fasciculus, CP: cerebellar peduncle, PCT: pontine crossing tract, mLEM: medial lemniscus, IC: internal capsule. P values have been corrected for multiple comparisons using the holm-bonferroni step-down correction.

to the primary motor cortex. Since motor impairment is one of the characteristics of HD, it stands to reason that this pathway is greatly affected in patients with HD. Interestingly, our results suggest that our cohort may not be that different from controls in terms of fiber density (intra-axonal volume). This could be due to the fact that our cohort is at the early stage of the disease. Our results also show that the fiber bundle morphology is the main driving force of the pathology. However, in combining the fiber density and the fiber morphology information we observe the largest decrease in fibers in patients with HD. Thus, axonal loss as well as fiber bundle atrophy work hand in hand in the HD pathology. FDC is thus suggested as the most robust and useful metric to investigate neurodegeneration and the status of the remaining white matter tissue before irreversible loss, given the tight interplay between fiber density reduction and atrophic processes in neurodegenerative diseases¹⁶. Noticeably, we observed strong correlations between diffusion and clinical metrics.

While standard diffusion imaging investigates the diffusivity of water, DW-MRS allows the quantification of the diffusivity of intra-cellular metabolites, providing microstructural information on specific cellular compartments – mostly neurons and glia – without confounding effects from the extra-cellular milieu. DW-MRS has been applied to several pathologies to explore altered metabolite diffusivity in the brain of patients with mitochondrial disorders²⁷, multiple sclerosis^{21,28}, neuropsychiatric systemic lupus erythematosus²⁹, and aging healthy adults³⁰. DW-MRS of the neuronal metabolite tNAA allows probing the intra-axonal integrity before irreversible neuronal loss²¹ and may therefore be a useful marker of early axonal damage in HD. In the present study, we observed reduced average tNAA diffusivity in the corpus callosum of patients with HD, likely reflecting intra-axonal damage. This observation is in good agreement with findings from the diffusion analysis of the corpus callosum (i.e., reduced FDC in patients with HD), which also provided evidence of neuronal damage in this region. In contrast, we did not observe a significant change in the diffusivity of the glial marker tCho. However, due to low SNR, several subjects were excluded from the analysis of tCho data, which may have reduced the statistical power of this measure below the detectability threshold³¹. Therefore, from our data we could not rule out a contribution of inflammation-related glial cell alterations to the pathological changes occurring in the corpus callosum of HD patients. While DW-MRS remains a powerful tool to probe metabolite diffusivities, it is impacted by low metabolite SNR and thus requires acquisition of several spectra over a long acquisition time, which is challenging in patients with movement disorders like HD.

In conclusion, we corroborated the presence of WM abnormalities at early stages of HD. While DTI was confirmed as a useful and sensitive tool to detect microstructural alterations in brain tissue, FBA showed promise as a robust approach enabling specific biological interpretation of the diffusion metrics. Furthermore, DW-MRS provided complementary microstructural information by probing metabolite diffusion in specific intra-cellular compartments. Lower tNAA diffusion in HD was compatible with the presence of intra-axonal damage in the corpus callosum and consistent with FBA findings. As tNAA diffusion probes the intra-axonal damage that precedes neuronal loss, future studies shall aim at detecting tNAA diffusion alterations in premanifest HD subjects, prior to measurable atrophy.

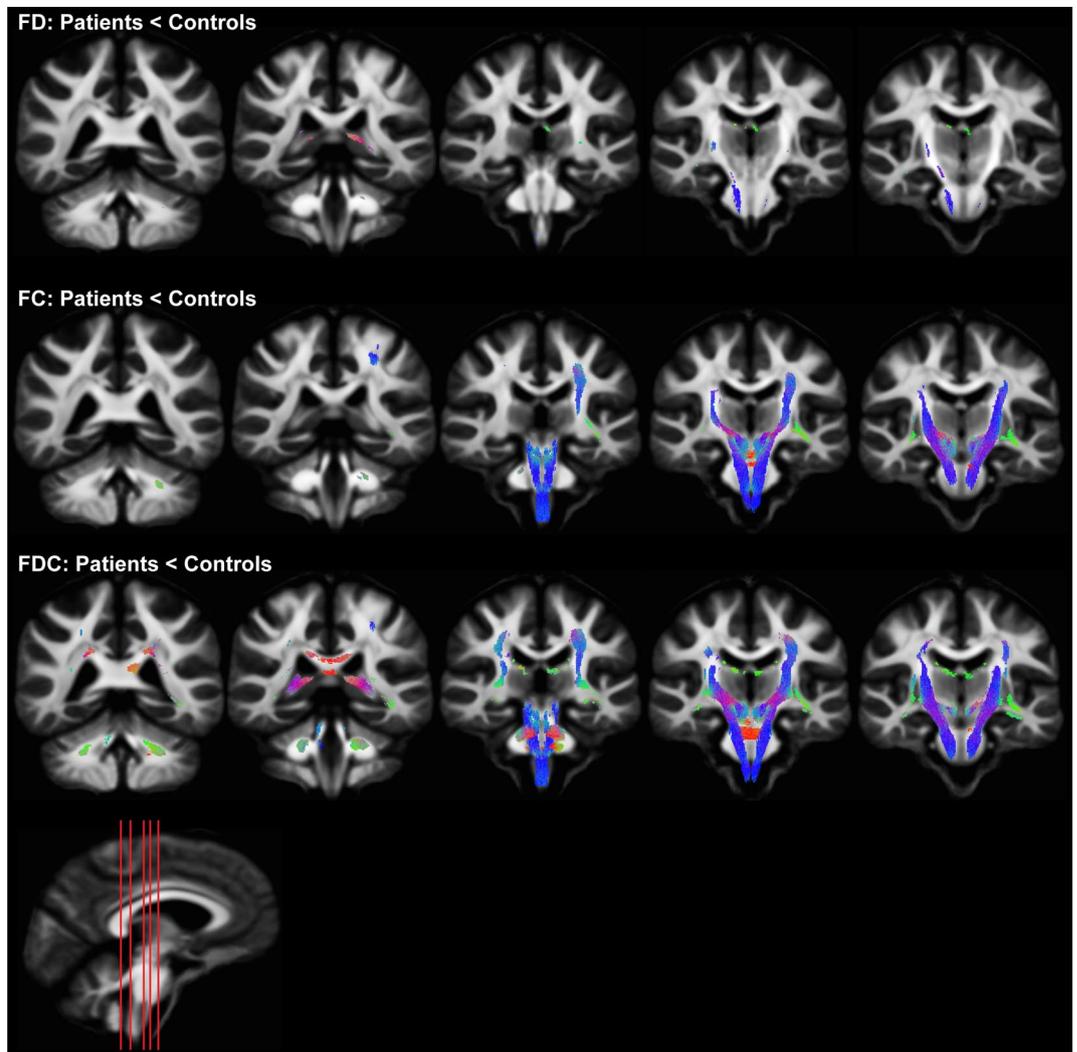

Figure 2. Fixel-based analysis showing significantly reduced fiber density (FD), fiber bundle cross-section (FC) and fiber density and cross-section (FDC) in patients with HD. Reduction in FD was limited to the corticospinal tract while FC and FDC were significantly reduced in the corticospinal tract, cerebellar peduncles, pontine crossing tracts, internal and external capsules, medial lemniscus, cerebral peduncles, sagittal stratum, and corona radiata. FDC was also reduced in the fornix/stria terminalis and the corpus callosum in patients with HD. Significantly reduced streamlines are directionally colored (red: left–right, green: anterior–posterior, blue: superior–inferior).

Materials and methods

Recruitment of participants and clinical evaluation. The local ethical committee (CPP Ile de France VI) approved this observational study (NCT02639871) promoted by the “Assistance Publique des Hôpitaux de Paris”. All methods were performed in accordance with the relevant guidelines and regulations. Participants over 18 years of age were enrolled after they signed a written informed consent and had no contraindications to magnetic resonance examinations, history of severe head injury, or participating in another trial. Furthermore, patients who were included had CAG repeat length equal to or greater than 39 repeats and had a motor score on the UHDRS (unified Huntington disease rating scale)³² less than 40. In addition, subjects who were being treated with tetrabenazine, pregnant, breastfeeding or unable to understand the information in the consent form were not included in the study. Twenty healthy individuals (9 men and 11 women; mean age 42.2 years \pm 12.6) and twenty patients with HD (9 men and 11 women; mean age 45.5 years \pm 6.8) were recruited for the study (Table 2). The UHDRS was used to clinically assess the motor capabilities of subjects. Furthermore, the CAG-age product (CAP) was used to assess disease burden, defining an age-normalized measure of HD severity³³.

Imaging and MRS protocols. All magnetic resonance acquisitions were carried out on a 3 T whole-body Siemens Magnetom Prisma scanner (Siemens Medical Solutions, Erlangen, Germany) with a standard Siemens transmit body coil and 64-channel receive head-neck coil array. A three-dimensional T_1 -weighted image (T_R : 2300 ms, T_E : 4.18 ms, T_I : 900 ms, field-of-view (FOV): 256 \times 240 mm², slice thickness: 1 mm) was acquired to

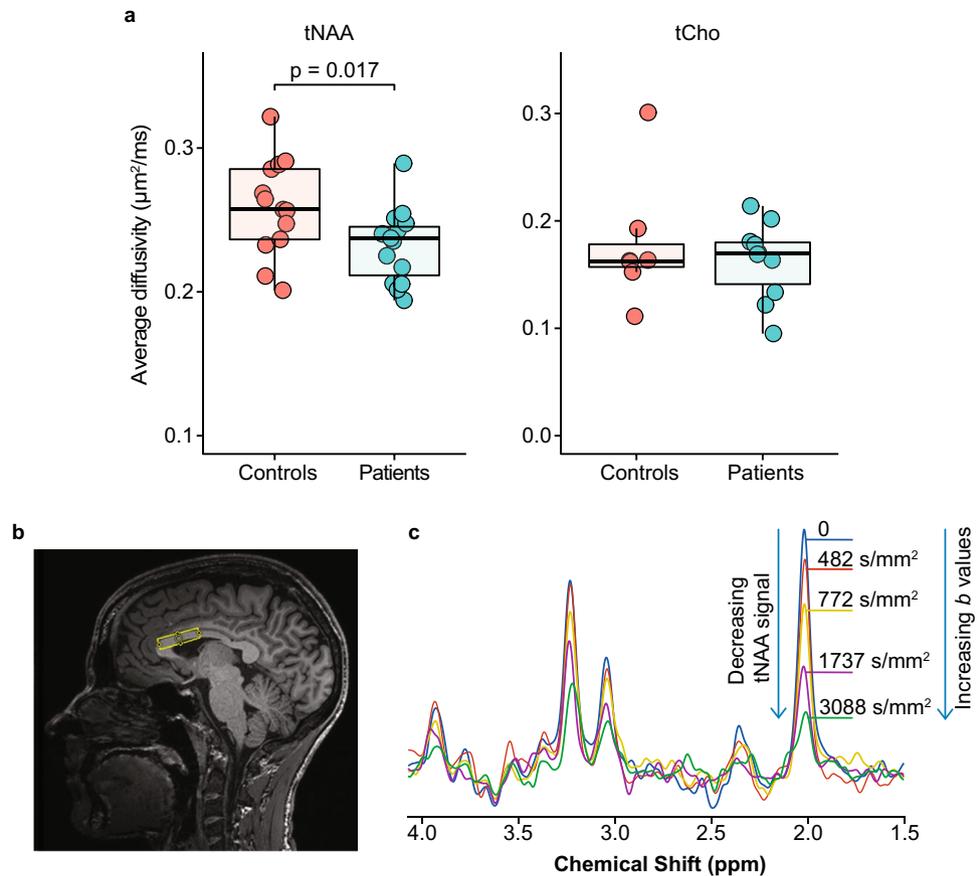

Figure 3. Diffusivity of metabolites and the representation of diffusion-weighted magnetic resonance spectroscopy (DW-MRS) acquisition. **(a)** Average diffusivity of total *N*-acetylaspartate (tNAA) and total choline (tCho) between patients and controls. Significantly lower average diffusivity of tNAA was observed in patients with HD while no difference in diffusivity was observed in tCho. **(b)** Position of the $15 \times 32 \times 8 \text{ mm}^3$ voxel for DW-MRS acquisitions in the corpus callosum. **(c)** Signal attenuation in relation to an increase in the *b* values used in DW-MRS acquisitions.

	Controls	HD patients	p value
Number	20	20	–
Men/women	9/11	9/11	1.000
Age (years)	42.15 ± 12.60 [36.25–48.05]	45.50 ± 6.83 [42.30–48.70]	0.305
Body Mass Index (kg/m ²)	23.97 ± 3.42 [22.37–25.57]	23.37 ± 3.14 [21.91–24.84]	0.569
UHDRS (max bad /124)	1.20 ± 1.06 [0.71–1.69]	12.50 ± 7.34 [9.07–15.93]	< 0.001
Pathological CAG repeat expansion in <i>HTT</i> gene	–	44.85 ± 4.09 [42.93–46.77]	–
CAP (CAG age product)	–	493.55 ± 120.11 [437.34–549.76]	–

Table 2. Demographic parameters of recruited participants. Data are presented as mean ± standard deviation [95% confidence interval]. P values were calculated using Welch ANOVA and significance was set at alpha < 0.05. Differences in gender were calculated using chi-square analysis.

allow for positioning of the volume of interest (VOI) and for volumetric analysis. Diffusion-weighted 2D spin-echo echo planar imaging (*b* values: 2500 s/mm² (60 directions), 900 s/mm² (32 directions) and 300 s/mm² (8 directions), FOV: 208 × 208 mm², *T_E*: 71 ms, *T_R*: 2910 ms, slice thickness: 2 mm, multiband acceleration factor: 3) was acquired to evaluate the brain microstructure in HD. Similar acquisitions were performed but with opposite phase-encode blip for distortion correction. The diffusion acquisitions were interleaved with several non-diffusion-weighted reference images for motion correction.

DW-MRS was performed in a $15 \times 32 \times 8 \text{ mm}^3$ VOI positioned on the anterior part of the corpus callosum (Fig. 3b) using a semi-localized by adiabatic selective refocusing (sLASER) sequence coupled with bipolar diffusion weighting gradients (*T_E*: 120 ms, *T_R*: 3000 ms, gradient duration: 18 ms)³⁴. Diffusion weighting was applied in two orthogonal directions that were parallel (*b* values: 0, 482, 772, 1737 and 3088 s/mm², 48 spectra per *b*

value) and perpendicular (b values: 0, 964, 1544, 3474, 6176 s/mm², 48 spectra per b value) to the callosal fibers. FAST(EST)MAP³⁵ was used to perform B_0 shimming in the VOI. The variable pulse power and optimized relaxation delays³⁶ were used for water suppression after determining the power needed for maximum water suppression. A reference scan, with no water suppression, was acquired for each b value and direction and used for eddy current correction. Cardiac gating was performed for all DW-MRS acquisitions using a peripheral pulse unit to reduce signal fluctuations induced by physiological motion.

Post-processing and analysis. *Diffusion image analysis.* Only the diffusion data acquired with b value of 2500 s/mm² was used to estimate microstructural alterations using DTI and FBA methods. This was done to improve the estimation of the fiber orientation distribution function (Supplementary Fig. 2) and limit the contribution of extra-axonal signal present at low b values during the estimation of FBA metrics. Diffusion-weighted MRI data were processed using MRtrix3Tissue version 5.2.9 (<https://3Tissue.github.io>), a fork of MRtrix3, and FSL version 6.01 tools. Though HD is a movement disorder, none of the data failed the initial visual inspection. Furthermore, we used the FSL quality assessment tool³⁷ to estimate the absolute motion within the patient and control groups in order to account for the bias due to excessive motion in either group. Noise in the data was first removed using a principal component analysis³⁸ and resized by a factor of 2 to improve the contrast-to-noise ratio. Susceptibility and eddy current distortions caused by the fast-changing gradients as well as motion artefacts from participants were corrected using FSL eddy and topup^{39,40}. Furthermore, the data were corrected for field inhomogeneity and the image intensity was normalized across all subjects to reduce bias.

Diffusion tensor imaging (DTI) analysis. The pre-processed data were fitted with the diffusion tensor model to extract DTI maps that included the fractional anisotropy (FA, a measure that reflects structural damage), radial diffusivity (RD, a measure of diffusion across axons that may signify damage to the myelin), mean diffusivity (MD, total amount of diffusion within a voxel), and axial diffusivity (AD, often considered the diffusion along the principal axis).

Fixel-based analysis (FBA). Estimation of multiple fibers within a voxel using FBA provides a way to extract complex white matter pathways, which are otherwise not properly estimated using the diffusion tensor model. An unsupervised estimation of the response function that did not require segmentation of the T_1 image was used to estimate the white matter, gray matter and cerebrospinal fluid response functions²⁵. The single-shell 3-tissue CSD method²⁶ was used to estimate the fiber orientation distribution (FOD) of white matter, gray matter and cerebrospinal fluid from the average of all response functions. This method allowed the minimization of partial volume effect from the non-white matter compartments – gray matter and cerebrospinal fluid. The FODs were then registered to a template that was created from the FOD of 10 controls and 10 patients and then processed to generate an estimation of the intra-axonal compartment volume that can be linked to FD, FC, or a combination of both processes (fiber density and cross-section, FDC)¹⁶. A whole brain fiber tract map of the template image was generated with 20 million tracts after which it was filtered⁴¹ to 2 million tracts to reduce biases and generate an anatomically meaningful whole brain tract map.

Metabolite apparent diffusion coefficient. DW-MRS data were pre-processed using in-house scripts written in MATLAB release R2016 (Mathworks, Natick, MA, USA). Shot-to-shot phase and frequency corrections were performed using the tNAA peak⁴². The non-water suppressed spectra were used for eddy current corrections. The spectra were then averaged for each b value and quantified with LCMoDel, using a simulated basis set. A Cramér–Rao lower bounds estimated errors of metabolite quantification of $\leq 20\%$ was used to select reliably quantified metabolites. The sequential increase in b values during acquisition lead to the attenuation of the metabolite signals (Fig. 3c) and hence a decrease in the signal-to-noise ratio (SNR). Therefore, only the most prominent metabolites – tNAA, total choline (tCho) and total creatine (tCr) – were analyzed. The parallel and perpendicular diffusivities were calculated by performing linear fits of the natural logarithm of metabolite signal decays at different b values, in the two directions. The average diffusivity of the metabolites of interest was calculated by averaging parallel and perpendicular diffusivities.

Statistical analyses. Two-tailed tests were performed for all statistical analyses. Demographic parameters were compared with Welch ANOVA (body mass index, age and UHDRS scores) and Chi-Square (gender) to identify differences between controls and patients with HD. The 95% confidence interval was also determined for all demographic parameters. Differences in average diffusivity of metabolites between patients and controls were evaluated using analysis of covariance while controlling for age, followed by a Bonferroni correction. Tract-based spatial statistics (TBSS)⁴³ and FSL randomize with 5000 permutations were used to make voxel-wise comparisons of the DTI maps between controls and patients with HD with family-wise error corrected significance at $\alpha = 0.05$. The mean of each region that showed significant differences was extracted using the John Hopkins University white matter atlas in order to perform correlation analysis with clinical parameters. Furthermore, the threshold-free cluster connectivity-based fixel enhancement⁴⁴ was used to test for significant differences of FD, FC and FDC between controls and patients with HD with family-wise error corrected significance at $\alpha = 0.05$. Mean fixel values from regions of significance were also extracted for correlation analyses. Pearson correlation was used to find the relation between imaging and spectroscopy parameters to clinical scores. When significant, Holm-Bonferroni⁴⁵ approach was used to correct for multiple testing.

Data availability

The datasets analyzed for this study are not publicly available because an extension of the study is still ongoing. Requests to access the datasets should be directed to [Fanny Mochel, fanny.mochel@upmc.fr].

Received: 11 November 2020; Accepted: 27 May 2021

Published online: 23 June 2021

References

- Kremer, B. *et al.* A worldwide study of the Huntington's disease mutation: the sensitivity and specificity of measuring CAG repeats. *N. Engl. J. Med.* **330**, 1401–1406 <https://doi.org/10.1056/nejm199405193302001> (1994).
- Douaud, G. *et al.* In vivo evidence for the selective subcortical degeneration in Huntington's disease. *Neuroimage* **46**, 958–966. <https://doi.org/10.1016/j.neuroimage.2009.03.044> (2009).
- Tabrizi, S. J. *et al.* Biological and clinical manifestations of Huntington's disease in the longitudinal TRACK-HD study: cross-sectional analysis of baseline data. *Lancet Neuro.* **8**, 791–801. [https://doi.org/10.1016/s1474-4422\(09\)70170-x](https://doi.org/10.1016/s1474-4422(09)70170-x) (2009).
- Tabrizi, S. J. *et al.* Potential endpoints for clinical trials in premanifest and early Huntington's disease in the TRACK-HD study: analysis of 24 month observational data. *Lancet Neurol.* **11**, 42–53. [https://doi.org/10.1016/s1474-4422\(11\)70263-0](https://doi.org/10.1016/s1474-4422(11)70263-0) (2012).
- Dumas, E. M. *et al.* Early changes in white matter pathways of the sensorimotor cortex in premanifest Huntington's disease. *Hum. Brain. Map.* **33**, 203–212. <https://doi.org/10.1002/hbm.21205> (2012).
- Klöppel, S. *et al.* White matter connections reflect changes in voluntary-guided saccades in pre-symptomatic Huntington's disease. *Brain* **131**, 196–204. <https://doi.org/10.1093/brain/awm275> (2008).
- Georgiou-Karistianis, N., Scahill, R., Tabrizi, S. J., Squitieri, F. & Aylward, E. Structural MRI in Huntington's disease and recommendations for its potential use in clinical trials. *Neurosci. Biobehav. Rev.* **37**, 480–490. <https://doi.org/10.1016/j.neubiorev.2013.01.022> (2013).
- Gregory, S. *et al.* Longitudinal Diffusion Tensor Imaging Shows Progressive Changes in White Matter in Huntington's Disease. *Journal of Huntington's disease* **4**, 333–346. <https://doi.org/10.3233/jhd-150173> (2015).
- Phillips, O. *et al.* The corticospinal tract in Huntington's disease. *Cerebral Cortex (New York, NY 1991)* **25**, 2670–2682. <https://doi.org/10.1093/cercor/bhu065> (2015).
- Rosas, H. D. *et al.* Complex spatial and temporally defined myelin and axonal degeneration in Huntington disease. *NeuroImage Clin.* **20**, 236–242. <https://doi.org/10.1016/j.nicl.2018.01.029> (2018).
- Saba, R. A. *et al.* Diffusion tensor imaging of brain white matter in Huntington gene mutation individuals. *Arq. Neuropsiquiatr.* **75**, 503–508. <https://doi.org/10.1590/0004-282x20170085> (2017).
- Poudel, G. R. *et al.* Longitudinal change in white matter microstructure in Huntington's disease: The IMAGE-HD study. *Neurobiol. Dis.* **74**, 406–412. <https://doi.org/10.1016/j.nbd.2014.12.009> (2015).
- Gregory, S. *et al.* Characterizing white matter in huntington's disease. *Move. Disord. Clin. Pract.* **7**, 52–60. <https://doi.org/10.1002/mdc3.12866> (2020).
- Wheeler-Kingshott, C. & Cercignani, M. About axial and radial diffusivities. *Magn. Reson. Med.* **61**, 1255–1260 (2009).
- Jeurissen, B., Leemans, A., Tournier, J. D., Jones, D. K. & Sijbers, J. Investigating the prevalence of complex fiber configurations in white matter tissue with diffusion magnetic resonance imaging. *Hum. Brain Map.* **34**, 2747–2766. <https://doi.org/10.1002/hbm.22099> (2013).
- Raffelt, D. A. *et al.* Investigating white matter fibre density and morphology using fixel-based analysis. *Neuroimage* **144**, 58–73. <https://doi.org/10.1016/j.neuroimage.2016.09.029> (2017).
- Jones, D. K., Knosche, T. R. & Turner, R. White matter integrity, fiber count, and other fallacies: the do's and don'ts of diffusion MRI. *Neuroimage* **73**, 239–254. <https://doi.org/10.1016/j.neuroimage.2012.06.081> (2013).
- Adanyeguh, I. M. *et al.* Autosomal dominant cerebellar ataxias: Imaging biomarkers with high effect sizes. *NeuroImage. Clin.* **19**, 858–867. <https://doi.org/10.1016/j.nicl.2018.06.011> (2018).
- Nicolay, K., Braun, K. P., Graaf, R. A., Dijkhuizen, R. M. & Kruijskamp, M. J. Diffusion NMR spectroscopy. *NMR Biomed.* **14**, 94–111 (2001).
- Palombo, M., Shemesh, N., Ronen, I. & Valette, J. Insights into brain microstructure from in vivo DW-MRS. *Neuroimage* **182**, 97–116. <https://doi.org/10.1016/j.neuroimage.2017.11.028> (2018).
- Wood, E. T. *et al.* Investigating axonal damage in multiple sclerosis by diffusion tensor spectroscopy. *J. Neurosci. Off. J. Soc. Neurosci.* **32**, 6665–6669. <https://doi.org/10.1523/jneurosci.0044-12.2012> (2012).
- Zhang, J. *et al.* In vivo characterization of white matter pathology in premanifest huntington's disease. *Ann Neurol* **84**, 497–504. <https://doi.org/10.1002/ana.25309> (2018).
- Rosas, H. D. *et al.* Altered white matter microstructure in the corpus callosum in Huntington's disease: implications for cortical “disconnection”. *Neuroimage* **49**, 2995–3004. <https://doi.org/10.1016/j.neuroimage.2009.10.015> (2010).
- Zhang, H., Schneider, T., Wheeler-Kingshott, C. A. & Alexander, D. C. NODDI: practical in vivo neurite orientation dispersion and density imaging of the human brain. *Neuroimage* **61**, 1000–1016. <https://doi.org/10.1016/j.neuroimage.2012.03.072> (2012).
- Dhollander, T., Raffelt, D. & Connelly, A. Unsupervised 3-tissue response function estimation from single-shell or multi-shell diffusion MR data without a co-registered T1 image. *ISMRM Workshop on Breaking the Barriers of Diffusion MRI*, 5 (2016).
- Dhollander, T. & Connelly, A. A novel iterative approach to reap the benefits of multi-tissue CSD from just single-shell (+b = 0) diffusion MRI data. *Proc. Int. Soc. Mag. Reson. Med.* (2016).
- Liu, Z. *et al.* Apparent diffusion coefficients of metabolites in patients with MELAS using diffusion-weighted MR spectroscopy. *AJNR Am. J. Neuroradiol.* **32**, 898–902. <https://doi.org/10.3174/ajnr.A2395> (2011).
- Bodini, B. *et al.* Dysregulation of energy metabolism in multiple sclerosis measured in vivo with diffusion-weighted spectroscopy. *Multiple Sclerosis (Houndmills, Basingstoke, England)* **24**, 313–321. <https://doi.org/10.1177/1352458517698249> (2018).
- Ercan, E. *et al.* Glial and axonal changes in systemic lupus erythematosus measured with diffusion of intracellular metabolites. *Brain* **139**, 1447–1457. <https://doi.org/10.1093/brain/aww031> (2016).
- Branzoli, F. *et al.* Differentiating between axonal damage and demyelination in healthy aging by combining diffusion-tensor imaging and diffusion-weighted spectroscopy in the human corpus callosum at 7 T. *Neurobiol. Aging* **47**, 210–217. <https://doi.org/10.1016/j.neurobiolaging.2016.07.022> (2016).
- Wood, E. T. *et al.* Reproducibility and optimization of in vivo human diffusion-weighted MRS of the corpus callosum at 3 T and 7 T. *NMR Biomed.* **28**, 976–987. <https://doi.org/10.1002/nbm.3340> (2015).
- Huntington Study Group. Unified Huntington's disease rating scale: reliability and consistency. *Mov. Disord.* **11**, 136–142 (1996).
- Zhang, Y. *et al.* Indexing disease progression at study entry with individuals at-risk for Huntington disease. *Am. J. Med. Genet. Part B Neuropsychiatric Genetics Off. Publ. Int. Soc. Psychiatric Genetics* **156B**, 751–763 <https://doi.org/10.1002/ajmg.b.31232> (2011).
- Genovese, G. *et al.* In vivo diffusion-weighted MRS using semi-LASER in the human brain at 3T: Methodological aspects and clinical feasibility. *NMR Biomed.* <https://doi.org/10.1002/nbm.4206> (2020).

35. Gruetter, R. & Tkac, I. Field mapping without reference scan using asymmetric echo-planar techniques. *Magn. Reson. Med.* **43**, 319–323 (2000).
36. Tkac, I., Starcuk, Z., Choi, I. Y. & Gruetter, R. In vivo 1H NMR spectroscopy of rat brain at 1 ms echo time. *Magn. Reson. Med.* **41**, 649–656 (1999).
37. Bastiani, M. *et al.* Automated quality control for within and between studies diffusion MRI data using a non-parametric framework for movement and distortion correction. *Neuroimage* **184**, 801–812. <https://doi.org/10.1016/j.neuroimage.2018.09.073> (2019).
38. Veraart, J. *et al.* Denoising of diffusion MRI using random matrix theory. *Neuroimage* **142**, 394–406 (2016).
39. Andersson, J. L. R. & Sotiropoulos, S. N. An integrated approach to correction for off-resonance effects and subject movement in diffusion MR imaging. *Neuroimage* **125**, 1063–1078 (2016).
40. Andersson, J. L. R., Skare, S. & Ashburner, J. How to correct susceptibility distortions in spin-echo echo-planar images: application to diffusion tensor imaging. *Neuroimage* **20**, 870–888 (2003).
41. Smith, R. E., Tournier, J. D., Calamante, F. & Connelly, A. S. I. F. T. Spherical-deconvolution informed filtering of tractograms. *Neuroimage* **67**, 298–312 (2013).
42. Ronen, I. & Valette, J. Diffusion-weighted magnetic resonance spectroscopy. *eMagRes* **4**, 733–750 (2015).
43. Smith, S. M. *et al.* Tract-based spatial statistics: voxelwise analysis of multi-subject diffusion data. *Neuroimage* **31**, 1487–1505 (2006).
44. Raffelt, D. A. *et al.* Connectivity-based fixel enhancement: Whole-brain statistical analysis of diffusion MRI measures in the presence of crossing fibres. *Neuroimage* **117**, 40–55. <https://doi.org/10.1016/j.neuroimage.2015.05.039> (2015).
45. Holm, S. A simple sequentially rejective multiple test procedure. *Scand. J. Stat.* **6**, 65–70 (1979).

Acknowledgements

We are very grateful to the patients and volunteers who participated in this study. We would also like to thank Edward J. Auerbach and Małgorzata Marjańska for implementing the DW-MRS sequence on the Siemens platform.

Author contributions

Dr I.M.A. was involved in acquisition of data, analysis and interpretation of data, statistical analysis of data and drafting/revising the manuscript. Dr F.B. was involved in analysis and interpretation of data, drafting/revising the manuscript. Dr M.P.L. was involved in study supervision and coordination and drafting/revising the manuscript. Dr A.M. was involved in evaluation of patients and drafting/revising the manuscript. Dr M.L.M. was involved in evaluation of patients and drafting/revising the manuscript. Dr C.D. was involved in evaluation of patients and drafting/revising the manuscript. Prof A.D. was involved in the study concept and design, patient recruitment, analysis and interpretation of data and drafting/revising the manuscript. Mr E.S. was involved in acquisition of data, analysis and interpretation of data, statistical analysis of data and drafting/revising the manuscript. Dr F.M. was involved in the study concept and design, study supervision and coordination, analysis and interpretation of data, statistical analysis and drafting/revising the manuscript.

Competing interests

The following authors declare no competing interests: Adanyeguh, Luton, Monin, Delorme, Sabidussi. Dr Branzoli acknowledges support from the programs 'Institut des neurosciences translationnelle' ANR-10-IAIHU-06 and 'Infrastructure d'avenir en Biologie Santé' ANR-11-INBS-0006. Dr Méneret received travel grant from Abbvie. Prof Durr received research support from the French Agency for Research, Adverum, Pfizer Inc and Minoryx therapeutics. Dr Mochel received research support by grants from INSERM, the French Agency for Research, Carnot Institutes, ASL Foundation, Ultragenyx Pharmaceutical and Minoryx therapeutics.

Additional information

Supplementary Information The online version contains supplementary material available at <https://doi.org/10.1038/s41598-021-92532-1>.

Correspondence and requests for materials should be addressed to F.M.

Reprints and permissions information is available at www.nature.com/reprints.

Publisher's note Springer Nature remains neutral with regard to jurisdictional claims in published maps and institutional affiliations.



Open Access This article is licensed under a Creative Commons Attribution 4.0 International License, which permits use, sharing, adaptation, distribution and reproduction in any medium or format, as long as you give appropriate credit to the original author(s) and the source, provide a link to the Creative Commons licence, and indicate if changes were made. The images or other third party material in this article are included in the article's Creative Commons licence, unless indicated otherwise in a credit line to the material. If material is not included in the article's Creative Commons licence and your intended use is not permitted by statutory regulation or exceeds the permitted use, you will need to obtain permission directly from the copyright holder. To view a copy of this licence, visit <http://creativecommons.org/licenses/by/4.0/>.

© The Author(s) 2021