



HAL
open science

An Appraisal of the Role of the Neocerebellum for Spatial Navigation in Healthy Aging

Stephen Ramanoël, Marion Durteste, Victor Perot, Christophe Habas, Angelo
Arleo

► **To cite this version:**

Stephen Ramanoël, Marion Durteste, Victor Perot, Christophe Habas, Angelo Arleo. An Appraisal of the Role of the Neocerebellum for Spatial Navigation in Healthy Aging. *The Cerebellum*, 2022, 10.1007/s12311-022-01389-1 . hal-03793982

HAL Id: hal-03793982

<https://hal.sorbonne-universite.fr/hal-03793982>

Submitted on 2 Oct 2022

HAL is a multi-disciplinary open access archive for the deposit and dissemination of scientific research documents, whether they are published or not. The documents may come from teaching and research institutions in France or abroad, or from public or private research centers.

L'archive ouverte pluridisciplinaire **HAL**, est destinée au dépôt et à la diffusion de documents scientifiques de niveau recherche, publiés ou non, émanant des établissements d'enseignement et de recherche français ou étrangers, des laboratoires publics ou privés.



An Appraisal of the Role of the Neocerebellum for Spatial Navigation in Healthy Aging

Stephen Ramanoël^{1,2} · Marion Durteste¹ · Victor Perot² · Christophe Habas^{3,4} · Angelo Arleo¹

Accepted: 28 February 2022
© The Author(s) 2022

Abstract

Spatial navigation is an intricate ability, requiring multisensory and motor integration, that is particularly impacted in aging. The age-related decline in navigational capabilities is known to be associated with changes in brain regions such as the frontal, temporal, and cerebellar cortices. Age-related cerebellar differences in spatial navigation have generally been ascribed to motor impairments, omitting the central role of this structure in several cognitive processes. In the present voxel-based morphometric study, we investigated gray matter volume loss in older adults across cognitive and motor subregions of the cerebellum. Specifically, we hypothesized that age-related gray matter differences would occur mainly in cerebellar regions involved in cognitive processing. Our results showed a significant age-related atrophy in the left neocerebellum of healthy older adults that includes Crus I and lobule VI. The latter are important nodes in the network that subtends cognitive abilities such as object recognition and spatial cognition. This exploratory work sets the ground for future research to investigate the extent of the neocerebellum's contribution to spatial navigation deficits in aging.

Keywords Navigation · Cerebellum · Healthy aging · MRI · VBM

Introduction

Navigating in space constitutes a key factor to maintain older adults' autonomy and mobility and to prevent the occurrence of age-related disorders. Healthy older adults show impairments in spatial navigation ability that include disorientation in unfamiliar environments and difficulties in taking detours to avoid obstacles [1]. This decline in navigational capabilities is associated with anatomical and functional changes across numerous interconnected structures of the brain including the cerebellum [1, 2]. Accumulating evidence indicates that cerebellar functioning extends beyond the

scope of motor control and that multiple cerebellar subregions play a central role in various aspects of cognition such as attentional, executive, social and emotional processing [3–8]. Indeed, the neocerebellum takes part in various interconnected circuits including the central executive, default mode, and dorsal attentional networks that subservise general cognitive and affective functions [6]. The cerebellar cortex appears to be organized into three functional gradients that code for increasingly abstract processes [7]. In addition, motor and cognitive cerebellar territories are thought to compute contextual forward models that enable precise timing, sequencing, optimization, and automation of mental processes [8]. Recently, King and colleagues developed a task-related functional atlas of the cerebellum evidencing distinctions between regions involved in motor or cognitive processing [4]. Strengthening the role of the cerebellum in spatial cognition, two recent meta-analyses of neuroimaging studies on spatial cognition [9, 10] showed that cerebellar regions in interaction with frontal, parietal, and temporal cortical regions were related to the non-motor aspects of spatial navigation tasks. In the same vein, a functional magnetic resonance imaging (fMRI) study found that a hippocampocerebellar network mediates the use of spatial strategies during navigation [11]. Notably, Igloi and colleagues reported

Christophe Habas and Angelo Arleo are co-last authors

✉ Stephen Ramanoël
stephen.ramanoel@univ-cotedazur.fr

¹ Sorbonne Université, INSERM, CNRS, Institut de la Vision, 17 rue Moreau, F-75012 Paris, France

² Université Côte d'Azur, LAMHESS, Nice, France

³ CHNO Des Quinze-Vingts, INSERM-DGOS CIC 1423, 28 rue de Charenton, 75012 Paris, France

⁴ Université Versailles St Quentin en Yvelines, Paris Saclay, 78180 Montigny-Le-Bretonneux, France

that right Crus I in relation with medial prefrontal cortex and left hippocampus contributes to sequence-based navigation, whereas left Crus I in conjunction with right hippocampus and medial parietal cortex underlies place-based navigation.

In the healthy aging literature, a handful of studies have reported age-related changes in cerebellar volume or activity associated with worse navigational performance [2]. However, these studies often failed to provide any interpretation of results pertaining to the cerebellum and, if they did, explained such age-related differences in terms of declining voluntary motor control. Hence, the contribution of cognitive subregions of the cerebellum to the decline of navigational abilities in healthy aging deserves greater attention. We analyzed morphological data from a previous fMRI study in which young and older participants performed a virtual spatial navigation task [12]. This study revealed a decrease in navigational performance in older adults, associated with vast changes in neural activity in the cortical network subtending spatial cognition. In the present exploratory study, we looked at gray matter (GM) volume differences between young and healthy older adults in the cerebellum. First, we examined whether age-related differences in GM volume would be localized in cerebellar regions underlying either motor or cognitive functions. Second, we studied the associations between behavioral performance and cerebellar GM volume.

Materials and Methods

Participants and Task

The present study is a re-analysis of anatomical data from 25 younger (age 22–32 years old; mean 25.4 years; 7 females and 15 males) and 17 older participants (age 67–81 years old; mean 73.0 years; 10 females and 7 males). All participants completed a battery of neuropsychological tests including the Mini-Mental State Examination (MMSE; [13]), the 3D mental rotation test (3D; [14]), the perspective taking test (PPT; [15]), and the Corsi block-tapping task [16]. Inside the MRI scanner, subjects were asked to remember the position of a hidden goal in a three-armed maze and navigate back to it from different starting positions. To this end, they had to make use of three distinct 3D objects (a square, a triangle, and a sphere) placed in the center of the maze. The navigation time (time to reach the goal) and the error rate (proportion of wrong turns across trials) were recorded. Following the MRI experiment, participants completed an informal questionnaire to assess their preference for response-based or place-based navigation strategies. Additional participant and task information can be found in [12]. All subjects provided written informed consent, and

the study was approved by the Ethical Committee “CPP Ile de France V” (ID_RCB 2015-A01094-45, CPP N°: 16,122).

MRI Acquisition

Data were acquired using a 3-Tesla Siemens MAGNETOM Skyra whole-body MRI scanner (Siemens Medical Solutions, Erlangen, Germany) equipped with a 64-channel head coil. T1-weighted high-resolution three-dimensional images were obtained using an MPRAGE sequence (voxel size = $1 \times 1 \times 1.2$ mm, TR/TE/IT/flip angle = 2300 ms/2.9 ms/900 ms/9°, matrix size = $256 \times 240 \times 176$).

MRI Analyses

Data processing was performed using the cerebellar-specific toolbox SUI [17–19] and the general linear model [20] with SPM12 (Wellcome Department of Imaging Neuroscience, London, UK, <http://www.fil.ion.ucl.ac.uk/spm/>) implemented in MATLAB 9.4. Each individual scan was manually reoriented to set the origin (0, 0, 0) on the anterior commissure and thus isolate segmented maps of the cerebellum. Manual quality control was performed to correct potential segmentation errors such as GM located outside of the cerebellum. Images were then normalized using the diffeomorphic anatomical registration through exponentiated lie algebra algorithm (DARTEL) [21, 22], modulated and smoothed using a 6-mm FWHM Gaussian Kernel. We first performed a two-samples *t*-test to compare GM volume between young and older adults. Second, we performed a multiple regression analysis to investigate the associations between navigation time and error rate and GM volume of cerebellar subregions. For all analyses, brain size and gender were included as covariates of no interest. The statistical threshold was set at $p < 0.05$ family-wise-error (FWE) corrected at cluster-level with a minimum cluster extent of 20 voxels.

Results

Of note, the previous fMRI study [12] revealed that older adults were slower to reach the goal, that they made more errors, and that they relied more on response strategies than young adults during navigation. Moreover, older participants had significantly lower scores than young participants across all neuropsychological measures (MMSE, 3D, Corsi, and PPT). Comparison between age groups revealed a single cluster with significantly smaller GM volume ($k = 2009$ voxels; $p < 0.001$ FWE cluster-level) in the left neocerebellum of healthy older participants (Fig. 1). This cluster contained one peak in Crus I ($t = 5.19$; peak coordinate xyz: -35 -64 -36) and one peak in the caudal part of lobule VI ($t = 4.79$;

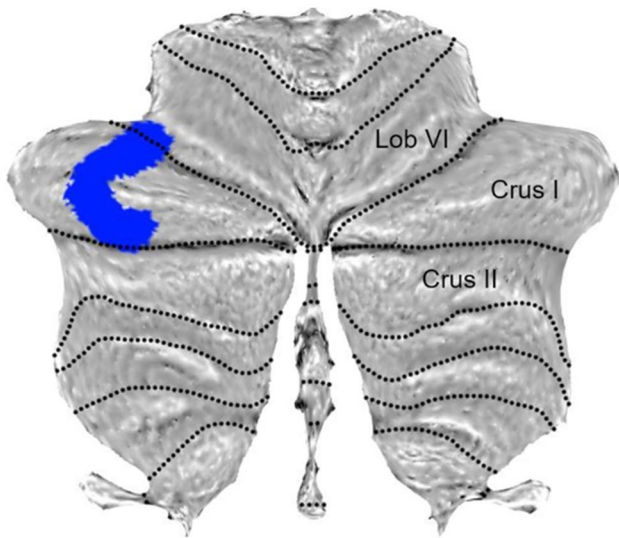

Fig. 1 Cerebellar regions showing significant differences in GM volume between groups ([older>young] ($p < 0.05$ FWE corrected for multiple comparisons at cluster level, extended threshold fixed at $k = 20$ voxels)

$xyz: -38 -58 -27$). We then performed correlational analyses between navigation performance and GM volume as well as between neuropsychological scores and GM volume. Results showed no significant association with navigational performance but a negative association between PPT scores and GM volume in lobule VI of the right neocerebellum ($t = 4.55$; $k = 1557$; $p = 0.015$ FWE cluster-level; $xyz: 11 -63 -19$). No other significant association between neuropsychological scores and GM volume was found. A supplementary

whole-brain analysis showed that reduced GM volume in the right entorhinal cortex only was related to an increase in navigation time (Fig. 2; $t = 4.37$; $k = 2131$; $p = 0.002$ FWE cluster-level; $xyz: 22 2 -36$).

Discussion

Despite growing evidence underlining the importance of the neocerebellum for complex cognitive behavior such as spatial navigation, few studies have sought to investigate how healthy aging could modulate cerebellar GM integrity. Our results showed age-related decrease of GM volume in the Crus I and in the caudal part of lobule VI of the left cerebellum. These regions have been reported to be mainly involved in cognitive processes such as visual object recognition, divided attention, and response selection [4]. The lateral part of Crus I is implicated in three intrinsically connected circuits: the central executive (fronto-parietal), the default mode, and the ventral attentional networks [6]. More specifically, left Crus I plays a part in a subnetwork dedicated to spatial navigation that encompasses the posterior parietal cortex along with the retrosplenial, hippocampal, and entorhinal cortices. It could be involved in place-based navigational strategy, allocentric-to-egocentric translation, and mental navigation, cognitive skills that are essential for adequate spatial navigation (reviewed by [23]). Rodent studies have also highlighted the involvement of Crus I in learning and goal-directed behavior [24]. Left lobule VI overlaps with the attentional cerebellar subnetwork that supports stimulus-driven and goal-directed behavior as well as executive processing in human [7, 25]. In addition, animal

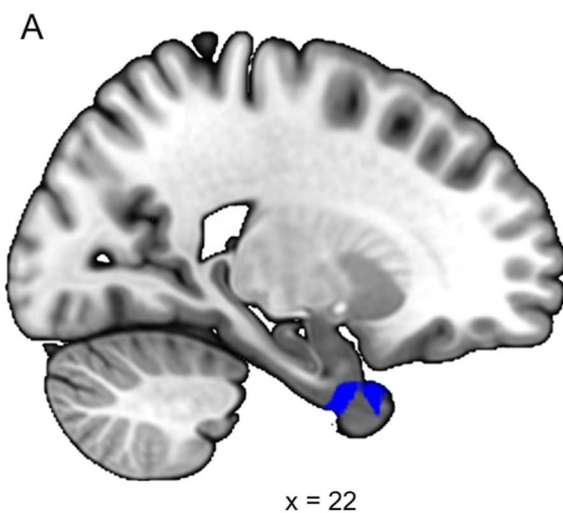

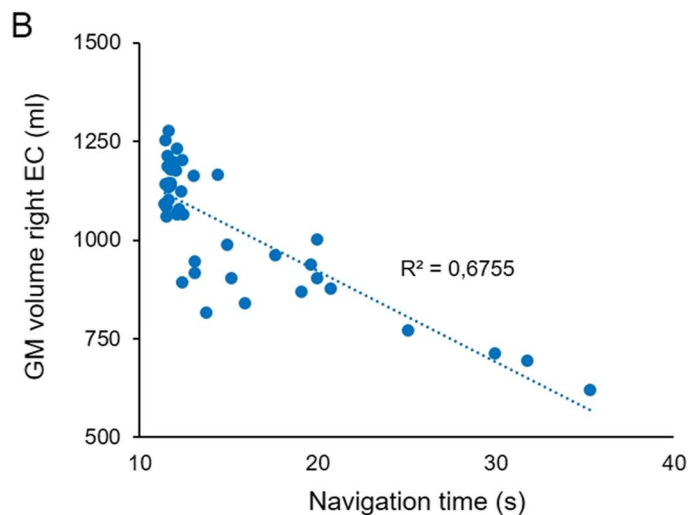

Fig. 2 Regression analysis between GM volume and change in navigation time at the whole brain level. **A** Only the anterior part of the right temporal lobe including the entorhinal cortex showed a significant negative association with navigation time. Statistical threshold

$p < 0.05$ FWE corrected for multiple comparisons at cluster level, extended threshold fixed at $k = 20$ voxels. **B** Graphical representation of the association

studies have found that the stimulation of lobule VI in mice altered spatial memory performance and object-location processing in CA1 [26].

The left Crus I atrophy (xyz: -35 -64 -36) found in older adults could be interpreted in light of previous fMRI results from [12]. Ramanoël and colleagues revealed, with the same participants, that the right Crus I (xyz: 36 -73 -22) was more activated in older adults than young adults during spatial navigation for the fMRI contrast [navigation > fixation]. The within group analysis of the fMRI contrast [navigation > fixation] showed significant cerebellar clusters in the right Crus I overlapping lobule VI (xyz: 33 -43 -28) and in the left lobule IX (xyz: -15 -52 -46) of older adults. The right lateralized activation of Crus I could constitute a functional adaptation to the smaller GM volume in the left Crus I in healthy aging. Igloi and colleagues [11] highlighted that the left cerebellum, including Crus I, and the right hippocampus subtended the use of a place-based strategy, whereas the right Crus I and the left hippocampus were involved in the use of a sequence-based strategy (i.e., a response-based strategy). Smaller GM volume in the left Crus I of older adults may thus provide an explanation for the age-related shift in navigational strategy preference from place to response strategies [12, 27] and more generally to older adults' reduced spatial navigation ability. It must be noted that we did not assess specific executive functions such as attention or mental flexibility and therefore cannot rule out the possibility that age-related differences in executive abilities contributed to this strategy shift. Future neuroimaging studies should investigate this relationship precisely by considering the activity as well as the morphometry of the neocerebellum.

Giving support to this hypothesis, our results appear to overlap with the functional task-related cerebellar atlas for the use of a basic spatial map by King and colleagues ("Spatial_Map_Easy_MDTB34"). We need to highlight that the present study failed to identify a significant association between navigational performance and GM volume in the cerebellum. These results could be partially explained by the limited sample size but also by the relative simplicity of the navigation paradigm involving a two-choice task based on a small number of simple objects. However, we did show significant association between GM volume and scores on the PPT in lobule VI. This result and the absence of other significant correlations, notably with tests assessing specific memory processes, could be also explained by the capacity of the PPT to reflect multiple facets of cognition [28, 29]. Previous studies have shown that the performance of older adults in navigational tasks could be predicted by PPT scores but not by executive or memory scores [30]. This in line with the supplementary whole-brain analysis showing a negative association between navigation time and GM volume of the right entorhinal cortex, a key region for general navigation

abilities. Interestingly, this structure is particularly vulnerable to normal and pathological aging, and it is associated with impaired navigational performance in healthy older adults [31].

These preliminary findings warrant further research with a larger sample size and ecological navigation paradigms that could disentangle the cognitive and motor aspects of spatial cognition. Despite several limitations, our results reveal age-related atrophy in Crus I and Lobule VI, regions which are specifically implicated in the cognitive aspects of spatial navigation [23]. We emphasize the importance of considering cerebellar regions to better comprehend changes in spatial navigation ability in normal and pathological aging [32].

Acknowledgements We are thankful to the participants for their time and commitment to research. We also express our gratitude to the Quinze-Vingts Hospital in Paris for giving us access to their MRI platform.

Author Contribution Study design: SR, CH, AA. Data acquisition: SR, MD. Data processing: SR, MD, VP. Manuscript writing: SR, MD, CH, AA.

Funding This research was supported by the Chair SILVERSIGHT Agence Nationale de la Recherche (ANR-18-CHIN-0002), the LabEx LIFESENSES (ANR-10-LABX-65), the IHU FOReSIGHT (ANR-18-IAHU-01), and the Fondation pour la Recherche sur Alzheimer (FRA).

Declarations

Conflict of Interest The authors declare no competing interests.

Open Access This article is licensed under a Creative Commons Attribution 4.0 International License, which permits use, sharing, adaptation, distribution and reproduction in any medium or format, as long as you give appropriate credit to the original author(s) and the source, provide a link to the Creative Commons licence, and indicate if changes were made. The images or other third party material in this article are included in the article's Creative Commons licence, unless indicated otherwise in a credit line to the material. If material is not included in the article's Creative Commons licence and your intended use is not permitted by statutory regulation or exceeds the permitted use, you will need to obtain permission directly from the copyright holder. To view a copy of this licence, visit <http://creativecommons.org/licenses/by/4.0/>.

References

1. Lester AW, Moffat SD, Wiener JM, Barnes CA, Wolbers T. The aging navigational system. *Neuron USA*. 2017;95:1019–35.
2. Li AWY, King J. Spatial memory and navigation in ageing: a systematic review of MRI and fMRI studies in healthy participants. *Neurosci Biobehav Rev USA*. 2019;103:33–49.
3. Buckner RL. The cerebellum and cognitive function: 25 years of insight from anatomy and neuroimaging. *Neuron USA*. 2013;80:807–15.

4. King M, Hernandez-Castillo CR, Poldrack RA, Ivry RB, Diedrichsen J. Functional boundaries in the human cerebellum revealed by a multi-domain task battery. *Nat Neurosci USA*. 2019;22:1371–8.
5. Habas C, Kamdar N, Nguyen D, Prater K, Beckmann CF, Menon V, et al. Distinct cerebellar contributions to intrinsic connectivity networks. *J Neurosci USA*. 2009;29:8586–94.
6. Habas C. Functional Connectivity of the Cognitive Cerebellum. *Front Syst Neurosci*. 2021;15. <https://doi.org/10.3389/fnsys.2021.642225>.
7. Guell X, Schmahmann J. Cerebellar functional anatomy: A didactic summary based on human fmri evidence. *Cerebellum*. 2020;19(1):1–5. <https://doi.org/10.1007/s12311-019-01083-9>.
8. D’Mello AM, Gabrieli JDE, Nee DE. Evidence for hierarchical cognitive control in the human cerebellum. *Curr Biol*. 2020;30(10):1881–1892.e3. <https://doi.org/10.1016/j.cub.2020.03.028>.
9. Li J, Zhang R, Liu S, Liang Q, Zheng S, He X, Huang R. Human spatial navigation: Neural representations of spatial scales and reference frames obtained from an ALE metaanalysis. *Neuroimage*. 2021;238:118264. <https://doi.org/10.1016/j.neuroimage.2021.118264>.
10. Cona G, Scarpazza C. Where is the “where” in the brain? A meta-analysis of neuroimaging studies on spatial cognition. *Hum Brain Mapp USA*. 2019;40:1867–86.
11. Igloi K, Doeller CF, Paradis A-L, Benchenane K, Berthoz A, Burgess N, et al. Interaction between hippocampus and cerebellum Crus I in sequence-based but not place-based navigation. *Cereb Cortex USA*. 2015;25:4146–54.
12. Ramanoël S, Durtteste M, Bécu M, Habas C, Arleo A. Differential brain activity in regions linked to visuospatial processing during landmark-based navigation in young and healthy older adults. *Front Hum Neurosci*. 2020;14:552111.
13. Folstein MF, Folstein SE, McHugh PR. “Mini-mental state”. A practical method for grading the cognitive state of patients for the clinician. *J Psychiatr Res England*. 1975;12:189–98.
14. Vandenberg SG, Kuse AR. Mental rotations, a group test of three-dimensional spatial visualization. *Percept Mot Skills USA*. 1978;47:599–604.
15. Kozhevnikov M, Hegarty MA. Dissociation between object manipulation spatial ability and spatial orientation ability. *Mem Cognit USA*. 2001;29:745–56.
16. Corsi PM. Human memory and the medial temporal region of the brain. *Dissert Abstrac Int*. 1973;34:891.
17. Diedrichsen J. A spatially unbiased atlas template of the human cerebellum. *Neuroimage*. 2006;33(1):127–38. <https://doi.org/10.1016/j.neuroimage.2006.05.056>.
18. Diedrichsen J, Zotow E. Surface-based display of volume-averaged cerebellar imaging data. *PLoS One USA*. 2015;10:e0133402.
19. Diedrichsen J, Balsters JH, Flavell J, Cussans E, Ramnani NA. Probabilistic MR atlas of the human cerebellum. *Neuroimage USA*. 2009;46:39–46.
20. Friston KJ, Holmes AP, Worsley KJ, Poline JP, Frith CD, Frackowiak RSJ. Statistical parametric maps in functional imaging: a general linear approach. *Hum Brain Mapp*. 1995;2:189–210.
21. Ashburner J. A fast diffeomorphic image registration algorithm. *Neuroimage USA*. 2007;38:95–113.
22. Ashburner J, Friston KJ. Unified segmentation *Neuroimage USA*. 2005;26:839–51.
23. Rochefort C, Lefort JM, Rondi-Reig L. The cerebellum: a new key structure in the navigation system. *Front Neural Circuits Switzerland*. 2013;7:35.
24. Watson TC, Obiang P, Torres-Herraez A, Watilliaux A, Coulon P, Rochefort C, Rondi-Reig L. Anatomical and physiological foundations of cerebello-hippocampal interaction. *Elife*. 2019; 8:e41896. <https://doi.org/10.7554/eLife.41896>.
25. Guell X, Schmahmann JD, Gabrieli J, Ghosh SS. Functional gradients of the cerebellum. *Elife* 7:e36652. <https://doi.org/10.7554/eLife.36652>.
26. Zeidler Z, Hoffmann K, Krook-Magnuson E. HippoBellum: Acute cerebellar modulation alters hippocampal dynamics and function. *J Neurosci*. 2020;40(36):6910–26. <https://doi.org/10.1523/JNEUROSCI.0763-20.2020>.
27. Rodgers MK, Sindone JA 3rd, Moffat SD. Effects of age on navigation strategy. *Neurobiol Aging*. 2012;33(1):202.e15–22. <https://doi.org/10.1016/j.neurobiolaging.2010.07.021>.
28. Brucato M, Frick A, Pichelmann S, Nazareth A, Newcombe NS. Measuring spatial perspective taking: analysis of four measures using item response theory. *Top Cogn Sci*. 2022. <https://doi.org/10.1111/tops.12597>.
29. Laczó M, Wiener JM, Kalinova J, Matuskova V, Vyhnalek M, Hort J, Laczó J. Spatial navigation and visuospatial strategies in typical and atypical aging. *Brain Sci*. 2021;11(11):1421. <https://doi.org/10.3390/brainsci11111421>.
30. Bécu M, Sheynikhovich D, Tatur G, Agathos CP, Bologna LL, Sahel JA, Arleo A. Age-related preference for geometric spatial cues during real-world navigation. *Nat Hum Behav*. 2020;1:88–99. <https://doi.org/10.1038/s41562-019-0718-z>.
31. Stangl M, Achtzehn J, Huber K, Dietrich C, Tempelmann C, Wolbers T. Compromised grid-cell-like representations in old age as a key mechanism to explain age-related navigational deficits. *Curr Biol*. 2018;28(7):1108–1115.e6. <https://doi.org/10.1016/j.cub.2018.02.038>.
32. Gellersen HM, Guell X, Sami S. Differential vulnerability of the cerebellum in healthy ageing and Alzheimer’s disease. *Neuroimage Clin*. 2021;30:102605. <https://doi.org/10.1016/j.nicl.2021.102605>

Publisher’s Note Springer Nature remains neutral with regard to jurisdictional claims in published maps and institutional affiliations.