



HAL
open science

Early experience with COVID-19 in kidney transplantation

P. Toby Coates, Germaine Wong, Tilman Drueke, Brad Rovin, Pierre Ronco

► **To cite this version:**

P. Toby Coates, Germaine Wong, Tilman Drueke, Brad Rovin, Pierre Ronco. Early experience with COVID-19 in kidney transplantation. *Kidney International*, 2020, 97 (6), pp.1074-1075. 10.1016/j.kint.2020.04.001 . hal-03915915

HAL Id: hal-03915915

<https://hal.sorbonne-universite.fr/hal-03915915>

Submitted on 6 Jun 2023

HAL is a multi-disciplinary open access archive for the deposit and dissemination of scientific research documents, whether they are published or not. The documents may come from teaching and research institutions in France or abroad, or from public or private research centers.

L'archive ouverte pluridisciplinaire **HAL**, est destinée au dépôt et à la diffusion de documents scientifiques de niveau recherche, publiés ou non, émanant des établissements d'enseignement et de recherche français ou étrangers, des laboratoires publics ou privés.



Distributed under a Creative Commons Attribution - NonCommercial - NoDerivatives 4.0 International License

Early experience with COVID-19 in kidney transplantation



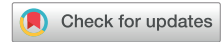

OPEN

Kidney International (2020) **97**, 1074–1075; <https://doi.org/10.1016/j.kint.2020.04.001>

KEYWORDS: COVID-19; education; kidney transplantation; transplantation

Copyright © 2020, Published by Elsevier, Inc., on behalf of the International Society of Nephrology. This is an open access article under the CC BY-NC-ND license (<http://creativecommons.org/licenses/by-nc-nd/4.0/>).

In this edition of *Kidney International*, we publish 2 series of patients who had undergone kidney transplantation during the coronavirus disease 2019 (COVID-19) pandemic that have taken different approaches to transplant immunosuppressive therapy and antiviral treatment in the early days of the developing pandemic in the United Kingdom and Italy. The first series of 7 cases of COVID-19 infection in patients who had undergone kidney transplantation comes from St. George's, St. Helier's, and King's College Hospitals in south London, United Kingdom,¹ and the second series of 20 cases originates from Spedali Civili University Hospital in Brescia, Italy.² The general opinion regarding viral susceptibility in transplant recipients based on previous experience is that immunocompromised individuals are at greater risk of severe infection because of an impaired immune system, particularly among those with concurrent comorbidities. There is a lack of information about the impact of COVID-19 on patients who had undergone kidney transplantation, despite over 800,000 global cases being reported worldwide to date. Now Banerjee *et al.*¹ provide a real-world experience of managing 7 patients who had undergone kidney transplantation during the developing COVID-19 pandemic. Overall, 2 of these recipients were managed on an outpatient basis, and the other 5 required hospital admission: 4 were in intensive care units and 1 patient died. This experience has some important clinical messages for transplant recipients and for transplant programs. First, successful home management for patients who are positive for COVID-19 in the community provides some reassurance that some milder cases of kidney transplantation may be successfully managed without hospitalization. Second, 2 of these reported cases were transplanted within 3 months of the pandemic being declared and thus provide experience of clinical outcomes during the period of maximal medical immunosuppression.¹ Patient 3 was transplanted in December 2019, before the

first case of COVID-19 was reported in the United Kingdom (January 2020), and presented on March 10, 2020, at a time when 373 COVID-19 cases had been reported. This patient developed severe respiratory disease requiring ongoing ventilation and became anuric. Patient 5 was transplanted on February 29, 2020, when the United Kingdom had recorded 20 cases, and then presented on March 13, 2020, when 797 COVID-19 cases had been recorded. In this patient, the graft has been maintained without severe respiratory involvement and the need for ventilation. During the period from December 2019 until mid-March 2020, the St. George's unit performed 32 transplants. Importantly in these patients from the United Kingdom, the immunosuppressive management was predominantly reduction and general supportive therapy without specific antiviral therapeutics.

In the second series of clinical cases from Brescia, Italy, a contrasting approach was taken to the management of 20 patients who had undergone kidney transplantation who were infected with COVID-19 with severe acute respiratory syndrome coronavirus 2 pneumonia. In this series by Alberici *et al.*,² all patients had baseline immunosuppression withdrawn. In 19 of 20 cases, methylprednisolone 16 mg daily was added and antiviral therapy (lopinavir plus ritonavir, darunavir plus ritonavir, or darunavir plus cobicistat) and hydroxychloroquine commenced. In a subgroup of 6 patients, the humanized anti-interleukin-6 receptor monoclonal antibody tocilizumab was also added (see their Table 2 and Supplementary Material²). The choice of lopinavir + ritonavir was made to target viral replication in combination with hydroxychloroquine, which was added to help reduce viral replication. Dexamethasone and tocilizumab, given to counter the cytokine storm, were felt to be critical in acute respiratory distress syndrome seen with COVID-19 infection. Despite these impressive, seemingly logical therapeutic interventions and use of supportive antibiotics (noting that azithromycin was not

P. Toby Coates¹,
Germaine Wong²,
Tilman Druke³,
Brad Rovin⁴
Pierre Ronco⁵ and
Associate Editors, for the
Entire Editorial Team⁶
¹Renal and Transplantation
Services, Royal Adelaide
Hospital, Adelaide, South
Australia, Australia; ²School of
Public Health, University of
Sydney, Sydney, New South
Wales, Australia; ³Hopital Paul
Brousse, Bat 15/16, Inserm U-
1018, Team 5, CESP, Villejuif
Cedex, France; ⁴Internal
Medicine–Nephrology, The Ohio
State University, Columbus,
Ohio, USA; and ⁵Institut
National de la Santé et de la
Recherche Médicale (Inserm),
Unité Mixte de Recherche
S1155, Hôpital Tenon, Paris,
France

Correspondence: P. Toby
Coates, Royal Adelaide
Hospital, Renal and
Transplantation Services, Level
9 East Wing, North Terrace,
Adelaide, South Australia 5000,
Australia. E-mail: Toby.Coates@sa.gov.au

⁶See the [Appendix](#) for a list of
the Associate Editors.

given as has been suggested by others to be essential in combination with hydroxychloroquine), the clinical outcomes for the transplant patients were poor with 25% mortality mainly due to complications from pneumonia. The renal outcomes for the patients who had undergone kidney transplantation included 6 patients with acute kidney injury and 1 patient requiring hemodialysis. Furthermore, the use of this complex combination of agents in critically ill patients is not also without risks because prolongation of the cardiac QTc interval by both hydroxychloroquine and lopinavir plus ritonavir have been reported. More importantly, a recently published trial of lopinavir plus ritonavir found no significant benefits in terms of viral clearance and survival between the treatment and the no-treatment arms. Moreover, both antiviral agents interact with calcineurin inhibitors, causing marked inhibition of metabolism and potentially high readings. So, what can we take from these first fascinating reports? First, the investigators should be congratulated for initiating bold, logical, yet different antiviral strategies very early on in the pandemic, allowing the transplant world to see the first results of antiviral therapy in immunocompromised patients who had undergone transplantation. While the current evidence is largely extrapolated from observational data and case series, the novel clinical experience with anti-interleukin-6, which was applied in worsening respiratory cases by Alberici *et al.*,² provided some potential hope that this strategy might be helpful in the future and could be a potential component for future trials. However, the approach of aggressive immunosuppression withdrawal and anti-inflammatory combination of drugs did not achieve the survival benefits we would have hoped for. By contrast, the smaller series from the United Kingdom with more gentle immunosuppression reduction and no anti-inflammatory drugs still had poor outcomes (14% mortality), but 2 patients were managed in the community with this approach. The use of hydroxychloroquine in the patients in Italy did not seem to provide any additional benefit compared with those in the patients in the United Kingdom. Of note, the first reported kidney transplantation

recipient in the world from Wuhan³ also had undergone immunosuppression minimization and kept the transplant.

Unfortunately, many confounding and selection biases, not least of which is the small sample size in both studies, do not allow us to draw firm conclusions from these fascinating first experiences. Other strategies including switch therapies from tacrolimus to cyclosporine (with its known *in vitro* antiviral effect) are potential avenues for future exploration.

However, taken together, these important early experiences underscore the increased risk to recipients of kidney transplantation during the developing pandemic and strongly support the decision to suspend transplantation programs (where possible) except for exceptional cases. Sharing clinical experience with these cases is crucial and the editors of *Kidney International* would like to inform our readers of the link to the International Transplantation Societies roundup of COVID-19 responses (<https://tts.org/txjccovid19>).

The clinical management of patients with COVID-19 infection who had undergone kidney transplantation will clearly vary with clinical presentation and with growing experience from transplant units worldwide. Randomized trials will likely be impossible in this situation and therefore publishing cases and international efforts to gather information and develop a data repository from around the world will provide the information the field needs to move forward safely after this pandemic ends.

APPENDIX

List of Associate Editors

Olivier Devuyst, Jürgen Floege, Agnes B. Fogo, T. Alp Ikizler, Masaomi Nangaku, Jai Radhakrishnan, and Christina Wyatt.

REFERENCES

1. Banerjee D, Popoola J, Shah S, et al. COVID-19 infection in kidney transplant recipients. *Kidney Int.* 2020;97:1076–1082.
2. Alberici F, Delbarba E, Manenti C, et al. A single center observational study of the clinical characteristics and short-term outcome of 20 kidney transplant patients admitted for SARS-CoV2 pneumonia. *Kidney Int.* 2020;97:1083–1088.
3. Zhu L, Xu X, Ma K, et al. Successful recovery of COVID-19 pneumonia in a renal transplant recipient with long-term immunosuppression [e-pub ahead of print]. *Am J Transplant.* <https://doi.org/10.1111/ajt.15869>. Accessed March 17, 2020.