



HAL
open science

The choroidal nervous system: a link between mineralocorticoid receptor and pachychoroid

Bastien Leclercq, Allon Weiner, Marta Zola, Dan Mejlacowicz, Patricia Lassiaz, Laurent Jonet, Emmanuelle Gélizé, Julie Perrot, Say Viengchareun, Min Zhao, et al.

► To cite this version:

Bastien Leclercq, Allon Weiner, Marta Zola, Dan Mejlacowicz, Patricia Lassiaz, et al.. The choroidal nervous system: a link between mineralocorticoid receptor and pachychoroid. *Acta Neuropathologica*, 2023, 146 (5), pp.747-766. 10.1007/s00401-023-02628-3 . hal-04205486

HAL Id: hal-04205486

<https://hal.sorbonne-universite.fr/hal-04205486v1>

Submitted on 13 Sep 2023

HAL is a multi-disciplinary open access archive for the deposit and dissemination of scientific research documents, whether they are published or not. The documents may come from teaching and research institutions in France or abroad, or from public or private research centers.

L'archive ouverte pluridisciplinaire **HAL**, est destinée au dépôt et à la diffusion de documents scientifiques de niveau recherche, publiés ou non, émanant des établissements d'enseignement et de recherche français ou étrangers, des laboratoires publics ou privés.

Copyright

The choroidal nervous system: A link between mineralocorticoid receptor and pachychoroid

Bastien Leclercq¹, Allon Weiner², Marta Zola^{1,3,4}, Dan Mejlacowicz¹, Patricia Lassiaz¹, Laurent Jonet¹, Emmanuelle Gélizé¹, Julie Perrot⁵, Say Viengchareun⁵, Min Zhao¹, Francine Behar-Cohen^{1,3,4}.

¹ Centre de Recherche des Cordeliers, Inserm, Université Paris Cité, Sorbonne Université, Physiopathology of ocular diseases : Therapeutic innovations, Paris, France

² Sorbonne Université, Inserm, Centre d'Immunologie et des Maladies Infectieuses, Cimi-Paris, Paris, France.

³ Ophthalmopole Cochin University Hospital, Assistance Publique-Hôpitaux de Paris, France

⁴ Hopital Foch, Suresnes, France

⁵ Université Paris-Saclay, Inserm, Physiologie et Physiopathologie Endocriniennes, 94276, Le Kremlin-Bicêtre, France

Corresponding author

Francine Behar-Cohen, 15 rue de l'Ecole de Médecine 75006 Paris, France, francine.behar@gmail.com

Acknowledgments

We acknowledge the ImagoSeine core facility of the Institut Jacques Monod, member of the France BioImaging infrastructure (ANR-10-INBS-04) and GIS-IBiSA and the support of the Region Île-de-France (Sesame). We thank the Function Exploration Center for their technical support. We thank Michaël Nicolas, Laura Kowalczyk and Alexandre Moulin from the Gonin Ophthalmic Hospital in Lausanne for their support in getting Human donor eyes. This work was supported by grants from Agence Nationale de la Recherche (ANR-20-CE17-0034 MR-A-MD) and by the Union Des Aveugles Et Deficients Visuels (UNADEV ITMO Neurosciences).

Abstract

Central serous chorioretinopathy (CSCR) belongs to the pachychoroid spectrum, a pathological phenotype of the choroidal vasculature, which blood flow is under the choroidal nervous system (ChNS) regulation. The pathogenesis of CSCR is multifactorial, with the most recognized risk factor being intake of glucocorticoids, that activate both the gluco and the mineralocorticoid (MR) receptors. As MR overactivation is pathogenic in the retina and choroid, it could mediate the pathogenic effects of glucocorticoids in CSCR. But the role of MR signaling in pachychoroid is unknown and whether it affects the ChNS has not been explored.

Using anatomico-neurochemical characterization of the ChNS in rodents and humans, we discovered that beside innervation of arteries, choroidal veins and choriocapillaries are also innervated, suggesting that the entire choroidal vasculature is under neural control. The numerous synapses together with calcitonin gene-related peptide (CGRP) vesicles juxtaposed to choroidal macrophages indicate a neuroimmune crosstalk. Using ultrastructural approaches, we show that transgenic mice overexpressing human MR, display a pachychoroid-like phenotype, with signs of choroidal neuropathy including myelin abnormalities, accumulation and enlargement of mitochondria and nerves vacuolization. Transcriptomic analysis of the RPE/choroid complex in the transgenic mice reveals regulation of corticoids target genes, known to intervene in nerve pathophysiology such as *Lcn2*, *rdas1/dexas1*, *S100a8* and *S100a9*, rabphilin 3a (*Rph3a*), secretogranin (*Scg2*) and Kinesin Family Member 5A (*Kif5a*). Genes belonging to pathways related to vasculature development, hypoxia, epithelial cell apoptosis, epithelial mesenchymal transition, and inflammation, support the pachychoroid phenotype and highlight downstream molecular targets. Hypotheses on the imaging phenotype of pachychoroid in humans are put forward in the light of these new data.

Our results provide evidence that MR overactivation causes a choroidal neuropathy that could explain the pachychoroid phenotype found in transgenic mice overexpressing human MR. In patients with pachychoroid and CSCR in which systemic dysautonomia has been demonstrated, MR-induced choroidal neuropathy could be the missing link between corticoids and pachychoroid.

Keywords: Mineralocorticoid, pachychoroid, neuropathy, choroid, innervation, CSCR

Introduction

The choroid is a highly vascularized structure located between the sclera and the retinal pigment epithelium (RPE), responsible for nutriment and oxygen supply to the photoreceptor cells that ensure phototransduction. In humans, the suprachoroid, leaning against the sclera, is followed by three vascular layers with vessels of decreasing size, Haller's layer, Sattler's layer and then the choriocapillaris layer, which is juxtaposed to Bruch's membrane overhung by the RPE [33] (**Supplementary Figure 1**). The choroid ensures several functions essential for retinal homeostasis. It meets the metabolic needs of photoreceptors through adjusted blood perfusion, controls the oncotic gradients between the retina and the sclera, ensures heat dissipation and contributes to focalization by thickness variations and by non-vascular smooth muscles activity [60, 75]. Choroidal and RPE dysfunction together with choroidal inflammation, are the primary mechanisms of numerous eye diseases.

Pachychoroid is an imaging phenotype, identified on spectral domain optical coherence tomography (SD-OCT) by the presence of dilated choroidal veins, possibly resulting from venous overload [66], and by an effacement of the overlying capillaries. Indocyanine-green (ICG) angiography shows vascular hyperpermeability and typical mid-phase hyperfluorescent plaques that correspond to focal area of abnormal RPE [10, 30]. The occurrence of RPE leaks may cause serous retinal detachments that characterize Central serous chorioretinopathy (CSCR), a well-defined entity [4, 10, 11, 25, 38] within the “pachychoroid disease spectrum” [9, 19]. CSCR is the fourth cause of visual impairment in mid-aged men and can cause permanent loss of vision in complex cases [20, 24, 54]. The pathogenesis of CSCR is multifactorial and not fully understood with glucocorticoids (GCs) intake being the most unanimously recognized risk factor [12, 23, 56], through mechanisms that remain unclear. Indeed, GCs are known as potent vasoconstrictor and anti-edematous drugs [77, 83] but in CSCR that is induced and aggravated by GCs, choroidal vessels are vasodilated and edema results from subretinal fluid accumulation. How GCs favor vascular dilation and edema in CSCR remains to be understood. GCs exert their effects via two receptors, the glucocorticoid receptor (GR) and the mineralocorticoid receptor (MR). While glucocorticoids action via GR activation is anti-inflammatory, MR pathway activation has been associated with deleterious effects such as endothelial dysfunction and vascular inflammation, oxidative stress, inflammation and fibrosis in a number of organs [42]. In the retina, MR pathway overactivation has been shown to be pro-inflammatory, pro-edematous and pro-angiogenic [5, 78, 79]. Hyperactivation of MR pathway has thus been proposed as a potential mechanism explaining the deleterious effects of GCs in CSCR [24]. More recently, it has been reported that mouse over-expressing human MR display choroidal and RPE pathology including choroidal vessels dilation, increased permeability and RPE disorganization,

mimicking pachychoroid epitheliopathy [15, 76]. On the other hand, transcriptomics analysis of the RPE/choroid complex performed after aldosterone intraocular injection, which activates MR, revealed a significant down-regulation of pathways associated with neuronal activity, synapse organization, neurotransmitter/vesicles transports and exocytosis [15] suggesting a dysregulation of the choroidal nervous system (ChNS). But to date, the role of corticoids on the ChNS has not been explored.

In the past 40 years, Several groups have described the ChNS in birds and mammals, showing sensory input from the trigeminal ganglion (TG), sympathetic input from the superior cervical ganglion (SCG) and a parasympathetic input from the pterygopalatine/sphenopalatine ganglion (PPG), that forms a dense and complex network [57, 62], that controls all choroid functions. The sympathetic input is supplying the choroid with noradrenaline (NA) and neuropeptide Y (NPY) mediating a vasoconstrictive effect while decreasing the choroidal blood flow (ChBF) to limit overperfusion in case of elevated systemic blood pressure [8, 62]. The parasympathetic input mediated by acetylcholine (ACh), nitrite oxide synthase (NOS) and vasoactive intestinal peptide (VIP), induces vasodilation and increases the ChBF to compensate systemic hypotension [44, 62]. The sensory fibers releasing calcitonin-gene related peptide (CGRP) and substance P (SP), might induce vasodilatation in response to temperature raise [6, 62, 68]. In humans, intrinsic choroidal neurons (IChNS) have also been described, organized in plexus and concentrated below the fovea in the deep choroidal layers [32, 61, 62]. They are mainly NOS and VIP-positive and some are CGRP-positive [27], indicating parasympathetic/sensory vasodilatory effect. They also receive sympathetic (tyrosine hydroxylase (TH)-positive), parasympathetic (choline acetyltransferase (ChAT)-positive) and sensory terminals (CGRP-positive), suggesting that autonomous and sensory regulations [53] contribute to foveal ChBF control and to the retinal alignment within the focal plan [57, 62]. Overall, the ChNS can regulate the ChBF upon sensory responsiveness to pressure and temperature variations. But whether corticoids intervene in the ChNS regulations have not been evaluated.

Based on our previous observation that MR overexpression causes a pachychoroid-like phenotype in mice and that overactivation of MR by aldosterone regulates mainly the expression of genes involved in ChNS components[15], we hypothesize that MR-induced pachychoroid-like phenotype could result from a choroidal neuropathy.

Material & Methods

Human tissue preparation

Two eyes from two donors (for science) were obtained from the Lausanne Eye Bank (CER-VD N°340/15). The individuals were not diabetic and had no specific ocular disease history but the retina imaging of these donors was not accessible. One eye, from a 71-year-old male donor (postmortem

delay of 15 hours) was fixed in 4% paraformaldehyde (PFA) over night and preserved in 1% PFA for flat-mount immunohistochemistry. After removing the cornea and lens, the remaining posterior segment of the eye was flat-mounted and dissected to remove the neural retina. The posterior segment was cut into 4 quarters and the RPE/choroid was separated from the sclera after section of the vortex veins, the RPE cells were removed manually using a soft sponge. Immunohistochemistry was performed on the remaining choroid containing minimal RPE cells on the surface, using the procedures and antibodies described in the “immunostaining” section. The other eye, from a 69-year-old woman (postmortem delay of 10 hours) was processed for semithin and ultrathin sections. The eye was fixed in 2.5% glutaraldehyde in cacodylate buffer (0.1 M, pH 7.4). After one hour fixation, it was dissected, and the anterior segment and lens were removed. The posterior part was fixed for a further 5 hours, dehydrated in a graded alcohol series (50%, 70%, 95% and 100%), cut in several pieces and embedded in epoxy resin. Semithin sections (1 μ m) were cut and stained with toluidine blue. Ultrathin sections (80nm) were contrasted by uranyl acetate and lead citrate and observed with a transmission electron microscope and photographed.

Animals and ethical concerns

Wild-type male and female Sprague-Dawley rats (n=30) were obtained from Janvier Labs (Le Genest-Saint-Isle, France) and kept in a 12:12 light dark cycle with drink/food *ad-libitum* at the Function Exploration Center (CEF, Campus des Cordeliers, Université Paris-Sorbonne, Paris). Sprague-Dawley rats were used to avoid the non-specific staining of monoclonal mouse antibodies and to limit the interference of choroidal pigmentation. To study the consequences of MR overexpression on the ChNS, we used P1.hMR mice, which overexpress the human MR (hMR) gene, under the control of the proximal P1 promoter of the *NR3C2* in all aldosterone target tissues. P1.hMR Mice, generated under a C57Bl/6 background, were generously shared by Dr Say Viengchareun (Inserm U1185, Paris-Saclay University, le Kremlin Bicêtre, France). This model gave new insights into MR-related-pathophysiology in cardiac and renal functions [48]. Experiments have been conducted in accordance with the European Communities Council Directive 86/609/EEC and the protocols have been approved by local ethical committees (#25158-2020041903191320 v3).

Triamcinolone treatment in P1.hMR mice and histological analysis

Females & Males P1.hMR mice (n=5) and their littermates (n=5) received a single sub-conjunctival injection of Triamcinolone (1mg/kg). One week after injection, mice were euthanized by cervical dislocation and eyes were collected and fixed for 2 hours in a mix of 4% paraformaldehyde and 0.5% glutaraldehyde. Samples were dehydrated in a graded alcohol series (70%, 95%) for 2 hours each

before being embedded using HistoResin standard kit protocol (BioSystems, Hofackerstrasse, Switzerland). Then, 5µm transversal eye sections were performed using a microtome, dried on slides, and stained for 2 minutes in 1% Toluidine blue. Finally, sections were observed in bright-field microscopy with oil immersion (model Olympus BX51, Olympus, Rungis, France).

Sampling and rat tissue preparation for immunostaining

Male and female rats were euthanized by intraperitoneal injection of EUTHASOL VET (300mg/Kg). After death, eyes were removed and incubated in 4% PFA during 1 hour for fixation. Then, eyes were either dissected for flat-mounting of the sclera-choroid-RPE complex or incubated in 30% sucrose solution over-night before being embedded in Tissue-Tek OCT (Optimal cutting temperature compound) and stored at -80°C. The sclera-choroid-RPE complexes were immediately used for immunostaining. Transverse cryosections of 12µm were performed using a cryostat, mounted on superfrost plus slides (Epredia™ SuperFrost Plus™, Fisher Scientific, Illkirch, France) and stored at -20°C before immunostaining protocol.

Immunostaining

Rat sclera-choroidal-RPE complexes and human choroid pieces were incubated for 1 hour in a pre-incubation solution (phosphate-buffered saline (PBS) 0.1M, 10% Normal goat serum, 0.01% triton X100) at room temperature (RT). Then, tissues were incubated with the primary antibodies at appropriate dilution (**Table 1**) and phalloidin-rhodamine (1:200, Thermo Fisher Scientific, France) or Lectin-FITC (1:200, L32478, Invitrogen™ Thermo Fisher Scientific, France) in a buffer solution (PBS 0.1M, 5% Normal donkey serum, 0.01% triton X100) during 5 days at 4°C under gentle agitation. After 6 X 30 min consecutive washings with 0.1M PBS / 0.01% triton X100, tissues were incubated for 3 hours at RT with the adequate secondary antibodies diluted at 1:1000. After 4 X 30min successive washings, tissues were flat mounted using Dako Omnis Fluorescence Mounting Medium (Agilent, Les Ulis, France). Similar protocol was applied for immunostaining on transversal cryosections, with overnight (4°C) incubation for the primary antibody and 1 hour (at RT) for secondary antibody incubation. Images were acquired using a fluorescence microscope (model Olympus BX51, Olympus, Rungis, France) or a confocal microscope (model Zeiss LSM710, Zeiss, Rueil Malmaison, France).

Table 1. List of antibodies

Antigen	Supplier	Reference	Host specie	Dilution	Targeted structure
TUBB3	Biologend, San Diego, United States	801202	Mouse	1:500	Neuronal soma, axon and dendrite
IBA1	Fujifilm Wako, Neuss, Germany	019-19741	Rabbit	1:500	Macrophages
NPY	Cell signaling, Danvers, United States	CST11976	Rabbit	1:500	Sympathetic fibers
α SMA	Abcam, Cambridge, England	ab5694	Rabbit	1:100	Vascular walls, arteries and veins
Synaptophysin		ab8049	Mouse	1:500	Synapses
VIP		ab22736	Rabbit	1:500	Parasympathetic fibers
CGRP		ab81887	Mouse	1:200	Sensory nervous fibers
PGP9.5		ab108986	Rabbit	1:500	Neuronal soma, axon and dendrite
NF200	Sigma-Aldrich Darmstadt, Germany	N-4142	Rabbit	1:100	Neuronal soma, axon and dendrite
ChAT		AB-144P	Goat	1:200	Parasympathetic fibers
Collagen IV	Novusbio, Centennial, United States	NB120-6586	Rabbit	1:100	Choroidal vessels

Tissue preparation and transcriptomics analysis

Five months old male P1.hMR mice (n=3, 6 eyes) and their age- and sex-matched wild-type (WT) littermates (n=2, 4 eyes) were euthanized, eyes were removed and dissected on ice to isolate the sclera-choroid-RPE complexes, which were immediately frozen in liquid nitrogen (2 eyes from the same animal were pooled). RNA-extraction was performed within a few days using Qiagen RNeasy KIT (Cat. 74004, Qiagen®, Hombrechtikon, Switzerland) and 500 ng of extracted RNA were sent for RNA sequencing at the iGenSeq transcriptomic platform of the Brain and Spine Institute (ICM, Paris, France). Quality of raw data was evaluated with FastQC. Poor quality sequences and adapters were trimmed or removed with fastp, using default parameters, to retain only good quality paired reads. Illumina DRAGEN bio-IT Plateform (v3.8.4) was used for mapping on mm10 reference genome and quantification with genecode vM25 annotation gtf file. Library orientation, library composition and coverage along transcripts were checked with Picard tools. The transcriptomic data were analyzed on the online platform of the Paris Brain institute (quby.icm-institute.org). Firstly, differential expression analysis using edgeR method was assessed to determine the differentially expressed genes (adjusted

P-value (pFDR), FDR threshold set at 0.05, log₂ fold-change threshold set at 0.5). Then, an enrichment analysis was performed (by over-representation analysis) in different gene-set collections (MSigDB database) including Hallmark gene sets (H), Reactome gene sets (Reactome subset of Canonical pathways) and Gene Ontology gene sets (C5:GO).

Mouse tissues preparation for semithin and transmission electron microscopy (TEM)

Five-month-old male and female P1.hMR mice (n=3) and their WT littermate (n=3) were euthanized, and eyes were fixed with 2.5% glutaraldehyde for histological and TEM studies. Briefly, eyes were rinsed in cacodylate buffer for 2 hours before being postfixed with osmium tetroxide (OsO₄ 2% in cacodylate buffer). Then, samples were dehydrated in a graded alcohol series (70%, 90% and 100%) for 15 minutes each, before being embedded using LX112 embedding kit (Ladd Research Industries, Williston, United States). The polymerization occurred at 60°C for 48 hours. Blocks were finally cut using an ultramicrotome, either for semithin sections (1 µm thickness and stained with toluidine blue) or ultrathin sections (80 nm). Ultrathin sections were then contrasted and observed with a TEM.

Serial-block-face Scanning-electron-microscopy (SBF-SEM)

SEM-SBF study was conducted at the Jacques Monod institute ImagoSeine platform (Université Paris Cité, CNRS). Mouse eyes were fixed with a mix of 1% glutaraldehyde and 3% paraformaldehyde (n=6, 3 P1.hMR and 3 WT mice). Samples were washed 3 times with 1X PBS and post-fixed for 1 hour in a reduced osmium solution containing 1% osmium tetroxide, 1.5% potassium ferrocyanide in PBS1X buffer, followed by incubation with a 1% thiocarbonylhydrazide (TCH) solution in water for 20 minutes at RT. Subsequently, samples were fixed with 2% OsO₄ in water for 30 minutes at RT, followed by 1% aqueous uranyl acetate at 4 °C overnight. The samples were then subjected to bloc Walton's lead aspartate staining and placed in a 60 °C oven for 30 minutes. Samples were then dehydrated in graded concentrations of ethanol for 10 minutes each. The samples were infiltrated with 50% Agar low viscosity resin (Agar Scientific Ltd) overnight or 2 hours and 100% Agar low viscosity resin overnight. The resin was then changed with 100% Agar low viscosity for 1 hour, two times and the samples further incubated during 1 hour prior to polymerization for 18 hours at 60 °C. The polymerized samples were mounted onto special aluminum pins for SBF imaging (FEI Microtome 8mm SEM Stub, Agar Scientific), with two-part conduction silver epoxy kit (EMS, 190215). Mounted samples were trimmed and inserted into a TeneoVS SEM (Thermo Fisher Scientific). Acquisitions were performed with a beam energy of 2kV, a current of 200pA, in LowVac mode at 40Pa, a dwell time of 1µs per pixel, a pixel size of 10nm and sections of 100nm. The scanning was focused on large choroidal nerves and nearby

choroidal fibers. Data alignment and segmentation were performed using Amira software (Thermo Scientific™).

Clinical multimodal imaging analysis

Clinical images from one patient diagnosed with complex CSCR and widespread pigment epitheliopathy were collected. The study adhered to the tenets of Declaration of Helsinki and the French legislation. Indocyanine green angiography (ICG-A) and fluorescein angiography (FA) were performed with Spectralis (Heidelberg Engineering, Heidelberg, Germany). Spectral-domain optical coherence tomography (SD-OCT) with enhanced depth imaging (EDI) was carried out on the same machine, using the built-in calliper for measurements. Infrared en-face images (IR) were obtained simultaneously with the SD-OCT as part of the routine predefined acquisition module.

Results

Anatomical and neurochemical characterization of rat choroidal nervous system (ChNS)

In albinos rats, Tubulin $\beta 3$ (TUBB3) staining on flat mounted eye fundus allows the visualization of the entire nerve network within the choroid (**Figure 1**). While the general ChNS organization displays similarities between individuals and a typical pattern, interindividual variations are noticeable in the distribution of nerve ramifications. Animals from the same age and sex might display differences in the trajectories, diameters and even in presence/absence of large nerves. Nonetheless, a general organization shared by most animals allows to draw a schematic pattern of the rat ChNS anatomy (**Figure 1a scheme**).

The largest nerves are entering the choroid nearby the optic nerve in the superior and in the inferior part of the choroid (**Figure 1a**), corresponding in humans to short and long ciliary nerves. Most of the largest fibers follow a radial organization, starting from the optic nerve zone to the periphery. Two large nerves emerging just above the optic nerve (**stars, Figure 1a**) and generally bifurcate either toward the superior choroid or to the long posterior ciliary arteries (LPCA). Nerves nearby the LPCA form “bridge” like structures, passing above the LPCA. Then, these large nerves either continue all along the LPCA or bifurcate and go straight respectively to the nasal and temporal inferior part of the choroid. Two others large nerves emerge from a common origin nearby the inferior nasal and temporal zone of the optic nerve respectively (**arrows, Figure 1a**). These nerves pass above the LPCA and bifurcate to either follow the LPCA trajectory, joining the fibers which come from the superior choroid, or go through the inferior choroid making ramifications at the periphery. This part of the ChNS innervates the inferior branch (IF) as well (**Figure 1a-d**). If these large choroidal nerves follow a radial organization, they are also connected to each other through large “perpendicular” bifurcations (**Figure 1a**) in the manner of a “spider web”, notably in the inferior part of the choroid. Thus, large radial

choroidal nerves are forming an important network including large primary routes and thinner secondary connections. This network seems to be complementary to the choroidal innervation which arises from the ciliary artery.

While ciliary nerves make collaterals to innervate nearby choroidal structures, their diameter remain quite constant along their trajectory up to the limbus/cornea. Hence, the choroid is largely innervated by fibers entering the choroid with the ciliary artery nearby the optic nerve and partially by fibers from ciliary nerves along their trajectory through the choroid (**Figure 2**). Innervation is dense around the arterial network (the LPCA and the IF being densely innervated), bifurcating gradually at the arteries-arterioles transitions (**Figure 1b-e**) with gradual density decrease toward the periphery. Interestingly, significant innervation is also found around the veins (**Figure 1-2**). On choroid/retina sections (**Figure 1f-g**), TUBB3 used to identify the nerves, shows fibers located also around the choriocapillaris and up to the RPE cells, suggesting that the choriocapillaris and the RPE receive ChNS inputs.

Immunostaining on flat-mounted choroid identifies the neurochemical nature of the sympathetic, parasympathetic, and sensory fibers (**Figure 2**). VIP/ChAT-positive fibers, NPY-positive fibers and CGRP-positive fibers are all found within the large nerves/ciliary nerves (**Figure 2e-k**). Furthermore, the three markers are robustly expressed all along the ciliary nerves until the peripheral choroid, indicating a strong role of the autonomous and sensory nervous systems within the limbus/cornea. Numerous ciliary nerves bifurcations entering the choroid, are CGRP-positive. Outside the ciliary nerves, the parasympathetic nervous system is the most represented component of the choroidal innervation (**figure 2d-f**), consistent with a previous functional study on the need for an important choroidal/outer retinal oxygenation [62]. VIP-positive fibers are organized around the arterial system, including the LPCA and around the venous system and in the intervascular space. The sympathetic nervous system (**figure 2g-i**) is present in the ciliary nerves and is almost exclusively organized around the choroidal vessels (artery and veins), with very few NPY-positive fibers found in the intervascular space. Finally, the sensory nervous system is the less represented part of the ChNS (**Figure 2j-l**), but is dense within the ciliary nerves, forming multiple bifurcations innervating the choroid. CGRP-positive fibers are distributed around the choroidal vessels and in the intervascular space.

Around choroidal vessels, together with the dense network of IBA1 positive macrophages, synaptophysin staining shows the dense and well-organized network of synapses that seems to coordinate the immune cross talk between nerves, vessels and macrophages (**Figure 2m-o**). More specifically, CGRP positive vesicle were aligned along macrophages, suggesting that CGRP modulates macrophage activity (**Figure 2p-r**). These observations highlight a neurogenic control of the choroidal innate immune system, including through sensory regulation.

Ultrastructural analysis of the rodent choroidal innervation was performed using transmission electron microscopy (TEM) and Serial Block Face - Scanning Electron Microscopy (SBF-SEM) (**Figure 3**). It shows that large choroidal nerves contain both large, myelinated fibers and numerous groups of non-myelinated fibers (**Figure 3a-c-d**), together with adjacent myelinating Schwann cells (mSC) and non-myelinating Schwann cells (nmSC). Outside of ciliary nerves, the non-myelinated fibers that fill the intervascular space extend anteriorly to innervate the choriocapillaries (**Figure 3a-b**) as shown by SBF-SEM, which allows the tracking and the 3D reconstruction of these fibers (**Figure 3b – Supplementary file 1**), confirming our immunostaining findings on sections (**Figure 1e-f**).

Anatomical and neurochemical characterization of the human choroidal nervous system

Human peripheral and macular choroid have been obtained by dissection, after gently removing the neuroretina, the RPE and the sclera (**Supplementary Figure 2**). TUBB3, PGP9.5 and NF200 marker have been used to label the nerves while Lectin & collagen IV were used to stain the choroidal vasculature (**Figure 4 – Supplementary Figure 2**). Aside from the large, long and short ciliary nerves, (**Figure 4b**) a very dense and ramified nervous system innervates the choroidal vasculature with visible intrinsic choroidal neurons (IChNS) (**Figure 5a-d**). Unexpectedly, numerous nerve fibers (NF200-positive) innervate the choriocapillaries (white arrows, **Figure 4c**). Neurochemical characterization shows that choroidal vessels receive sensory (CGRP-positive fibers, **Figure 4m-o**), autonomic sympathetic (NPY-positive fibers, **Figure 4i-j**) and parasympathetic (VIP-positive fibers, **Figure 4e-f**) inputs, consistent with what we observed in rats. Interestingly, NPY-positive fibers are found to connect with the choriocapillaris, just under the RPE (**Figure 4k**). In addition to the sensory and autonomic nervous network described before, numerous IChNS are in the macular and the peripheral zone. These neurons with round-shaped nucleus can be found alone or organized in plexi of two or more cells, displaying bipolar or multipolar organization. They are also connected between them, forming their own network within the choroid, and targeting the choroidal vasculature (**Figure 4a and inset**). Neurochemical characterization revealed IChNS containing VIP-vesicles (**Figure 4g-h**), and CGRP-positive vesicles (**Figure 4p**), in accordance with the literature. However, NPY-positive vesicles (**Figure 4l**) were also clearly found within the soma, revealing potential sympathetic properties.

Similar to our observations in rodents, ultrastructural analysis by TEM shows large nerves formed by myelinated and unmyelinated fibers, together with myelinated and non-myelinated Schwann cells (**Figure 4t**). Numerous non-myelinated fibers are in close contact with all vessel types including arteries, veins, and choriocapillaries (**Figure 4u-v**).

hMR overexpression is associated with pachychoroid-like phenotype and with choroidal neuropathy

In transgenic mice overexpressing hMR, several features of chorioretinopathy are observed in semithin sections, in different areas as compared to WT littermates (**Figure 5**). Vascular abnormalities include dilated veins with focal area in direct contact with the Bruch membrane, leading to an effacement of the choriocapillaris (**Figure 5d**), similar to pachyvessels described in humans in spectral domain optical coherence tomography. Abnormal melanosome organization is found in RPE cells with irregular distribution and area of aggregation (**Figure 5d-f**). The large choroidal nerves show signs of neuropathy such as fibers enlargement and myelin disorganization (**Figure 5g**).

In the retina, the most frequent abnormalities in transgenic animals were focal area of elongated undigested photoreceptor outer segments and subretinal deposits (**Figure 5f**). These subretinal deposits were found associated with irregular pigment distribution in the RPE and subretinal migration of RPE cells.

In order to mimic the clinical situation in humans that favors the onset of CRSC, we exposed WT and P1.hMR transgenic mice to a long-acting glucocorticoid, triamcinolone acetonide (TA), injected subconjunctivally. At 8 days, no morphological abnormalities of the retina or choroid were observed in WT mice. In contrast, injection of TA into P1.hMR mice increased the signs of choroidopathy. Choroidal vasodilation was associated with areas of RPE cell migration, proliferation and pigment dispersion (**Supplementary Figure 3b, inset**) and to RPE folds (**Supplementary Figure 3c star, e arrows, f, g arrow**). Major elongation of undigested photoreceptor outer segments (**Supplementary Figure 3c-f**) was associated with focal area of detachments, that could result from the section process in fragile area or to real serous detachments (**Supplementary Figure 3c-f**).

TEM observations in transgenic animals confirms clear signs of neuropathy including myelin and fibers disorganization as well as vacuolization and mitochondrial abnormalities. Myelin abnormalities include local demyelination and important variations in the ratio between fibers thickness and myelin sheet thickness, which are not present in littermates (**Figure 5h-i-k-l**). Large fibers also lost their circular shapes and are often found flattened (**Figure 5k**), with vacuolization and unmyelinated disorganized fibers. Finally, TEM analysis of transgenic mice also showed an increased number of large and osmium-labelled mitochondria inside both myelinated and unmyelinated fibers (**Figure 5l**), constituting a characteristic sign of neuropathy. SBF-SEM acquisitions were used to visualize in 3D the myelin organization in large choroidal nerves of transgenic and littermate animals (**Figure 5j-m-n**). These reconstructions were consistent with the previous observations in TEM, confirming the myelin

disorganizations and irregularity along the nerve in P1.hMR mice (**Figure 5n**). Typical ultrastructural signs of choroidal neuropathy result from mineralocorticoid receptor pathway overactivation in transgenic mice.

To explore the underlying mechanisms of MR-induced choroidopathy, bulk-RNA transcriptome was performed to compare the sclera-choroid-RPE genes expression between P1.hMR mice and their littermates (**Figure 6**). After differential analysis using edgeR method, 101 genes were found differentially expressed in transgenic animals (raw data available on Gene Expression Omnibus [29] with complete gene list in **Supplementary file 2**), with 45 downregulated and 56 upregulated. The enrichment analysis in GO gene sets related to biological process revealed that pathways related to protein localization to presynapse ($pFDR= 0.04340$), vasculature development ($pFDR= 0.00797$), regulation of epithelial cell differentiation ($pFDR= 0.00560$), epithelial cell apoptotic process ($pFDR= 0.01070$) as well as regulation of inflammatory response ($pFDR= 0.01020$) were significantly regulated in P1.hMR animals compared to their WT littermates (**Figure 6c**). In addition, analysis of Hallmark gene sets also showed three significantly regulated biological processes in transgenic animals, including hypoxia ($pFDR= 0,02578$), epithelial mesenchymal transition ($pFDR= 0,002578$) and TNF α signaling via NF- κ B ($pFDR= 0,00188$) (**Figure 6d**).

Choroidal phenotype in patients with pachychoroid-associated central serous chorioretinopathy (CSCR)

In a normal choroid, large vessel diameters are highly variable. Despite being large and protruding anteriorly, the overlying choriocapillaris remains visible as a thin hyporeflective layer in SD-OCT (**Figure 7a**). In eyes with pachychoroid-associated diseases, vascular dilation can be extremely important, leading to choriocapillary compression, and extending up to Bruch's membrane, in areas where the choriocapillaris cannot be distinguished and the overlying RPE forms bumps, displacing the outer retinal bands (**Figure 7b**, arrows). On top of this typical sign, the vessels are surrounded by irregularly shaped hyperreflective structures with blisters, distinct from hyperreflective dots as they do not vary with time or with activity of the disease. Such irregular perivascular hyperreflectivity is very characteristic of this pathology, as previously described [24], and is present in patients whose RPE cells and outer retina are still maintained, as shown in figure 7B of this middle-aged men who presented with resolving CSCR in his left eye. In more advanced and complex CSCR [21], atrophy of the RPE and the outer retina allows a more direct visualization on the choroid, with increased light passing through. An example of such patient is shown in Figure 8, where RPE atrophy is highlighted by the extensive window defect shown in the early phase fluorescein angiography (**Figure 8a**), the highly visible vessels on early phase indocyanine green (ICG)-angiography (**Figure 8c**) and on B-scan SD-OCT with

photoreceptor disorganization and RPE loss (**Figure 8e**). On the infrared image, large choroidal vessels appear dark, surrounded by a white filamentous network particularly dense around vessels (**Figure 8b**). Superposition on infrared image with ICG angiography clearly shows that the hyperreflective network does not correspond to vessels but surround and / or cover them (**Figure 8b**). On SD-OCT B-scan (**Figure 8e-f**), the exact location of one hyperreflective filamentous structure corresponds to a perivascular elongated and individualized band. Comparison with the histological organization of the ChNS highly suggests that those hyperreflective structures, visible on infrared imaging and SD-OCT correspond to pathological nerves, similar to the irregular and dilated nerves imaged in P1.hMR using electron microscopy. The size of the nerves observed in humans as compared to choroidal vessels is compatible with the size of images observed on clinical images.

Discussion

On the importance of the choroidal nervous system in all choroidal functions

In pachychoroid spectrum diseases, choroidal clinical markers and therapeutic targets are focused on the vasculature (pachyvessels [18], venous overload [66], choroidal neovascularization [59], vascular leakage [38] and inflammation (hyperreflective dots, RPE leak, edema), with little to no attention to the choroidal neural system, although choroidal vasculature is under neural control [62]. In this paper, we firstly identified that in addition to innervation of arteries that is well-known, choroidal veins (including vorticosae veins) and choriocapillaries (CC) are also innervated both in humans and rodents. This suggests that ChNS could play the role of a “coordinator”, which not only actively regulates the inflow (arteries) and the outflow (vorticosae veins), but also the flow in the CC. This could have important implications in pathology, as “venous overload” and CC occlusion would thus be the consequence of an active neuronal deregulation.

Our neurochemical analysis confirms previous observations on the nature of ganglions which project to the choroid. Autonomous (sympathetic and parasympathetic) nervous system is mainly organized around the choroidal vasculature with a clear predominance of the parasympathetic component, consistent with Reiner’s team view on the importance of vasodilatation to avoid under-perfusion of the choroid. On the other hand, the sensory nervous system displays a distinct organization, with fibers around choroidal vessels and others covering non-vascularized area. As mechanical and physical stresses (temperature and PH variation) are potential regulators of choroidal blood flow, the CGRP-fibers could strategically sensitize specific choroidal zones, to efficiently detect and rapidly respond to such stimuli. Interestingly, numerous CGRP-fibers are provided from large choroidal nerve bifurcations. Hence, sensory signal would be retrogradely transmitted and could affect large choroidal zones by traveling transversely through secondary routes.

In addition to vessel innervation, our finding strongly suggests a CGRP-mediated neuroimmune cross-talk in the choroid, because CGRP-vesicles are juxtaposed to macrophages as it has been shown in other tissues [22]. Such cross-talk could have intervened in the inhibitory effect of CGRP receptor antibodies in choroidal neovascularization [50]. In addition, the numerous non CGRP-positive fibers connecting with macrophages implies that the neural crosstalk also involves autonomous regulation, and that the choroid could be the site of neurogenic inflammation.

Interestingly, besides the parasympathetic and sensory IChNS, described in humans [27, 32, 61, 73], we observed NPY-positive IChNS. This indicates either the existence of some sympathetic IChNS, or that an autonomous innervation reaches the IChNS, explaining the presence of numerous NPY vesicles. Additional research is needed to clarify the role of IChNS on retina and macula pathophysiology.

Finally, the close vicinity of nerve fibers with the RPE cells highly suggests that the ChNS also controls RPE cells, which in human express VIP receptor 2, a number of cholinergic receptors (A1, A3, A5, A10, B1) and CGRP receptors [74]. Indeed, autonomous innervation contributes to the maintenance of the outer retinal barrier, as shown for VIP which enhances junction proteins and transepithelial resistance in RPE in culture [45], and for NPY involved in Cl⁻ and fluid transport [3].

Overall, the structure and distribution of the ChNS components highlight its role not only in the control of all choroidal vessel types but also in the regulation of immune cells and possibly RPE cell functions (**Supplementary Figure 4**).

MR-induced choroidal neuropathy

Overactivation of the mineralocorticoid signaling contributes to the pathogenesis of several retinal diseases including diabetic retinopathy, choroidal neovascularization and retinopathy of prematurity [5]. In rodent models, MR overactivation, either by chronic aldosterone exposure or by overexpression of the MR (P1.hMR mice), leads to dilated veins in direct contact with Bruch membrane and effacement of the overlying choriocapillaries (“pachyvessel”), irregular pigment distribution in the RPE and subretinal migration of RPE cells [15], which resemble pachychoroid epitheliopathy described in humans [1, 9, 19].

Although MR is expressed in human choroidal endothelial cells, retinal pigment epithelial cells, pericytes and in Schwann cells [74], and regulates the expression of genes involved in pathogenic mechanisms in human RPE cells derived from iPSc [16], the exact mechanism linking overactivation of the mineralocorticoid pathway and pachychoroid phenotype was missing.

Using TEM and SBF-SEM, we show herein typical signs of choroidal neuropathy in P1.hMR mice including myelin abnormalities, accumulation and enlargement of mitochondria and loss of organization and vacuolization of choroidal nerves. Thus, hMR overexpression in mouse causes a pachychoroid-like phenotype and a choroidal neuropathy. Since, the ChNS regulates all choroidal vessels, macrophages and possibly RPE cell functions, choroidal neuropathy secondary to MR overactivation could be the unifying link between all pathological signs.

The involvement of the mineralocorticoid pathway signaling in the dysfunction of the autonomic nervous system has been demonstrated in other organs. In the heart, MR overactivation favors arrhythmia [49, 58] and aldosterone/renin ratio was associated with heart rate variability (HRV), a surrogate of autonomic dysfunction [36]. In addition, MR antagonists (MRA) were shown to exert beneficial effects on autonomic dysfunction in the context of heart failure [26], suggesting that MR signaling pathway exerts a neurohormonal control.

In CSCR patients, in which choroidal phenotype (vasodilation and leakage) could be attributed to MR overactivation, signs of dysautonomia have also been measured such as low HRV [7, 70] and abnormal

pupillometric response [86]. Moreover, MRA regulates macular choroidal blood flow under exercise-induced hypertension, indicating that MRA acts on the neural control of choroidal blood flow [34].

While autonomic nervous system dysfunction has been observed by various methods in patients with CSCR, these abnormalities have not been linked to possible MR hyperactivation, whereas several studies have shown that MR antagonists can act on the pathological signs of the disease [28, 84]. Furthermore, the link between the MR and the autonomic nervous system in other organs has not been clearly elucidated, and to date, no study has demonstrated structural signs of neuropathy in pathologies associated with MR hyperactivation.

Our results therefore provide new evidence that MR hyperactivation induces a choroidal neuropathy that can explain the pachychoroid phenotype in P1.hMR mice that otherwise show systemic signs of dysautonomia such as arrhythmia [47]. These results allow us to hypothesize that in patients with CSCR, the systemic signs of dysautonomia could be linked to the choroidal phenotype through a choroidal neuropathy, possibly induced by MR hyperactivation. This hypothesis will have to be verified in humans by functional methods that remain to be developed.

Molecular mechanisms linking hMR overexpression and pachychoroid pigment epitheliopathy phenotype

Since MR acts as a transcription factor, we have performed a pantranscriptomic differential analysis of the RPE/choroid complex between 5-month-old P1.hMR mice and their WT littermates. Pathways related to vasculature development, hypoxia, epithelial cell differentiation/apoptosis, epithelial mesenchymal transition and inflammation were deregulated supporting the observed phenotype and highlighting potential downstream molecular targets. Amongst the differentially regulated genes in transgenic animals, several are known as corticoids-regulated genes involved in neuropathology and pathology of epithelial tissues. Lipocalin 2 (NGAL encoded by *Lcn2* gene), a known target gene of aldosterone/ MR activation via NF- κ B pathway [14, 51, 72] is a biomarker of neuroinflammation and inhibits remyelination [2, 35, 37]. Ras Related Dexamethasone Induced 1 (*rdas1/dexras1*), upregulated by corticoid [13] induces oligodendrocyte dedifferentiation and myelin injury [43, 81], whilst its deletion promotes neuroprotection.

Aquaporin 3 (*Aqp3*), induced by MR-signaling [46] is increased in human RPE cells in response to hypoxia [39]. Related to this process, Inhibitor of DNA binding 2 (*Id2*) is downregulated by 1.5-fold in P1.hMR mice. This gene is downregulated by aldosterone in the heart [41] and it protects against hypoxia in the RPE [31]. ERBB Receptor Feedback Inhibitor 1 (*Errfi1*), upregulated by glucocorticoids and in P1.hMR promotes the apoptosis of epithelial cells [82].

Genes related to neuroinflammation processes were also found upregulated in transgenic P1.hMR mice including *Sphk1*, *Ccl2*, *S100a8*, *S100a9* and *Socs3*. The sphingosine kinase 1 (*Sphk1*) is linked to

NF- κ B signaling, promoting cytokines production by activated microglia and participating in neuronal injury and neuroinflammation after ischemia [55, 69]. The chemokine Ccl2 is involved in neuropathic pain, inflammation, and in neuro-glia interaction during pathogenesis [85]. *S100a8* and *S100a9* upregulation is representative of a pro-inflammatory state in injured peripheral nerves and induces microglia activation [17, 80]. Finally, several genes related to neuronal function are downregulated in P1.hMR mice, such as genes encoding for rabphilin 3a (*Rph3a*), secretogranin (*Scg2*) and Kinesin Family Member 5A (*Kif5a*), respectively, important for synaptic transmission [67, 71, 87], abundantly expressed by trigeminal neurons innervating the eye [63, 64] and a crucial regulator of neurodegeneration [65]. While an important proportion of neuronal RNA is missing due to the lack of neuronal bodies in the rodent choroid, the regulated genes/pathways reflect potential underlying mechanisms linking chorioretinopathy with choroidal neuropathy.

Potential application for clinical images analysis

In patients with pachychoroid and central serous choroidopathy, typical perivascular densities and hyperreflective structures have been recognized [24], but until now they have not been connected to neural structures. Hyperreflective dots have been identified as potential inflammatory cells, but such dots vary with time and activity of the disease [52], which is very different from the perivascular hyperreflective bands that remain stable over time. While the present work better characterized the ChNS using either histology or immunohistochemistry, recognized its density around vessels, its organization, the large size of certain fibers, the presence of ganglion cells and its proximity with the choriocapillaries, it seems very plausible that the ChNS could be imaged by SD-OCT or infrared images when the RPE is damaged. In case of choroidal neuropathy, the morphological changes of nerves, shown in the P1.hMR mouse model, could translate to the abnormal perivascular structures observed in CSCR cases. Interestingly, genetic variants in VIP receptor 2 (VIPR2), have been associated with choroidal thickness and with pachychoroid-associated CSCR [40], reinforcing the idea of a potential causal link between neural pathology and pachychoroid. The association of this choroidal phenotype with evidence of systemic dysautonomia reinforces the hypothesis that the pachychoroid may result from a choroidal neuropathy.

We recognize some weakness in this study, such as the absence of SD-OCT images in the mouse model and strict anatomical-clinical correlation studies. The resolution of SD-OCT in mouse does not allow to acquire potential ChNS images and human donor eyes with CSCR are, to our knowledge, not available in eye banks. To further progress in correlative studies, we have generated a transgenic rat model that overexpresses hMR and has larger eyes, and that is currently under investigation. The choroid is a difficult tissue to study due to the adherence of the RPE, the presence of pigments and its deep

location, explaining the scarcity of data available on the histological description of human choroidal neural system.

In summary, we have described the distribution of ChNS and its close anatomical relationship with all choroidal vessels, immune cells and RPE in the human and rodent choroid, suggesting a central role of ChNS not only in the regulation of choroidal blood flow, but also in the function of the innate immune system and of the RPE. The abnormal diameter of choroidal vessels and RPE changes observed in P1.hMR mice could be a consequence of MR-induced deregulation of the ChNS. The morphological changes in the choroidal nerves observed in P1.hMR mice could be translated to the abnormal hyperreflective perivascular structures present on OCT and ICG of patients with pachychoroid-spectrum diseases. The hypothesis that MR-mediated choroidal neuropathy could be the link between corticoids and pachychoroid, and the use of imaging markers of choroidal neuropathy in the diagnosis and treatment of choroidal diseases merits further clinical investigations.

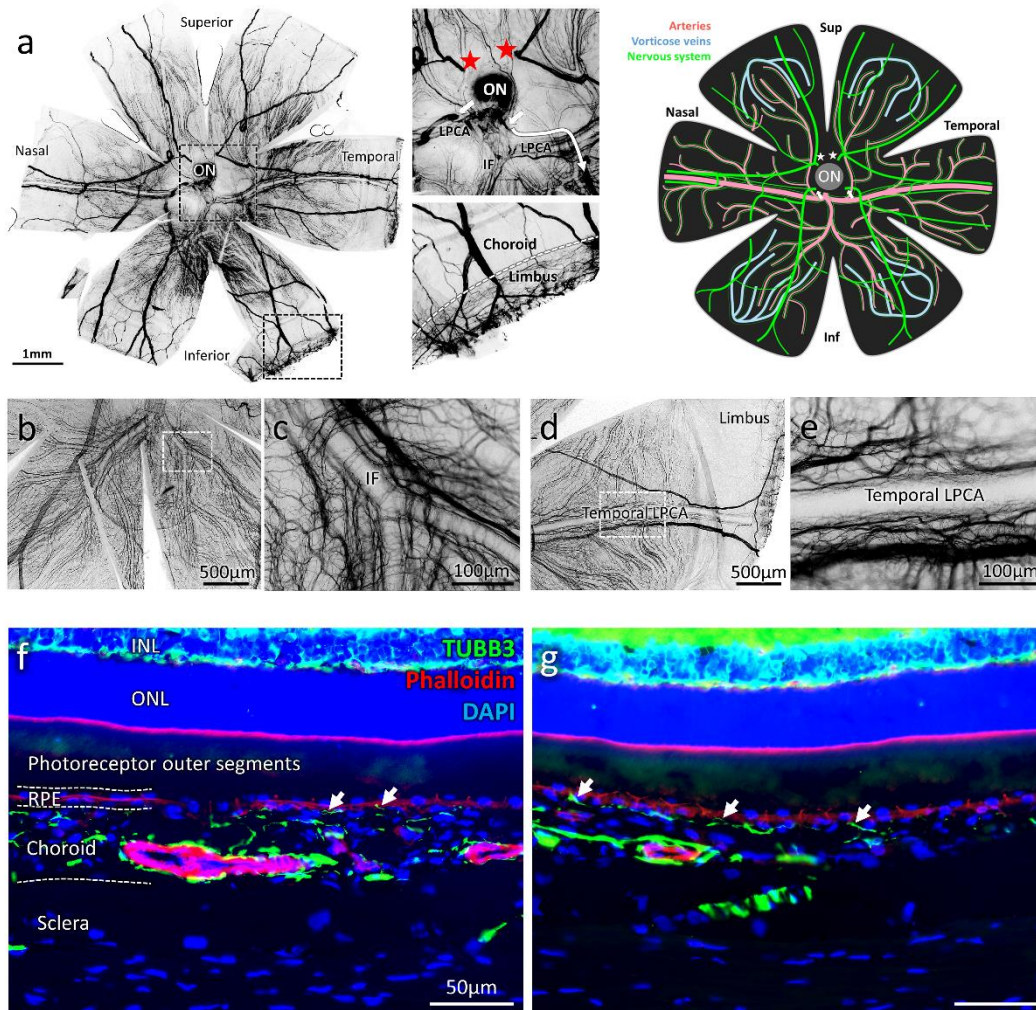

Figure 1: Visualization and general organization of the choroidal nervous system in rats. (a) Example of a rat choroid stained with TUBB3 after negative filtering using Image J, revealing the general organization of the choroidal nervous system (ChNS). The two pictures respectively represent a zoomed view of the optic nerve (ON) zone and the transition zone between the choroid and the limbus. The arrows and stars indicate large nerves entering the choroid. Two large nerves are entering in nasal and superior parts of the choroid (stars) while two others seem to enter in the nasal and temporal inferior part (arrows). The inferior temporal nerve is out of focus on the long arrow trajectory, reemerging just under the LPCA. The zoomed view of the peripheral choroid is showing that the large nerves are responsible for the limbus/corneal innervation. These large fibers are probably corresponding to the human short and long ciliary nerves. Schematic representation of the ChNS (in green) organization around the vascular system (in pink and blue). Pictures **b-e** represent the organization of the ChNS surrounding the IF and the temporal LPCA. (b-c) Architecture of the IF innervation, the fibers originating in the superior IF bifurcates progressively following the arterial bifurcations. The large nerve (coming from the nasal inferior zone around the optic nerve) is passing under the IF, making collaterals. (d-e) Architecture of the temporal LPCA innervation, the fibers are surrounding the LPCA and bifurcate progressively at arterial-arteriole bifurcations. Large nerves follow the trajectory of the LPCA toward the peripheral choroid and innervate the limbus/cornea. (f-g) TUBB3 immunostaining (in green) and phalloidin-rhodamine staining (in red) reveal the ChNS organization on rat eyes transversal sections. The nerve fibers are strongly organized around the arteries (strongly stained with the phalloidin) and numerous fibers can be observed in the choriocapillaries, juxtaposed to the RPE (white arrows). ON: Optic nerve; LPCA: Long posterior ciliary arteries; IF: Inferior branch.

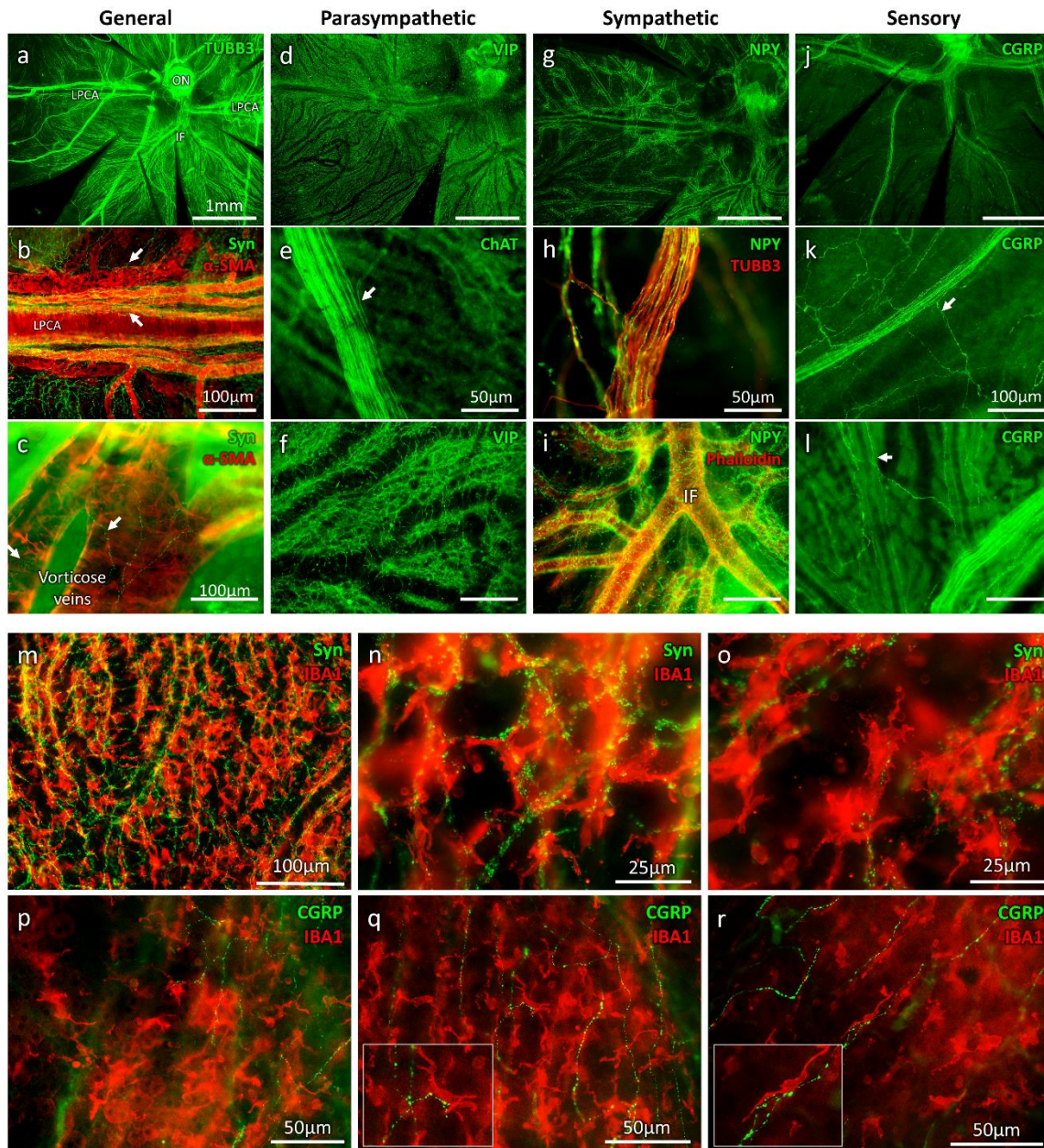

Figure 2: ChNS neurochemical profiles, vascular targets, and contact with resident macrophages. TUBB3/Synaptophysin (neuronal and synaptic marker) VIP/ChAT (parasympathetic) NPY (sympathetic), CGRP (sensory) phalloidin/ α -SMA (vascular markers) were used to visualize the neurochemical profile and targets of the choroidal innervation. (a-c) General organization of the ChNS showing important vascular targeting, both arterial and venous structure are innervated. (d-f) Parasympathetic (VIP/ChAT) component is the major component of the ChNS. Parasympathetic fibers are found in the ciliary nerves (e), forming sometimes bifurcations (arrow) which innervate the choroid. VIP positive fibers are targeting the vessels and are also highly represented in the intervascular space. (g-i) Sympathetic nervous system is the second major component of the ChNS. It is present in the ciliary nerves (h) and is almost exclusively organized around the choroidal vessels. (j-l) Sensory nervous system is the less represented component of the ChNS. It is highly present in the ciliary nerves, which form multiple bifurcations innervating the choroid. The CGRP-positive fibers are targeting the choroidal vessels but are also found in the intervascular space. (m-o) IBA1 and Synaptophysin immunostaining reveals the anatomical proximity between the choroidal macrophages and the

choroidal nervous system. Numerous immune cells are organized around the vessels, in different layers, and close to the surrounding synapses. Numerous synaptophysin-positive zones are found in contact with IBA1-positive cells. (p-r) CGRP-positive fibers are found close to immune cells, sometimes displaying apparent contacts, which suggest an interaction between the immune system and the sensory nervous system within the choroid.

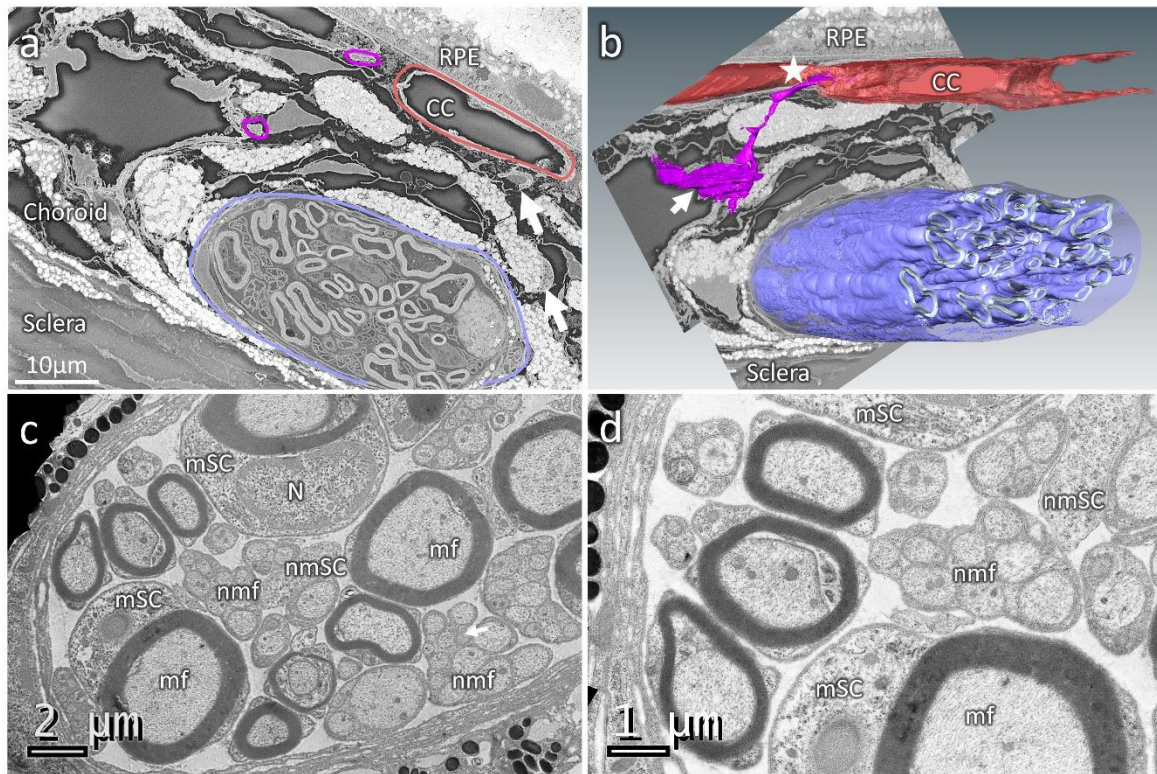

Figure 3: Ultrastructure of mouse choroidal innervation by SBF-SEM and TEM. (a) A single section of the mouse choroid from a volume acquired by SBF-SEM, showing a large choroidal nerve (purple), choroidal nerve fibers (magenta) and the choriocapillaries (CC, in red). Other small fibers are visible (arrows) as well as pigments from melanocytes (white) and large vessels (dark). (b) 3D reconstruction of the SBF-SEM volume presented in A, with the myelin of the large nerve (purple), the choroidal nerve fiber (magenta) and the choriocapillaries (red) segmented. The reconstruction reveals the ultrastructural organization of the choroidal innervation, with a clear innervation of large vessels (arrow) and CC/RPE (star). (c-d) Transmission electron microscopy (TEM) analysis of a large choroidal nerve after osmium contrasting. The large nerve is composed by large, myelinated fibers (mf) nearby myelinating Schwann cells (mSC) and group of non-myelinated fibers (nmf) where non-myelinating Schwann cells (nmSC) are visible. N: myelinated Schwann cell nucleus.

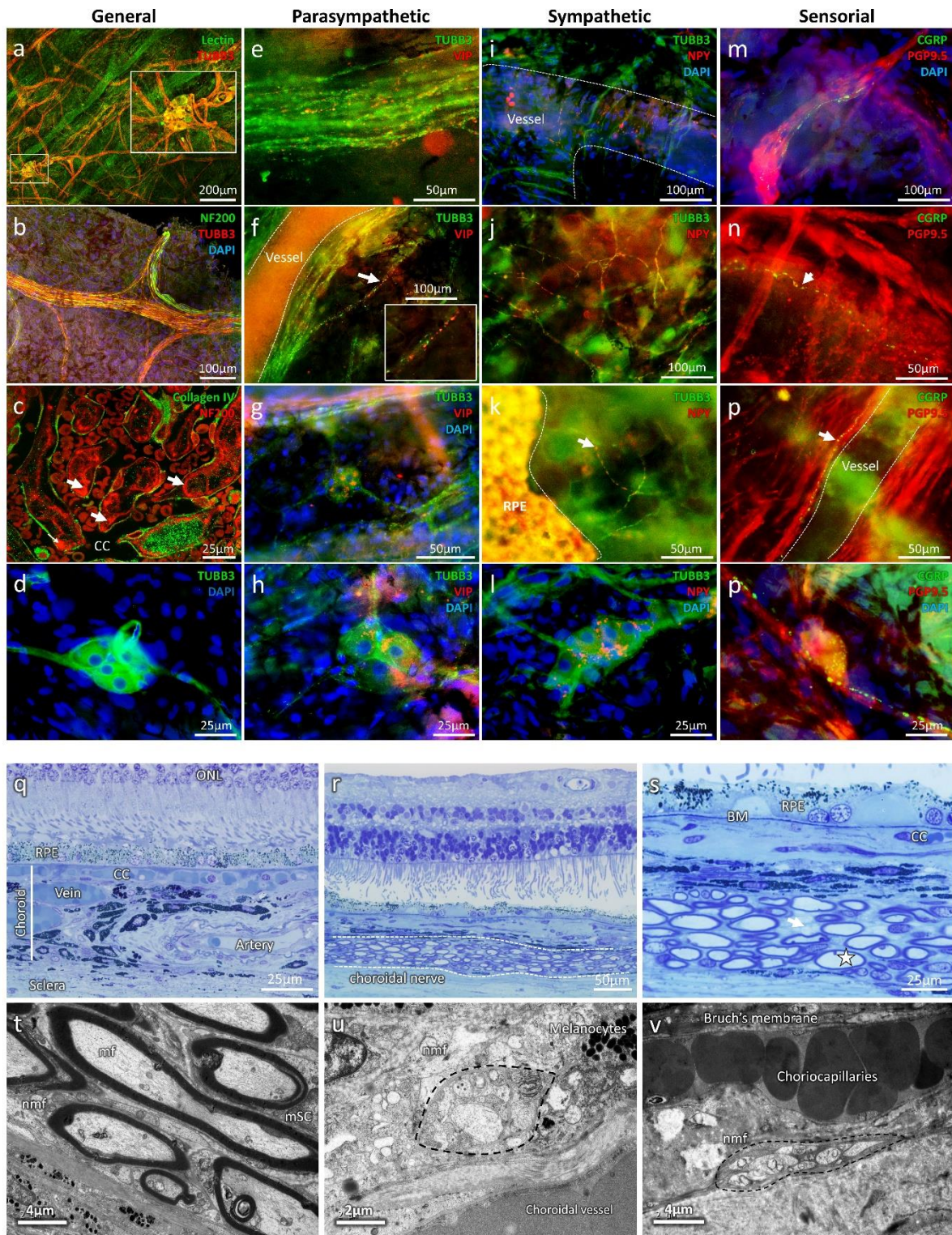

Figure 4: immunohistochemical and ultrastructural analysis of the human choroidal nervous system. (a) General organization of the human choroidal nervous system (TUBB3) and its proximity with the choroidal vessels (Lectin), iChNS are clearly noticeable. (b) large choroidal nerve corresponding to human ciliary nerve. (c) NF200 is found in the inter-capillary space (white arrows), showing innervation of the choriocapillaries (CC) (Collagen IV). (d) TUBB3 staining allows the visualization of IChNS and their neurites. (e-h) Parasympathetic fibers and VIP-positive IChNS (g-h) are present in the human choroid, both in large nerve (e) and around choroidal vessels (f). (i-l) Sympathetic fibers are numerous in the human choroid, both around large vessels (i) but also at the level of the CC, just under the RPE (k). Some IChNS were also found positive for NPY (l). (m-p) Sensory fibers are rare and are noticeable in

large nerve fibers (**m**) and around choroidal vessels (**n-o**). Few IChNS carry CGRP-vesicles, indicating sensory properties (**p**). (**q-s**) Transversal Semithin sections of healthy aged human eye. Large choroidal nerves are easily noticeable (**r-s**) with myelinated (**s**, white star) and unmyelinated fibers (**s**, white arrow). (**t-u**) TEM observation of transversal section of human choroid. (**t**) Large choroidal nerve containing myelinated fibers (mf) and their myelinating Schwann cell (mSC) as well as non-myelinated fibers (nmf). (**u**) Non-myelinated choroidal fibers nearby a choroidal vessel. (**v**) Non-myelinated choroidal fibers contacting the choriocapillaries.

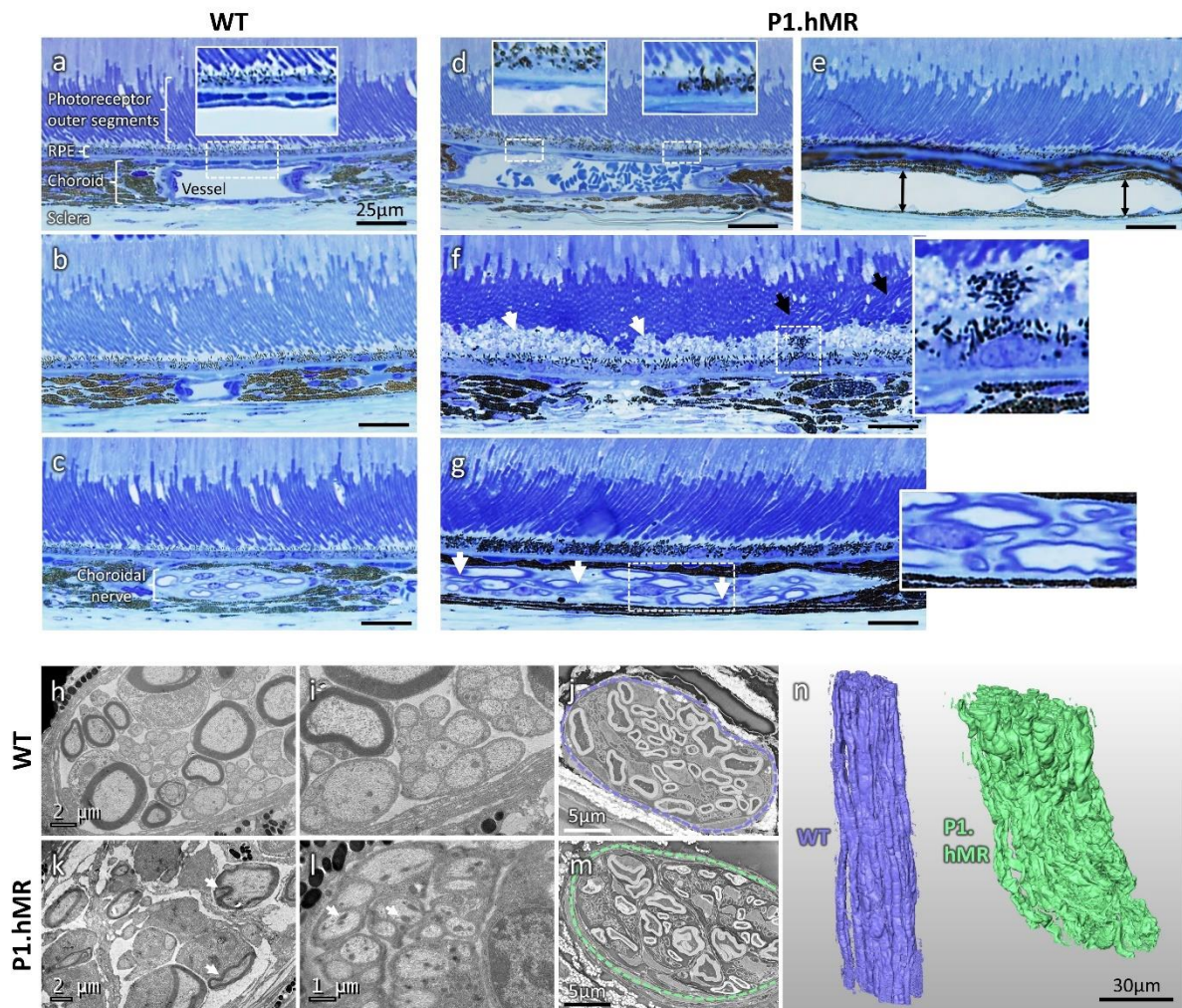

Figure 5: Semithin and ultrastructural analysis of P1.hMR and WT littermate mice choroid and choroidal nerves. (a-c) Semithin transversal eye section of WT littermate mice. The photoreceptor outer segments are aligned and the choriocapillaries are clearly noticeable between large choroidal artery and RPE (a). RPE pigments are concentrated and well spread toward the apical pole of the cells (a inset and b). Choroidal nerve displays healthy structure with normal myelin organization (c). (d-g) Semithin transversal eye section of transgenic P1.hMR mice where several features of pachychoroid are observed. Dilated vessels in direct contact with Bruch membrane and effacement of the overlying choriocapillaries (“pachyvessel”) (d, left inset) associated with irregular pigment distribution in the RPE (d, right inset). Dilated veins (e, black double arrows), with focal area of elongated undigested photoreceptor outer segments (f, black arrows) and subretinal deposits associated with abnormal RPE/photoreceptor outer segment interface (f, white arrows). These are accompanied by irregular pigment distribution in the RPE and subretinal migration of RPE cells (f, inset). These features resemble pachychoroid epitheliopathy described in humans. In P1.hMR, enlarged nerves with irregular myelin shedding (white arrows) and disorganization were observed (g). These neural abnormalities were more

obvious in electron microscopy observations. TEM of WT littermate (**h-i**) and transgenic P1.hMR mice (**k-l**) choroidal nerves. Transgenic mice display signs of neuropathy, including myelin abnormalities (**k**, white arrows), increased number of large mitochondria (**l**, white arrows) and loss of organization and vacuolization of the nerve. SBF-SEM sections of a choroidal nerve in a WT littermate (**j**, purple area) or in a transgenic mouse (**m**, green area), and the corresponding 3D segmentation of the myelin (**n**). Myelin abnormalities in transgenic animals are clearly apparent, including large variation of the G-ratio.

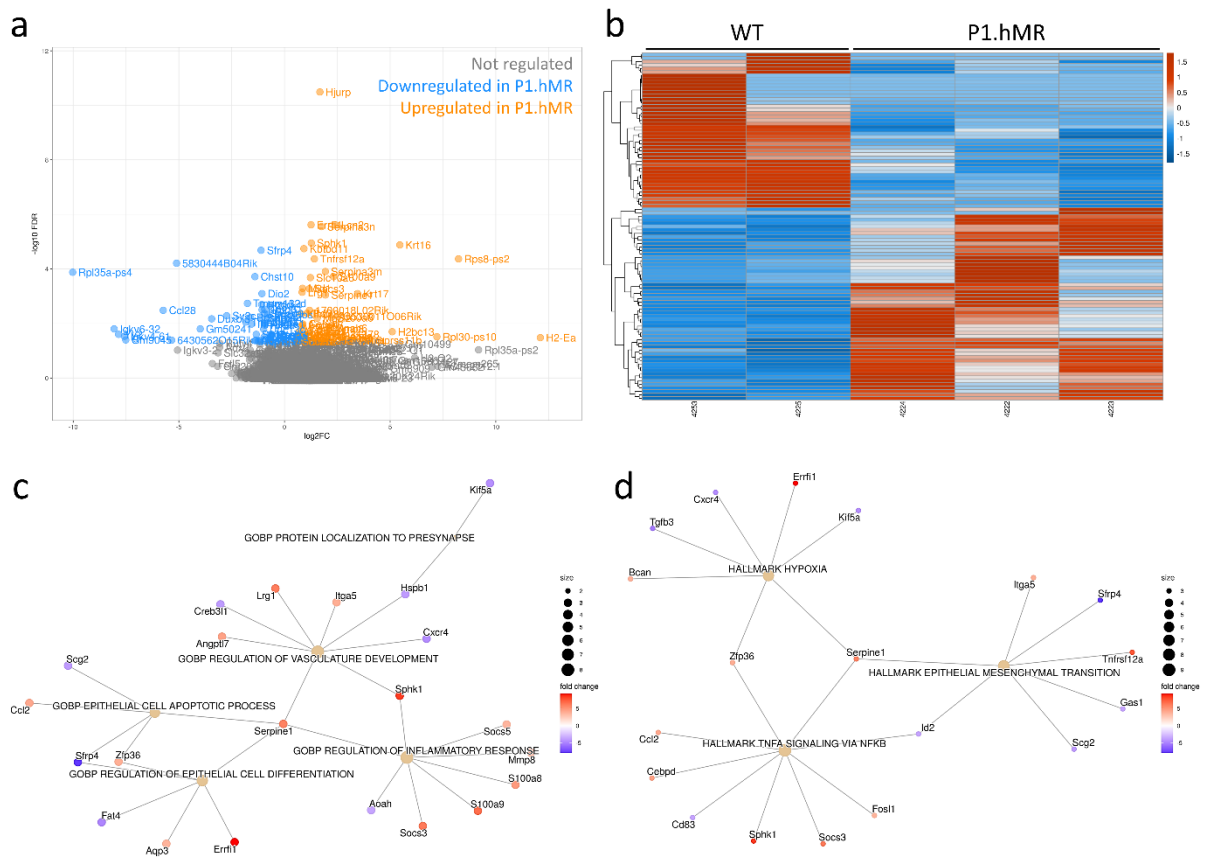

Figure 6: Differential transcriptomic analysis and gene concept network for differentially expressed genes in P1.hMR mice versus WT mice. Volcano-plot (**a**) and heat map (**b**) display 45 significantly downregulated and 56 upregulated genes in P1.hMR mice compared to their age/sex-matched WT littermates. (**c**) Significantly regulated pathways in Gene Ontology gene sets (C5:GO) enrichment analysis. (**d**) Significantly regulated pathways in hallmark gene sets (H).

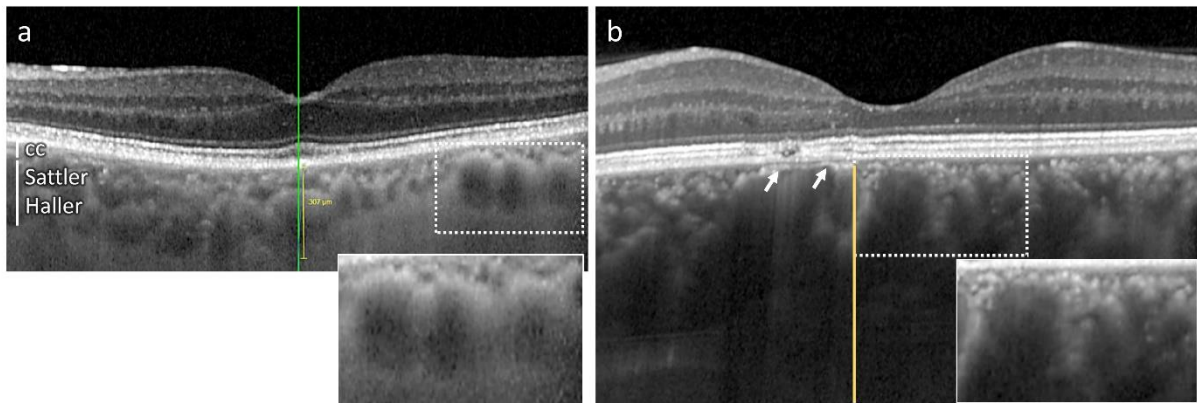

Figure 7: Foveal SD-OCT in healthy and CSCR conditions. (a) Foveal SD-OCT of a healthy retina, showing a thickened choroid with dilated choroidal vessels. In the enlarged quadrant, vessels are visualized as round hyporeflective structures with a homogenous hyperreflective border, more pronounced towards the RPE. The choriocapillaris remains visible despite choroidal enlargement. (b) In this chronic resolving CSCR, pachychoroid is observed, as reported on SD-OCT of the left eye. An enlarged choroidal vessel in the perifoveal zone is visualized underneath the RPE and prevents correct visualization of the choriocapillaris (white arrows), associated with discrete RPE elevation and outer retina displacement. In the enlarged quadrant, several hyperreflective dots are observed, both surrounding large choroidal vessels and within the choriocapillary space, with a granular irregular appearance.

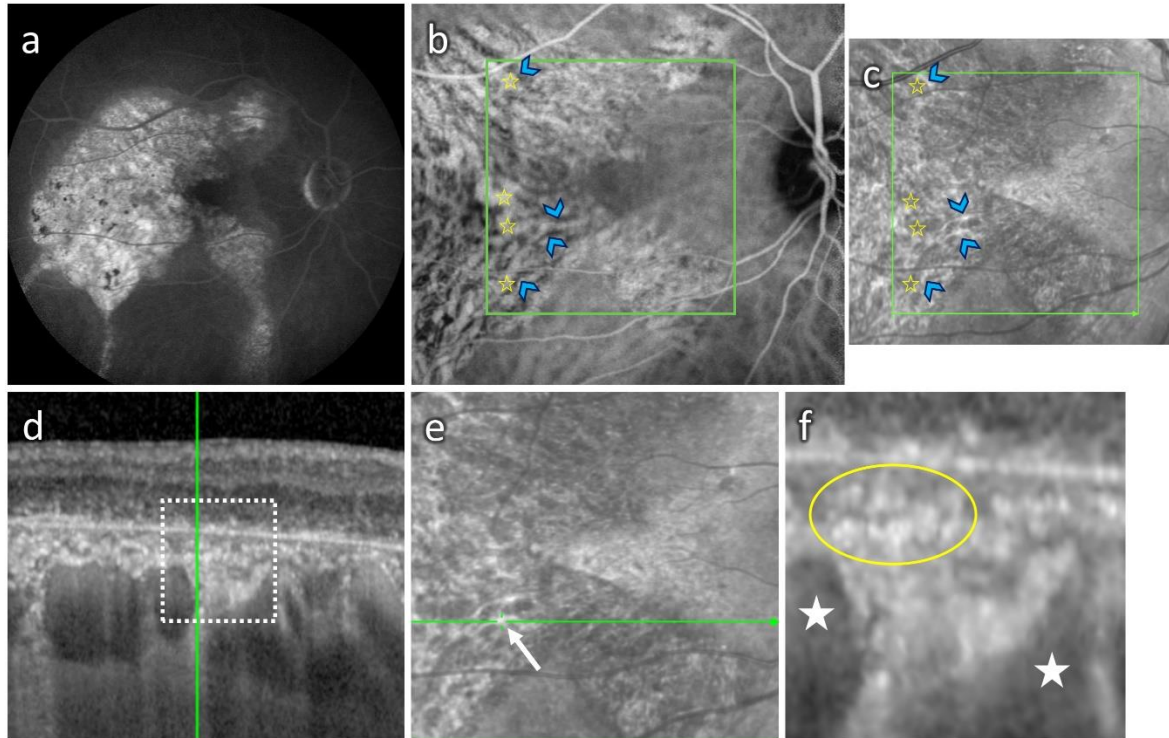

Figure 8: Clinical features on multimodal imaging of a 55-year-old man with chronic CSCR and widespread pigment epitheliopathy. The RPE atrophy is highlighted by the extensive window defect shown on early phase fluorescein angiography (**a**), which allowed a more detailed visualization of choroidal vasculature in the early-phase IGC cliche at 1 min (**b**), showing the dye in the intravascular space. On infrared en-face imaging (**c**), choroidal vessels were visualized as dark areas (yellow star). Adjacent to choroidal vasculature dark reflectance, white linear structures with increased IR reflectance were observed (blue arrowhead). These were hypofluorescent on ICG (**b**, corresponding yellow stars and arrowheads). (**d**) SD-OCT EDI scan showing photoreceptor disorganization and RPE loss, pachychoroid and enlarged choroidal vessels. The green vertical line shows that the B-scan is placed over the white linear structure in the en-face IR image (**e**, white arrow). The corresponding location on SD-OCT (**f**, enlarged image) shows a hyperreflective area (yellow circle) very close to enlarged choroidal vessels (white star), underneath the choriocapillaris.

References

1. Akkaya S (2018) Spectrum of pachychoroid diseases. *Int Ophthalmol* 38:2239–2246. doi: 10.1007/s10792-017-0666-4
2. Al Nimer F, Elliott C, Bergman J, Khademi M, Dring AM, Aeinehband S, Bergenheim T, Romme Christensen J, Sellebjerg F, Svenningsson A, Linington C, Olsson T, Piehl F (2016) Lipocalin-2 is increased in progressive multiple sclerosis and inhibits remyelination. *Neurol - Neuroimmunol Neuroinflammation* 3:e191. doi: 10.1212/NXI.0000000000000191
3. Ammar DA, Hughes BA, Thompson DA (1998) Neuropeptide Y and the Retinal Pigment Epithelium: Receptor Subtypes, Signaling, and Bioelectrical Responses. 39
4. Baek J, Lee JH, Jung BJ, Kook L, Lee WK (2018) Morphologic features of large choroidal vessel layer: age-related macular degeneration, polypoidal choroidal vasculopathy, and central serous chorioretinopathy. *Graefes Arch Clin Exp Ophthalmol* 256:2309–2317. doi: 10.1007/s00417-018-4143-1
5. Behar-Cohen F, Zhao M (2021) Mineralocorticoid pathway in retinal health and diseases. *Br J Pharmacol*. doi: 10.1111/bph.15770
6. Belmonte C, Acosta MC, Merayo-Llodes J, Gallar J (2015) What Causes Eye Pain? *Curr Ophthalmol Rep* 3:111–121. doi: 10.1007/s40135-015-0073-9
7. Bernasconi P, Messmer E, Bernasconi A, Thölen A (1998) Assessment of the sympatho-vagal interaction in central serous chorioretinopathy measured by power spectral analysis of heart rate variability. *Graefes Arch Clin Exp Ophthalmol Albrecht Von Graefes Arch Klin Exp Ophthalmol* 236:571–576. doi: 10.1007/s004170050123
8. Bill A, Linder J (1976) Sympathetic Control of Cerebral Blood Flow in Acute Arterial Hypertension. *Acta Physiol Scand* 96:114–121. doi: 10.1111/j.1748-1716.1976.tb10176.x
9. Borooh S, Sim PY, Phatak S, Moraes G, Wu CY, Cheung CMG, Pal B, Bujarborua D (2020) Pachychoroid spectrum disease. *Acta Ophthalmol (Copenh)*. doi: 10.1111/aos.14683
10. Bousquet E, Provost J, Zola M, Spaide RF, Mehanna C, Behar-Cohen F (2021) Mid-Phase Hyperfluorescent Plaques Seen on Indocyanine Green Angiography in Patients with Central Serous Chorioretinopathy. *J Clin Med* 10:4525. doi: 10.3390/jcm10194525
11. Bousquet E, Zhao M, Thillaye-Goldenberg B, Lorena V, Castaneda B, Naud MC, Bergin C, Besson-Lescure B, Behar-Cohen F, de Kozak Y (2015) Choroidal Mast Cells in Retinal Pathology. *Am J Pathol* 185:2083–2095. doi: 10.1016/j.ajpath.2015.04.002
12. Bouzas EA, Karadimas P, Pournaras CJ (2002) Central serous chorioretinopathy and glucocorticoids. *Surv Ophthalmol* 47:431–448. doi: 10.1016/s0039-6257(02)00338-7
13. Brogan MD, Behrend EN, Kemppainen RJ (2001) Regulation of *Dexas1* Expression by Endogenous Steroids. *Neuroendocrinology* 74:244–250. doi: 10.1159/000054691

14. Buonafine M, Martinez-Martinez E, Jaisser F (2018) More than a simple biomarker: the role of NGAL in cardiovascular and renal diseases. *Clin Sci Lond Engl* 1979 132:909–923. doi: 10.1042/CS20171592
15. Canonica J, Mehanna C, Bonnard B, Jonet L, Gelize E, Jais J-P, Jaisser F, Zhao M, Behar-Cohen F (2019) Effect of acute and chronic aldosterone exposure on the retinal pigment epithelium-choroid complex in rodents. *Exp Eye Res* 187:107747. doi: 10.1016/j.exer.2019.107747
16. Canonica J, Zhao M, Favez T, Gelizé E, Jonet L, Kowalczyk L, Guegan J, Le Menuet D, Viengchareun S, Lombès M, Pussard E, Arsenijevic Y, Behar-Cohen F (2021) Pathogenic Effects of Mineralocorticoid Pathway Activation in Retinal Pigment Epithelium. *Int J Mol Sci* 22:9618. doi: 10.3390/ijms22179618
17. Chernov AV, Dolkas J, Hoang K, Angert M, Srikrishna G, Vogl T, Baranovskaya S, Strongin AY, Shubayev VI (2015) The Calcium-binding Proteins S100A8 and S100A9 Initiate the Early Inflammatory Program in Injured Peripheral Nerves. *J Biol Chem* 290:11771–11784. doi: 10.1074/jbc.M114.622316
18. Cheung CMG, Lee WK, Koizumi H, Dansingani K, Lai TYY, Freund KB (2018) Pachychoroid disease. *Eye Lond Engl*. doi: 10.1038/s41433-018-0158-4
19. Cheung CMG, Lee WK, Koizumi H, Dansingani K, Lai TYY, Freund KB (2019) Pachychoroid disease. *Eye Lond Engl* 33:14–33. doi: 10.1038/s41433-018-0158-4
20. Chhablani J, Behar-Cohen F, Central Serous Chorioretinopathy International Group (2021) Validation of central serous chorioretinopathy multimodal imaging-based classification system. *Graefes Arch Clin Exp Ophthalmol Albrecht Von Graefes Arch Klin Exp Ophthalmol*. doi: 10.1007/s00417-021-05452-1
21. Chhablani J, Cohen FB, Central Serous Chorioretinopathy International Group (2020) Multimodal Imaging-Based Central Serous Chorioretinopathy Classification. *Ophthalmol Retina* 4:1043–1046. doi: 10.1016/j.oret.2020.07.026
22. Chu C, Artis D, Chiu IM (2020) Neuro-immune Interactions in the Tissues. *Immunity* 52:464–474. doi: 10.1016/j.immuni.2020.02.017
23. Cusani M (2004) Central serous chorioretinopathy and glucocorticoids. *Surv Ophthalmol* 49:128–129; author reply 129. doi: 10.1016/j.survophthal.2003.10.002
24. Daruich A, Matet A, Dirani A, Bousquet E, Zhao M, Farman N, Jaisser F, Behar-Cohen F (2015) Central serous chorioretinopathy: Recent findings and new physiopathology hypothesis. *Prog Retin Eye Res* 48:82–118. doi: 10.1016/j.preteyeres.2015.05.003
25. Daruich A, Matet A, Moulin A, Kowalczyk L, Nicolas M, Sellam A, Rothschild P-R, Omri S, Gélizé E, Jonet L, Delaunay K, De Kozak Y, Berdugo M, Zhao M, Crisanti P, Behar-Cohen F (2018) Mechanisms of macular edema: Beyond the surface. *Prog Retin Eye Res* 63:20–68. doi: 10.1016/j.preteyeres.2017.10.006
26. Davies JI, Witham MD, Struthers AD (2005) Autonomic effects of spironolactone and MR blockers in heart failure. *Heart Fail Rev* 10:63–69. doi: 10.1007/s10741-005-2350-4
27. De Hoz R (2008) Substance P and calcitonin gene-related peptide intrinsic choroidal neurons in human choroidal whole-mounts. *Histol Histopathol* 1249–1258. doi: 10.14670/HH-23.1249

28. Duan J, Zhang Y, Zhang M (2021) Efficacy and safety of the mineralocorticoid receptor antagonist treatment for central serous chorioretinopathy: a systematic review and meta-analysis. *Eye Lond Engl* 35:1102–1110. doi: 10.1038/s41433-020-01338-4
29. Edgar R (2002) Gene Expression Omnibus: NCBI gene expression and hybridization array data repository. *Nucleic Acids Res* 30:207–210. doi: 10.1093/nar/30.1.207
30. Ersoz MG, Arf S, Hocaoglu M, Sayman Muslubas I, Karacorlu M (2018) INDOCYANINE GREEN ANGIOGRAPHY OF PACHYCHOROID PIGMENT EPITHELIOPATHY. *Retina Phila Pa* 38:1668–1674. doi: 10.1097/IAE.0000000000001773
31. Fan Y, Huang Z, Long C, Ning J, Zhang H, Kuang X, Zhang Q, Shen H (2018) ID2 protects retinal pigment epithelium cells from oxidative damage through p-ERK1/2/ID2/NRF2. *Arch Biochem Biophys* 650:1–13. doi: 10.1016/j.abb.2018.05.008
32. Fliigel C, Tamm ER, Mayer B (1994) Species Differences in Choroidal Vasodilative Innervation: Evidence for Specific Intrinsic Nitrgergic and VIP-Positive Neurons in the Human Eye. *Invest Ophthalmol* 35
33. Forrester JV, Dick AD, McMenamin PG, Roberts F, Pearlman E (2016) Anatomy of the eye and orbit. In: *The Eye*. Elsevier, pp 1-102.e2
34. Gallice M, Daruich A, Matet A, Mouvet V, Dirani A, Evequoz G, Geiser M, Behar Cohen F, Chiquet C (2021) Effect of eplerenone on choroidal blood flow changes during isometric exercise in patients with chronic central serous chorioretinopathy. *Acta Ophthalmol (Copenh)*. doi: 10.1111/aos.14809
35. Ghosh S, Stepicheva N, Yazdankhah M, Shang P, Watson AM, Hose S, Liu H, Weiss J, Zigler JS, Valapala M, Watkins SC, Sinha D (2020) The role of lipocalin-2 in age-related macular degeneration (AMD). *Cell Mol Life Sci* 77:835–851. doi: 10.1007/s00018-019-03423-8
36. Grübler MR, Kienreich K, Gaksch M, Verheyen N, Hartaigh BÓ, Fahrleitner-Pammer A, März W, Schmid J, Oberreither E-M, Wetzel J, Catena C, Sechi LA, Pieske B, Tomaschitz A, Pilz S (2016) Aldosterone-to-Renin Ratio Is Associated With Reduced 24-Hour Heart Rate Variability and QTc Prolongation in Hypertensive Patients. *Medicine (Baltimore)* 95:e2794. doi: 10.1097/MD.0000000000002794
37. Gupta U, Ghosh S, Wallace CT, Shang P, Xin Y, Nair AP, Yazdankhah M, Strizhakova A, Ross MA, Liu H, Hose S, Stepicheva NA, Chowdhury O, Nemani M, Maddipatla V, Grebe R, Das M, Lathrop KL, Sahel J-A, Zigler JS, Qian J, Ghosh A, Sergeev Y, Handa JT, St. Croix CM, Sinha D (2023) Increased LCN2 (lipocalin 2) in the RPE decreases autophagy and activates inflammasome-ferroptosis processes in a mouse model of dry AMD. *Autophagy* 19:92–111. doi: 10.1080/15548627.2022.2062887
38. Hayashi K, Hasegawa Y, Tokoro T (1986) Indocyanine green angiography of central serous chorioretinopathy. *Int Ophthalmol* 9:37–41. doi: 10.1007/BF00225936
39. Hollborn M, Ulbricht E, Reichenbach A, Wiedemann P, Bringmann A, Kohen L (2012) Transcriptional regulation of aquaporin-3 in human retinal pigment epithelial cells. *Mol Biol Rep* 39:7949–7956. doi: 10.1007/s11033-012-1640-x
40. Hosoda Y, Yoshikawa M, Miyake M, Tabara Y, Ahn J, Woo SJ, Honda S, Sakurada Y, Shiragami C, Nakanishi H, Oishi A, Ooto S, Miki A, Nagahama Study Group, Iida T, Iijima H, Nakamura M, Khor

- CC, Wong TY, Song K, Park KH, Yamada R, Matsuda F, Tsujikawa A, Yamashiro K (2018) CFH and VIPR2 as susceptibility loci in choroidal thickness and pachychoroid disease central serous chorioretinopathy. *Proc Natl Acad Sci U S A* 115:6261–6266. doi: 10.1073/pnas.1802212115
41. Ito J, Minemura T, Wälchli S, Niimi T, Fujihara Y, Kuroda S, Takimoto K, Maturana AD (2021) Id2 Represses Aldosterone-Stimulated Cardiac T-Type Calcium Channels Expression. *Int J Mol Sci* 22:3561. doi: 10.3390/ijms22073561
 42. Jaisser F, Farman N (2016) Emerging Roles of the Mineralocorticoid Receptor in Pathology: Toward New Paradigms in Clinical Pharmacology. *Pharmacol Rev* 68:49–75. doi: 10.1124/pr.115.011106
 43. Khan RS, Baumann B, Dine K, Song Y, Dunaief JL, Kim SF, Shindler KS (2019) Dexras1 Deletion and Iron Chelation Promote Neuroprotection in Experimental Optic Neuritis. *Sci Rep* 9:11664. doi: 10.1038/s41598-019-48087-3
 44. Kiel JW (1999) Modulation of Choroidal Autoregulation in the Rabbit. *Exp Eye Res* 69:413–429. doi: 10.1006/exer.1999.0717
 45. Koh SW, Yue BY, Edwards RB, Newkirk C, Resau JH (1995) Evidence of a functional VIP receptor in cultured human retinal pigment epithelium. *Curr Eye Res* 14:1009–1014. doi: 10.3109/02713689508998522
 46. Kwon T-H, Nielsen J, Masilamani S, Hager H, Knepper MA, Frøkiær J, Nielsen S (2002) Regulation of collecting duct AQP3 expression: response to mineralocorticoid. *Am J Physiol-Ren Physiol* 283:F1403–F1421. doi: 10.1152/ajprenal.00059.2002
 47. Le Menuet D, Isnard R, Bichara M, Viengchareun S, Muffat-Joly M, Walker F, Zennaro MC, Lombès M (2001) Alteration of cardiac and renal functions in transgenic mice overexpressing human mineralocorticoid receptor. *J Biol Chem* 276:38911–38920. doi: 10.1074/jbc.M103984200
 48. Le Menuet D, Viengchareun S, Muffat-Joly M, Zennaro M-C, Lombès M (2004) Expression and function of the human mineralocorticoid receptor: lessons from transgenic mouse models. *Mol Cell Endocrinol* 217:127–136. doi: 10.1016/j.mce.2003.10.045
 49. Löfman I, Szummer K, Olsson H, Carrero J-J, Lund LH, Jernberg T (2018) Association Between Mineralocorticoid Receptor Antagonist Use and Outcome in Myocardial Infarction Patients With Heart Failure. *J Am Heart Assoc* 7. doi: 10.1161/JAHA.118.009359
 50. Majima M, Ito Y, Hosono K, Amano H (2019) CGRP/CGRP Receptor Antibodies: Potential Adverse Effects Due to Blockade of Neovascularization? *Trends Pharmacol Sci* 40:11–21. doi: 10.1016/j.tips.2018.11.003
 51. Martínez-Martínez E, Buonafine M, Boukhalfa I, Ibarrola J, Fernández-Celis A, Kolkhof P, Rossignol P, Girerd N, Mulder P, López-Andrés N, Ouvrard-Pascaud A, Jaisser F (2017) Aldosterone Target NGAL (Neutrophil Gelatinase-Associated Lipocalin) Is Involved in Cardiac Remodeling After Myocardial Infarction Through NFκB Pathway. *Hypertension* 70:1148–1156. doi: 10.1161/HYPERTENSIONAHA.117.09791
 52. Matet A, Daruich A, Zola M, Behar-Cohen F (2017) RISK FACTORS FOR RECURRENCES OF CENTRAL SEROUS CHORIORETINOPATHY. *Retina Phila Pa*. doi: 10.1097/IAE.0000000000001729

53. May CA, Neuhuber W, Lu'tjen-Drecoll E (2004) Immunohistochemical Classification and Functional Morphology of Human Choroidal Ganglion Cells. *Investig Ophthalmology Vis Sci* 45:361. doi: 10.1167/iovs.03-0624
54. Mrejen S, Balaratnasingam C, Kaden TR, Bottini A, Dansingani K, Bhavsar KV, Yannuzzi NA, Patel S, Chen KC, Yu S, Stoffels G, Spaide RF, Freund KB, Yannuzzi LA (2019) Long-term Visual Outcomes and Causes of Vision Loss in Chronic Central Serous Chorioretinopathy. *Ophthalmology* 126:576–588. doi: 10.1016/j.ophtha.2018.12.048
55. Nayak D, Huo Y, Kwang WXT, Pushparaj PN, Kumar SD, Ling E-A, Dheen ST (2010) Sphingosine kinase 1 regulates the expression of proinflammatory cytokines and nitric oxide in activated microglia. *Neuroscience* 166:132–144. doi: 10.1016/j.neuroscience.2009.12.020
56. Nicholson BP, Atchison E, Idris AA, Bakri SJ (2018) Central serous chorioretinopathy and glucocorticoids: an update on evidence for association. *Surv Ophthalmol* 63:1–8. doi: 10.1016/j.survophthal.2017.06.008
57. Nickla DL, Wallman J (2010) The multifunctional choroid. *Prog Retin Eye Res* 29:144–168. doi: 10.1016/j.preteyeres.2009.12.002
58. Ouvrard-Pascaud A, Sainte-Marie Y, Bénitah J-P, Perrier R, Soukaseum C, Nguyen Dinh Cat A, Royer A, Le Quang K, Charpentier F, Demolombe S, Mechta-Grigoriou F, Beggah AT, Maison-Blanche P, Oblin M-E, Delcayre C, Fishman GI, Farman N, Escoubet B, Jaisser F (2005) Conditional mineralocorticoid receptor expression in the heart leads to life-threatening arrhythmias. *Circulation* 111:3025–3033. doi: 10.1161/CIRCULATIONAHA.104.503706
59. Pang CE, Freund KB (2015) Pachychoroid neovascularopathy. *Retina Phila Pa* 35:1–9. doi: 10.1097/IAE.0000000000000331
60. Parver LM, Auker C, Carpenter DO (1980) Choroidal Blood Flow As a Heat Dissipating Mechanism in the Macula. *Am J Ophthalmol* 89:641–646. doi: 10.1016/0002-9394(80)90280-9
61. Ramírez JM, Triviño A, De Hoz R, Ramírez AI, Salazar JJ, García-Sánchez J (1999) Immunohistochemical study of rabbit choroidal innervation. *Vision Res* 39:1249–1262. doi: 10.1016/S0042-6989(98)00255-7
62. Reiner A, Fitzgerald MEC, Del Mar N, Li C (2018) Neural control of choroidal blood flow. *Prog Retin Eye Res* 64:96–130. doi: 10.1016/j.preteyeres.2017.12.001
63. Røsjø H, Stridsberg M, Florholmen G, Stensløkken K-O, Ottesen AH, Sjaastad I, Husberg C, Dahl MB, Øie E, Louch WE, Omland T, Christensen G (2012) Secretogranin II; a Protein Increased in the Myocardium and Circulation in Heart Failure with Cardioprotective Properties. *PLoS ONE* 7:e37401. doi: 10.1371/journal.pone.0037401
64. Schecterson LC, Pazevic AA, Yang R, Matulef K, Gordon SE (2020) TRPV1, TRPA1, and TRPM8 are expressed in axon terminals in the cornea: TRPV1 axons contain CGRP and secretogranin II; TRPA1 axons contain secretogranin 3. *Mol Vis*
65. Shah SH, Schiapparelli LM, Ma Y, Yokota S, Atkins M, Xia X, Cameron EG, Huang T, Saturday S, Sun CB, Knasel C, Blackshaw S, Yates JR, Cline HT, Goldberg JL (2022) Quantitative transportomics identifies Kif5a as a major regulator of neurodegeneration. *eLife* 11:e68148. doi: 10.7554/eLife.68148

66. Spaide RF, Gemmy Cheung CM, Matsumoto H, Kishi S, Boon CJF, van Dijk EHC, Mauget-Faysse M, Behar-Cohen F, Hartnett ME, Sivaprasad S, Iida T, Brown DM, Chhablani J, Maloca PM (2021) Venous overload choroidopathy: A hypothetical framework for central serous chorioretinopathy and allied disorders. *Prog Retin Eye Res* 100973. doi: 10.1016/j.preteyeres.2021.100973
67. Stanic J, Carta M, Eberini I, Pelucchi S, Marcello E, Genazzani AA, Racca C, Mülle C, Di Luca M, Gardoni F (2015) Rabphilin 3A retains NMDA receptors at synaptic sites through interaction with GluN2A/PSD-95 complex. *Nat Commun* 6:10181. doi: 10.1038/ncomms10181
68. Stone RA, McGlenn AM (1988) Calcitonin Gene-Related Peptide Immunoreactive Nerves in Human and Rhesus Monkey Eyes. *Invest Ophthalmol* 29
69. Su D, Cheng Y, Li S, Dai D, Zhang W, Lv M (2017) Sphk1 mediates neuroinflammation and neuronal injury via TRAF2/NF- κ B pathways in activated microglia in cerebral ischemia reperfusion. *J Neuroimmunol* 305:35–41. doi: 10.1016/j.jneuroim.2017.01.015
70. Takeshima K, Tanaka K, Mori R, Wakatsuki Y, Onoe H, Sakakibara T, Kitagawa Y, Nakashizuka H, Tsuchiya N (2020) Central serous chorioretinopathy and heart rate variability analysis with a smartphone application. *Sci Rep* 10:14949. doi: 10.1038/s41598-020-71938-3
71. Tan MGK, Lee C, Lee JH, Francis PT, Williams RJ, Ramírez MJ, Chen CP, Wong PT-H, Lai MKP (2014) Decreased rabphilin 3A immunoreactivity in Alzheimer's disease is associated with A β burden. *Neurochem Int* 64:29–36. doi: 10.1016/j.neuint.2013.10.013
72. Tarjus A, Martínez-Martínez E, Amador C, Latouche C, El Moghrabi S, Berger T, Mak TW, Fay R, Farman N, Rossignol P, Zannad F, López-Andrés N, Jaisser F (2015) Neutrophil Gelatinase-Associated Lipocalin, a Novel Mineralocorticoid Biotarget, Mediates Vascular Profibrotic Effects of Mineralocorticoids. *Hypertens Dallas Tex* 1979 66:158–166. doi: 10.1161/HYPERTENSIONAHA.115.05431
73. Triviño A, De Hoz R, Salazar J, Ramírez A, Rojas B, Ramírez J (2002) Distribution and organization of the nerve fiber and ganglion cells of the human choroid. *Anat Embryol (Berl)* 205:417–430. doi: 10.1007/s00429-002-0257-6
74. Voigt AP, Mulfaul K, Mullin NK, Flamme-Wiese MJ, Giacalone JC, Stone EM, Tucker BA, Scheetz TE, Mullins RF (2019) Single-cell transcriptomics of the human retinal pigment epithelium and choroid in health and macular degeneration. *Proc Natl Acad Sci U S A* 116:24100–24107. doi: 10.1073/pnas.1914143116
75. Wallman J, Wildsoet C, Xu A, Gottlieb MD, Nickla DL, Marran L, Krebs W, Christensen AM (1995) Moving the retina: Choroidal modulation of refractive state. *Vision Res* 35:37–50. doi: 10.1016/0042-6989(94)E0049-Q
76. Warrow DJ, Hoang QV, Freund KB (2013) Pachychoroid pigment epitheliopathy. *Retina Phila Pa* 33:1659–1672. doi: 10.1097/IAE.0b013e3182953df4
77. Whitworth JA, Mangos GJ, Kelly JJ (2000) Cushing, cortisol, and cardiovascular disease. *Hypertens Dallas Tex* 1979 36:912–916. doi: 10.1161/01.hyp.36.5.912
78. Wilkinson-Berka JL, Behar-Cohen F (2020) Angiotensin II and aldosterone: Co-conspirators in ocular physiology and disease. *Exp Eye Res* 108005. doi: 10.1016/j.exer.2020.108005

79. Wilkinson-Berka JL, Tan G, Jaworski K, Miller AG (2009) Identification of a retinal aldosterone system and the protective effects of mineralocorticoid receptor antagonism on retinal vascular pathology. *Circ Res* 104:124–133. doi: 10.1161/CIRCRESAHA.108.176008
80. Wu M, Xu L, Wang Y, Zhou N, Zhen F, Zhang Y, Qu X, Fan H, Liu S, Chen Y, Yao R (2018) S100A8/A9 induces microglia activation and promotes the apoptosis of oligodendrocyte precursor cells by activating the NF- κ B signaling pathway. *Brain Res Bull* 143:234–245. doi: 10.1016/j.brainresbull.2018.09.014
81. Xin Y, Chen J, Zhang H, Ostrowski RP, Liang Y, Zhao J, Xiang X, Liang F, Fu W, Huang H, Wu X, Su J, Deng J, He Z (2022) Dexras1 Induces Dysdifferentiation of Oligodendrocytes and Myelin Injury by Inhibiting the cAMP-CREB Pathway after Subarachnoid Hemorrhage. *Cells* 11:2976. doi: 10.3390/cells11192976
82. Xu D, Li C (2021) Gene 33/Mig6/ERRFI1, an Adapter Protein with Complex Functions in Cell Biology and Human Diseases. *Cells* 10:1574. doi: 10.3390/cells10071574
83. Yang S, Zhang L (2004) Glucocorticoids and vascular reactivity. *Curr Vasc Pharmacol* 2:1–12. doi: 10.2174/1570161043476483
84. Zhang B, Chou Y, Zhao X, Yang J, Chen Y (2020) Efficacy of mineralocorticoid receptor antagonist for central serous chorioretinopathy: a meta-analysis. *Int Ophthalmol* 40:2957–2967. doi: 10.1007/s10792-020-01479-1
85. Zhang L, Tan J, Jiang X, Qian W, Yang T, Sun X, Chen Z, Zhu Q (2017) Neuron-derived CCL2 contributes to microglia activation and neurological decline in hepatic encephalopathy. *Biol Res* 50:26. doi: 10.1186/s40659-017-0130-y
86. Zhou X, Fukuyama H, Okita Y, Kanda H, Yamamoto Y, Araki T, Gomi F (2022) Pupillary Responses Reveal Autonomic Regulation Impairments in Patients With Central Serous Chorioretinopathy. *Invest Ophthalmol Vis Sci* 63:2. doi: 10.1167/iovs.63.10.2
87. Zhu X, Li H, You W, Yu Z, Wang Z, Shen H, Li X, Yu H, Wang Z, Chen G (2022) Role of Rph3A in brain injury induced by experimental cerebral ischemia-reperfusion model in rats. *CNS Neurosci Ther* 28:1124–1138. doi: 10.1111/cns.13850