



HAL
open science

Exceptionally rare IDH1-mutant adult medulloblastoma with concurrent GNAS mutation revealed by in vivo magnetic resonance spectroscopy and deep sequencing

Roberto Liserre, Francesca Branzoli, Francesca Pagani, Magdalena Gryzik, Manuela Cominelli, Evelina Miele, Malgorzata Marjańska, Francesco Doglietto, Pietro Luigi Poliani

► To cite this version:

Roberto Liserre, Francesca Branzoli, Francesca Pagani, Magdalena Gryzik, Manuela Cominelli, et al.. Exceptionally rare IDH1-mutant adult medulloblastoma with concurrent GNAS mutation revealed by in vivo magnetic resonance spectroscopy and deep sequencing. *Acta Neuropathologica Communications*, 2023, 11, 10.1186/s40478-023-01531-y . hal-04515228

HAL Id: hal-04515228

<https://hal.sorbonne-universite.fr/hal-04515228>

Submitted on 21 Mar 2024

HAL is a multi-disciplinary open access archive for the deposit and dissemination of scientific research documents, whether they are published or not. The documents may come from teaching and research institutions in France or abroad, or from public or private research centers.

L'archive ouverte pluridisciplinaire **HAL**, est destinée au dépôt et à la diffusion de documents scientifiques de niveau recherche, publiés ou non, émanant des établissements d'enseignement et de recherche français ou étrangers, des laboratoires publics ou privés.



Distributed under a Creative Commons Attribution 4.0 International License

CASE REPORT

Open Access



Exceptionally rare *IDH1*-mutant adult medulloblastoma with concurrent *GNAS* mutation revealed by in vivo magnetic resonance spectroscopy and deep sequencing

Roberto Liserre¹, Francesca Branzoli^{2,3}, Francesca Pagani⁴, Magdalena Gryzik⁴, Manuela Cominelli⁴, Evelina Miele⁵, Małgorzata Marjańska⁶, Francesco Doglietto^{7,8} and Pietro Luigi Poliani^{4*} 

Abstract

Medulloblastoma (MB) is the most common malignant brain tumor occurring in childhood and rarely found in adults. Based on transcriptome profile, MB are currently classified into four major molecular groups reflecting a considerable biological heterogeneity: WNT-activated, SHH-activated, group 3 and group 4. Recently, DNA methylation profiling allowed the identification of additional subgroups within the four major molecular groups associated with different clinic-pathological and molecular features. Isocitrate dehydrogenase-1 and 2 (*IDH1* and *IDH2*) mutations have been described in several tumors, including gliomas, while in MB are rarely reported and not routinely investigated. By means of magnetic resonance spectroscopy (MRS), we unequivocally assessed the presence the oncometabolite D-2-hydroxyglutarate (2HG), a marker of *IDH1* and *IDH2* mutations, in a case of adult MB. Immunophenotypical work-up and methylation profiling assigned the diagnosis of MB, subclass SHH-A, and molecular testing revealed the presence of the non-canonical somatic *IDH1* (*p.R132C*) mutation and an additional *GNAS* mutation, also rarely described in MB. To the best of our knowledge, this is the first reported case of MB simultaneously harboring both mutations. Of note, tumor exhibited a heterogeneous phenotype with a tumor component displaying glial differentiation, with robust GFAP expression, and a component with conventional MB features and selective presence of *GNAS* mutation, suggesting co-existence of two different major tumor subclones. These findings drew attention to the need for a deeper genetic characterization of MB, in order to get insights into their biology and improve stratification and clinical management of the patients. Moreover, our results underlined the importance of performing MRS for the identification of *IDH* mutations in non-glial tumors. The use of throughput molecular profiling analysis and advanced medical imaging will certainly increase the frequency with which tumor entities with rare molecular alterations will be identified. Whether these findings have any specific therapeutic implications or prognostic relevance requires further investigations.

Keywords Magnetic resonance spectroscopy (MRS), d-2-Hydroxyglutarate (2HG), Isocitrate dehydrogenase 1 and 2 mutation, Medulloblastoma, *GNAS* mutation

*Correspondence:

Pietro Luigi Poliani

luigi.poliani@unibs.it

Full list of author information is available at the end of the article



© The Author(s) 2023. **Open Access** This article is licensed under a Creative Commons Attribution 4.0 International License, which permits use, sharing, adaptation, distribution and reproduction in any medium or format, as long as you give appropriate credit to the original author(s) and the source, provide a link to the Creative Commons licence, and indicate if changes were made. The images or other third party material in this article are included in the article's Creative Commons licence, unless indicated otherwise in a credit line to the material. If material is not included in the article's Creative Commons licence and your intended use is not permitted by statutory regulation or exceeds the permitted use, you will need to obtain permission directly from the copyright holder. To view a copy of this licence, visit <http://creativecommons.org/licenses/by/4.0/>. The Creative Commons Public Domain Dedication waiver (<http://creativecommons.org/publicdomain/zero/1.0/>) applies to the data made available in this article, unless otherwise stated in a credit line to the data.

Introduction

Medulloblastoma (MB), the most common embryonal brain tumor occurring in childhood, is rarely seen in adults. Increasing evidence indicates that MB occurring in adults may have a different clinical course and harbor additional molecular alterations as compared to their pediatric counterpart [18, 21]. In 2012, an international consensus study [29] has established four major molecular groups with overlapping histopathological features reflecting a considerable biological heterogeneity: Wingless-activated (WNT-MB), Sonic Hedgehog-activated (SHH-MB), group 3 and group 4. Each MB group is associated with well-defined molecular alterations, such as mutations of *PTCH1*, *SUFU* and *SMO* (SHH-MB), *CTNNB1* (WNT-MB) and *MYC* amplification (non-WNT/non-SHH group 3 and 4) [20]. Recent advances in transcriptomic and epigenetic profiling have further refined the molecular classification allowing for the identification of additional subgroups within the major molecular groups, each associated with different clinic-pathological and molecular features [9, 14]. In adults, SHH-MB represents the most frequent molecular group. Here, we report a rare case of MB in a young adult harboring the non-canonical somatic isocitrate dehydrogenase 1 *IDH1(p.R132C)* mutation and an additional concurrent *GNAS* mutation, both rarely described in MB. *IDH1/2* mutations are reported as a mutational cancer driver in several types of tumors, mostly in gliomas [17]. *IDH* mutations in MB are rarely reported and not routinely investigated [20]. Recent improvements of in vivo magnetic resonance spectroscopy (MRS) at 3 tesla (3 T) have allowed detectability of the oncometabolite, D-2-hydroxyglutarate (2HG), a marker of *IDH1/2* mutations [1, 4, 6]. Using both conventional and edited MRS, we unequivocally assessed the presence of high 2HG levels in a non-glioma tumor, encouraging pathologist to perform high throughput molecular screenings that confirmed the presence of the *IDH1* mutation and allowed to identify an additional *GNAS* mutation.

Case presentation

A 26-year-old male presented with cerebellar syndrome characterized by headache, vomiting, posture unsteadiness and nystagmus. Brain computed tomography (CT) scan showed a slightly hyperdense large lobulated space-occupying left cerebellar hemisphere lesion causing decompensated hydrocephalus. Conventional 3 T MRI (MAGNETOM-Skyra scanner; Siemens Healthcare) confirmed the presence of a large cerebellar off-midline mixed solid-cystic tumor with sharp margins, showing high signal intensity on T₂-weighted images and marked post-contrast

enhancement on T₁-weighted images, with homogeneous restricted diffusion consistent with high cellularity and a few hyperperfused foci. These findings suggested, all together, the diagnosis of a SHH-MB (Fig. 1A-D). For the MRS acquisition, pre-contrast T₂-weighted TSE images were used to position a cubic 2.5 × 2.5 × 2.5 cm³ (15.625 ml) spectroscopic volume-of-interest (VOI) (Fig. 1A). MR spectra were acquired using conventional PRESS (echo-time (TE)=30 ms) as well as 2HG-optimized PRESS (TE=97 ms) [7] and spectral editing MEGA-PRESS [4, 7] sequences. Surprisingly, a distinct peak at ~2.25 ppm suggestive of 2HG was detectable in the conventional short-TE MR spectrum (Fig. 1E, G). This finding was confirmed with the two additional MRS acquisitions customized for 2HG detection [4], which revealed unusual very high 2HG concentration (Fig. 1F, H, I). Also, taurine (Tau) and an additional peak at ~2.65 ppm tentatively assigned to hypotaurine (H-Tau) according to LCMoDel fitting [24] were observed (Fig. 1E-H). Cerebrospinal fluid examinations and brain/spine contrast-enhanced MRI revealed no evidence of dissemination. Patient underwent gross total resection followed by conventional radiotherapy treatment. Because of significant radiation-induced bone marrow suppression, no adjuvant chemotherapy treatment was advised. At 15 months follow-up, patient condition was stable with no MRI-visible recurrence. Neuropathological examination revealed a classic MB histology composed of small to medium sized primitive cells with no anaplastic or large-cell features and high mitotic activity (Fig. 2A) without evidence of a desmoplastic micronodular architecture and negative reticulum staining (not shown). Tumor cells were positive for synaptophysin and showed low-to-moderate immunoreactivity for p53 (Fig. 2B-C). INI-1 and ATRX expression were preserved and the Ki67 proliferative index raised up to 30% (not shown). Immunohistochemical sub-classification performed according to the consensus panel [15] showed immunoreactivity for GAB1, YAP1 and cytoplasmic, but not nuclear positivity for β-Catenin (Fig. 2D-F). Overall, data were consistent with SHH-MB, *TP53* wild-type. Methylation profiling was performed on DNA extracted from FFPE tissue section in enriched tumor areas (tumor purity >90%) and processed using Infinium Methylation EPIC BeadChip (850k) array (Illumina). Methylation-based tumor classification using the methylation classifier v11b4 (available at <https://www.moleculareuropathology.org>) assigned the methylation class MB, subclass SHH-A (children and adult) with a calibrated score of 0.92 [5]. The reanalysis of the samples with the most recent version of the methylation classifier (v12.5) assigned them to the same methylation class (MB SHH-activated, subtype 4) with a calibrated score of 0.88. Methylation

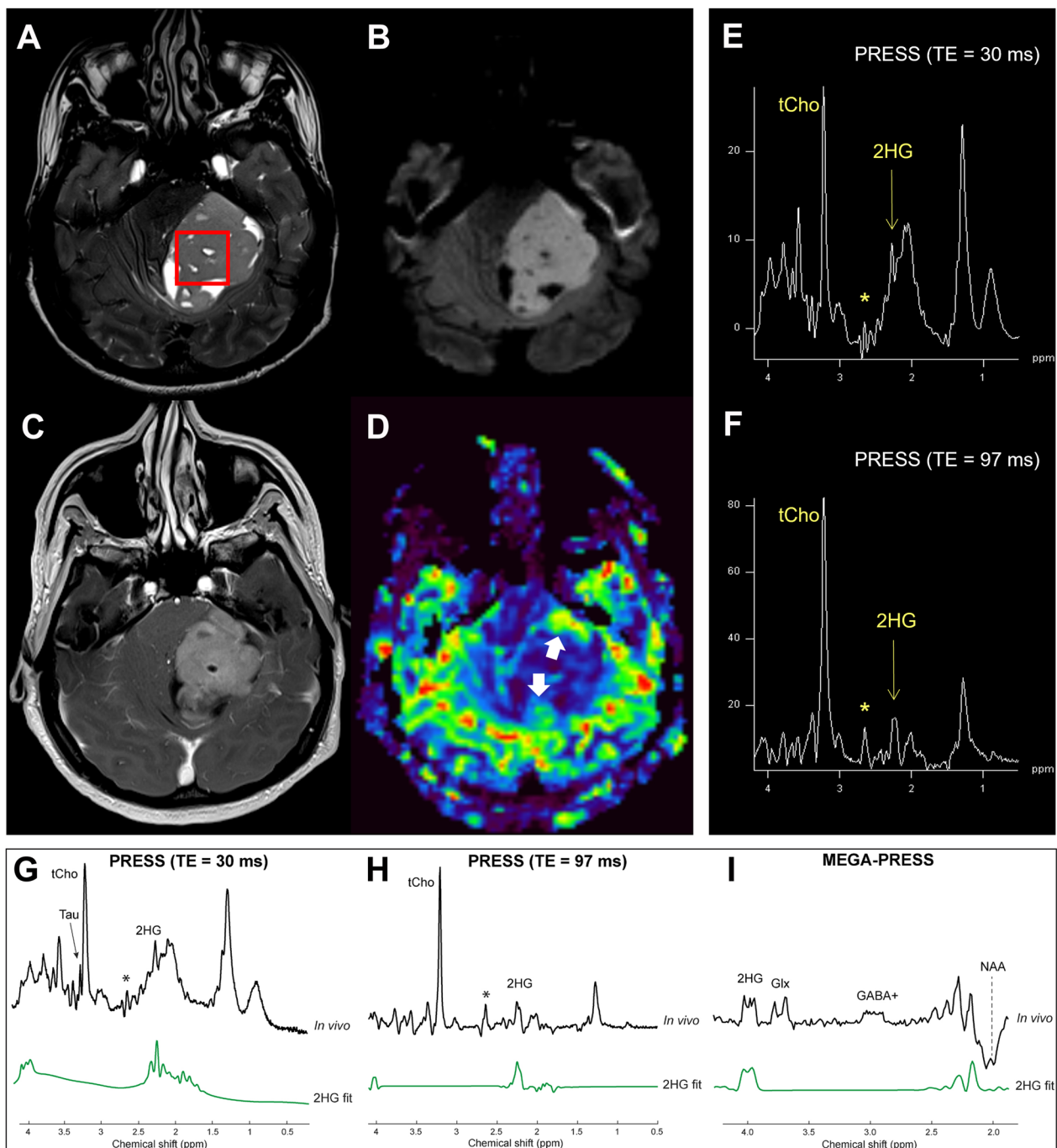

Fig. 1 Conventional 3T MRI (A–D): large off-midline mixed solid-cystic tumor with sharp margins in the left cerebellar hemisphere showing high signal intensity on T2-weighted images (A), homogeneous restricted diffusion of water on diffusion-weighted images (B), marked postcontrast enhancement on T1-weighted images (C), and few hyperperfused foci on perfusion images (white arrows in D). MRS PRESS spectra with TEs of 30 (E) and 97 ms (F) visualized with a commercial software: a clearly distinct 2HG peak centered at ~2.25 ppm can be identified with both methods (yellow, thin arrows). An additional anomalous peak at ~2.65 ppm can be seen (asterisks). The MRS voxel placement is shown in (A). LCMoDel analyses for 2HG from conventional PRESS, TE = 30 ms (G), optimized PRESS, TE = 97 ms (H), and MEGA-PRESS (I) spectra. 2HG is reliably quantified in all spectra, as evidenced by very low Cramér-Rao lower bounds (CRLB) (7% for MEGA-PRESS, 4% for optimized PRESS, and 5% for conventional PRESS) and very high 2HG concentrations (16.3 mM from MEGA-PRESS, 14.6 mM from optimized PRESS, and 13.8 mM from conventional PRESS). Tau was detected in both TE = 97 and 30 ms PRESS data (arrow in G) (CRLB 9% and 14% respectively; 5 mM and 2 mM, respectively). The additional singlet peak at ~2.65 ppm in both PRESS spectra (asterisks in E–H) was better seen at TE = 97 ms, and tentatively assigned to H-Tau, based on the LCMoDel fitting (CRLB 9%, 3.2 mM)

data have been deposited in NCBI's Gene Expression Omnibus (GEO; Series accession number GSE225302) and are accessible through <https://www.ncbi.nlm.nih.gov/geo/query/acc.cgi?acc=GSE225302>. High-density DNA methylation arrays allowed for determining copy number alterations that were consistent with gain of chromosome 3 and focal loss in chromosome 7 with no other relevant chromosomal aberration such as *MYCN* or *MYC* amplification and/or deletions of chromosome 9q (*PTCH1*) (Fig. 2G). Of note, gain of chromosome 3 may be relevant as chromosome 3q is a frequent cytogenetic alteration of MB SHH-A methylation class occurring in adults. Unexpectedly, immunostainings highlighted tumor components displaying a robust and diffuse GFAP immunoreactivity, usually not present in MB, along with tumor areas displaying a classical immunoreactivity for Synaptophysin (Fig. 3A, B). Interestingly, double immunostains combining GFAP and Synaptophysin indicated that, in the GFAP-enriched areas, expression of GFAP and Synaptophysin was mostly mutually exclusive (Fig. 3C). We have previously reported that Early B-cell factor 3 (EBF3) is highly expressed in MB, promotes neuronal differentiation in early undifferentiated progenitor cells and may be considered a marker of early neuronal differentiation [10]. As expected, double immunostain combining GFAP and EBF3 showed a selective EBF3 expression in the GFAP-negative MB tumor component (Fig. 3D), suggesting co-existence of two different major tumor subclones with either glial or early neuronal differentiation. MRS findings and the peculiar immunophenotype encouraged us to perform additional molecular analysis, including investigation of *IDH1/2* status, not routinely assayed in MB. Immunostaining using the specific monoclonal antibody recognizing the missense *IDH1(p.R132H)* mutation, detected in more than 90% of *IDH*-mutated gliomas, provided negative result (data not shown). We therefore performed the pyrosequencing assay (PyroMark system using "IDH1/2 status" kit for Qiagen-Diatech) that revealed the rare *IDH1(p.R132C)* mutation, confirming the MRS findings. Interestingly, in addition to the *IDH1(p.R132C)* mutation, NGS analysis performed on Illumina MiSeq using Myriapod[®] NGS-IL56G Onco-panel (NG032, Diatech-Pharmacogenetics) highlighted a concurrent high-frequency missense

mutation (*c.677G>A*; *p.G226D*) in the *GNAS* gene producing an amino acid change from nonpolar glycine (G226) to negatively charged aspartic acid that may affect $G\alpha$ protein conformation and function (Fig. 4A–B). This mutation is not cataloged as a variant with clinical significance in any available database (NCBI, ClinVar, The Cancer Genome Atlas, cBioPortal, COSMIC). However, the possible molecular changes that could affect the GTP binding capacity suggest a pathogenic significance. Accordingly, the prediction obtained using the Functional Analysis through Hidden Markov Models v2.3 tool [26], indicated the G226D mutation as a potentially cancer-associated alteration, showing a high probability of the prediction with a score -3.29 (cutoff: -0.75) (Fig. 4A–C). By microdissection, we also performed NGS analysis on the separated GFAP-enriched and GFAP negative MB components. Of note, while the *IDH1(p.R132C)* mutation has been found in both components, albeit at different allele fractions (26% vs. 12.4%; GFAP-enriched and GFAP negative MB components, respectively), *GNAS* mutation has been found only in the GFAP-negative component. The molecular work up did not reveal any additional molecular alteration usually seen in *IDH*-mutant gliomas.

Discussion and conclusions

IDH1/2 mutations lead to neo-enzymatic activity resulting in reduction of α -ketoglutarate to 2HG [25]. Accumulation of 2HG plays a crucial role in promoting oncogenesis by altering cellular metabolism, epigenetic regulation and redox homeostasis [16]. It has been hypothesized that different *IDH* mutations have different prognostic values due to variable genome-wide DNA-methylation levels [30]. *IDH* mutations in CNS are frequent in gliomas where the "canonical" *IDH1(p.R132H)* represents more than 90% of the mutations. *IDH1(p.R132H)* has relatively low 2HG production capacity, while other "non-canonical" *IDH* mutations, such as *IDH1(p.R132C)* (rare in gliomas, prevalent in other tumors), have about ten-fold lower Michaelis constant with more affinity with substrate and higher neo-enzymatic efficiency, accounting for higher 2HG concentrations [25, 30]. Not surprisingly, in our case 2HG concentration assessed with MRS was much higher compared to typically reported values for *IDH1*-mutated gliomas [4, 7]. Moreover, 2HG concentrations

(See figure on next page.)

Fig. 2 Hematoxylin-eosin staining from a representative tumor area shows densely packed and poorly differentiated neoplastic cells with high nucleus:cytoplasmic ratio and high levels of mitotic activity (A and inset). Tumor cells displays immunoreactivity for Synaptophysin (B) and low to moderate expression of p53 (C). Subgroup-specific immunohistochemical markers show cytoplasmic, but no nuclear β -catenin expression (D) as well as diffuse positivity for Yap1 (E) and Gab1 (F). Overall, these findings are consistent with the diagnosis of SHH MB, p53-wt. The methylation profiling assigned the methylation MB subclass SHH-A (children and adult) according to the v11b4 Brain Tumor Classifier and MB SHH-activated, subtype 4 according to the newest version (v12.5). The copy number profile (G) calculated from DNA methylation array data of the tumor sample showing gain of chromosome 3 and a focal loss in chromosome 7 with no other relevant chromosomal aberration

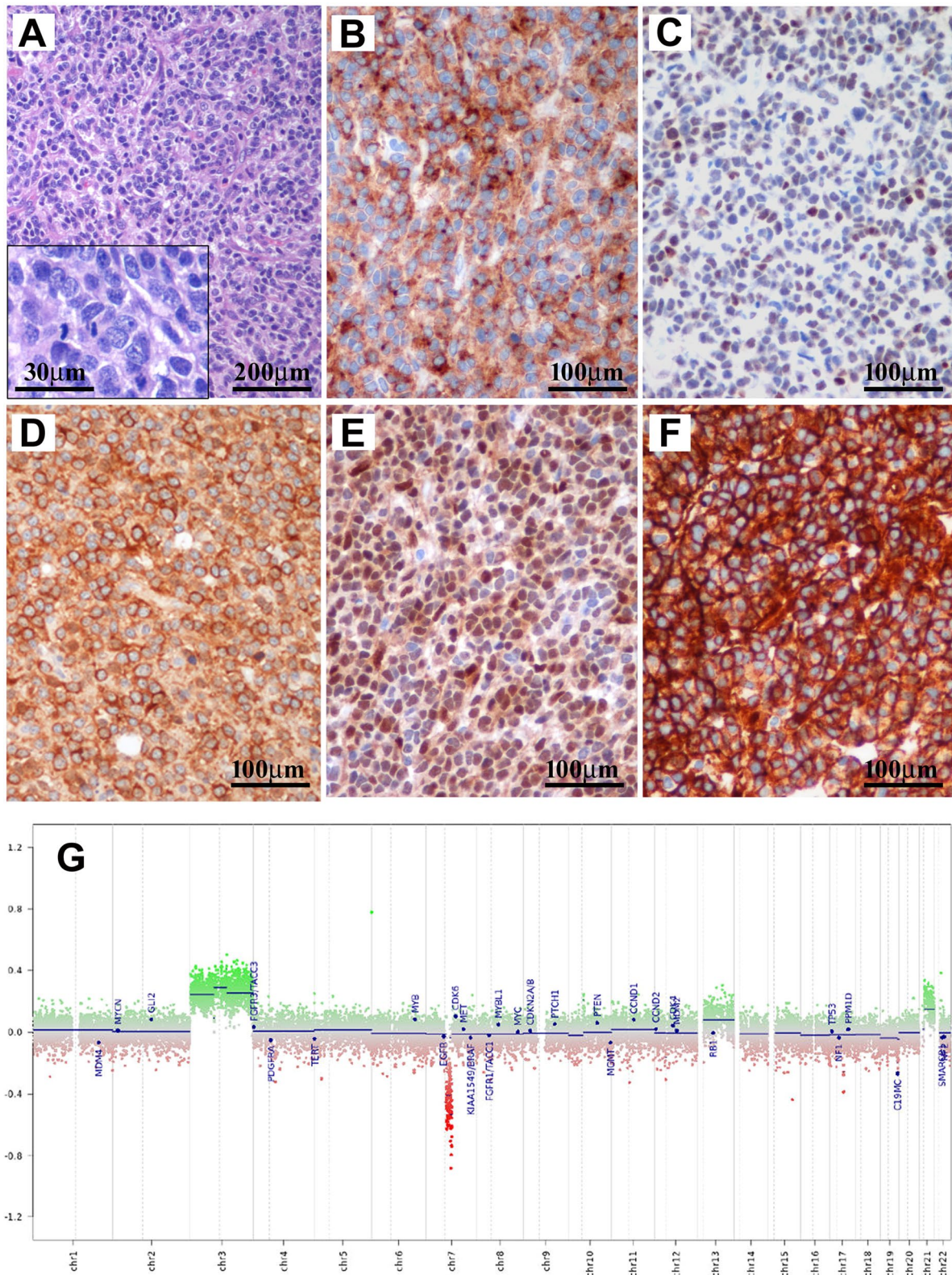

Fig. 2 (See legend on previous page.)

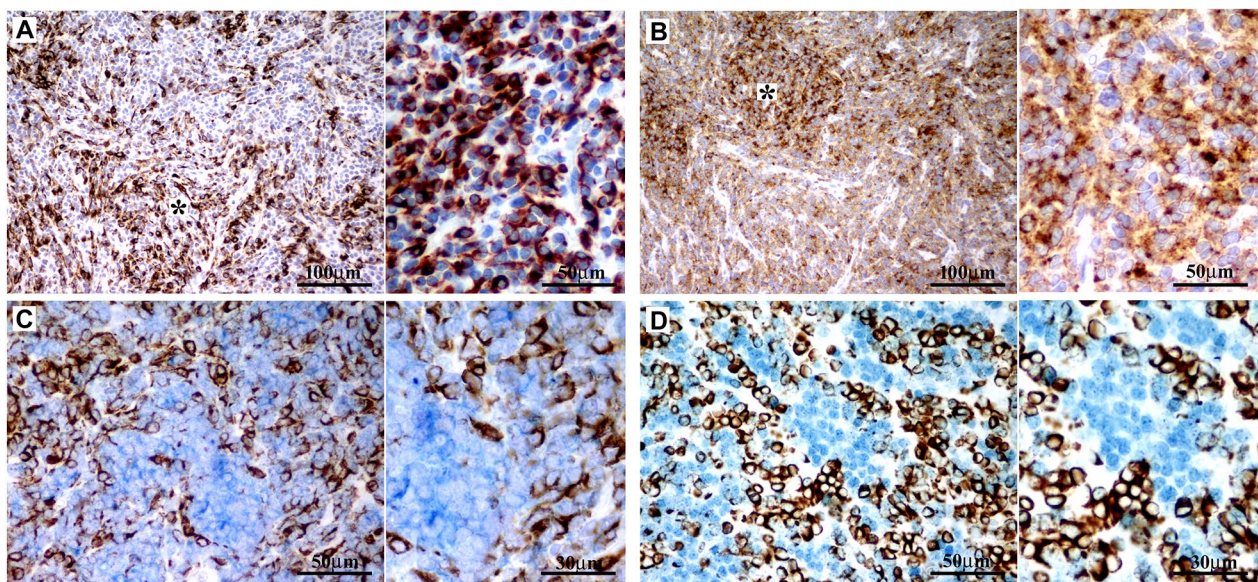

Fig. 3 Adjacent sections from a representative tumor area show unexpectedly large areas of strong GFAP immunoreactivity (**A** and inset; asterisk indicate GFAP-enriched areas) along with areas of classical robust Synaptophysin expression (**B** and inset; asterisk indicate Synaptophysin-enriched areas). Double immunostain combining GFAP and Synaptophysin indicates that expression of GFAP (brown, cytoplasmic positivity) and Synaptophysin (blue, cytoplasmic positivity) are mostly mutually exclusive (**C** and inset). Interestingly, double immunostain for GFAP (brown, cytoplasmic positivity) and EBF3 (blue; nuclear positivity), a recognized marker of early neuronal differentiation in medulloblastoma, shows selective EBF3 expression in the GFAP-negative tumor cells (**D** and inset)

were previously found to positively correlate with tumor cellularity [7] and depend on type of *IDH1/2* mutations [30]. Consistently, our SHH-MB harbored *IDH1(p.R132C)* mutation and had high cellularity, a key feature of MB. Analysis of non-*IDH1(p.R132H)* mutations is hampered by the fact that the highly reliable antibodies are only available for the most common *IDH1(p.R132H)* mutation and *IDH1/2* molecular analysis is necessary for diagnosis. 2HG detection by MRS may contribute to the identification of *IDH1/2* mutations [19], particularly in peculiar cases, as hereby reported. Only two previous reports described *IDH1* mutations in MB, both SHH-activated: an *IDH1(p.R132S)* mutation in a middle-aged woman [27] and an *IDH1(p.R132C)* mutation in an early adolescent [12]. However, in these reports, there were no MRS findings suggesting the presence of *IDH1/2* mutations, which were an incidental finding following the deep sequencing. We are aware that the MR features, including MRS markers, are compatible or supportive of specific abnormalities, but lack the specificity to be actually diagnostic, and definitive diagnosis requires sequencing confirmation from tissue. Indeed, the presence of an *IDH* mutation may be found also in patients with L-2-hydroxyglutaric aciduria, a rare autosomal recessive condition affecting exclusively the central nervous system with a massive increase of 2HG possibly detectable by MRS. However, our patient

did not show any neurological symptoms related to the disease (such as psychomotor retardation, cerebellar ataxia and variable macrocephaly or epilepsy) nor typical MRI findings including varying degrees of subcortical leukoencephalopathy and cerebellar atrophy. In addition, MRS data analyzed in normal appearing brain regions far away from the cerebellar lesion did not show any evidence of 2-HG accumulation. Thus, the considerable level of 2HG detected by MRS in our patient was highly suggestive of a *IDH1/2* mutated tumor. In our case, other MRS findings (Tau detection, very low levels of *N*-acetyl-aspartate and total creatine and very high levels of lipids and total choline), were also consistent with diagnosis of SHH-MB [3, 23]. Conversely, H-Tau has been rarely reported so far in brain tumors analyzed by ex vivo MRS [2], and it is a poorly understood metabolite whose function has yet to be elucidated. Overall, our report provides new insights into the utility of MRS in brain tumors. Non-invasive in vivo MRS in adult and pediatric brain tumors can be extremely useful as it may contribute to individuate novel tumor features that motivate further molecular analysis and may help to identify novel peculiar molecular alterations. As such, in our case NGS analysis highlighted a concurrent *GNAS* missense mutation (*c.677G>A*). In tumors, mutations of *Gsα* lead to dysregulation of cAMP cellular level that may be responsible for oncogenic transformation.

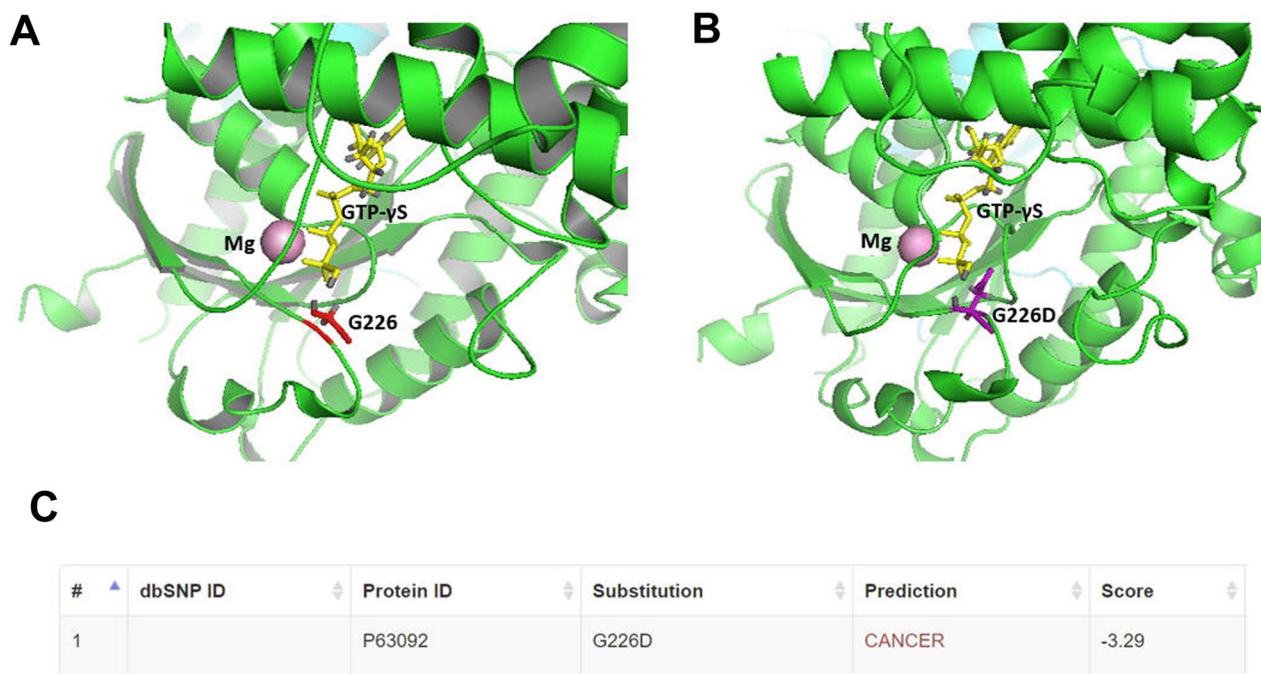

Fig. 4 Structure of GTP- γ S-bound Gsa protein fragment with indicated amino acid substitution (**A**, **B**). The structure was generated with PyMol and derived from Sunahara et al. (1997) [28] (PDB: 1AZT). NGS analysis highlighted the presence of a missense mutation (*c.677G > A; p.G226D*) in the *GNAS* gene causing an amino acid change from nonpolar glycine (G226) to negatively charged aspartic acid (**D**) that may affect Gsa protein conformation and function. Moreover, G226 is in the Switch II region, one of the two loops undergoing structural changes upon GTP binding essential for binding and activation of adenylyl cyclase [8]. The G3 box (DXXG), that overlaps this region, is involved in binding a Mg^{2+} through Asp223 and, more importantly, in a hydrogen bonding with GTP through Gly226 [22]. Thus, Gsa G226D mutant could be likely present in an inactive (GDP-bound) state and, due to the disruption of a hydrogen bond network, unable to bind GTP. Prediction of clinical significance of G226D mutation (**C**). The prediction obtained using the Functional Analysis through Hidden Markov Models v2.3 tool [26], indicated the G226D mutation as a potentially cancer-associated alteration, showing a high probability of the prediction with a score -3.29 (cutoff: -0.75)

There are few reports describing *GNAS* mutations in MB [31]. It is reported that decreased expression of *GNAS* in MB correlates with tumor aggressiveness [13]. Of note, low levels of *GNAS* transcripts and inhibition of Gsa GTPase function activate SHH signaling and define a subset of aggressive SHH-MB, highlighting *GNAS* mutation as a potential prognostic biomarker for treatment stratification of SHH-MB. However, how this mutation may contribute to the MB development deserve to be further investigated. Interestingly, in our case *GNAS* mutation has been selectively found within the GFAP-negative component raising the question if this patient may have a rare case of a mixed MB and glioma. However, the *IDH1(p.R132C)* mutation has been found in both GFAP-enriched and GFAP-negative components, albeit with higher allelic frequency within the latter, suggesting a common origin of the two components. A cell lineage study of the tumor specimen and/or a spatial single cell analysis would add additional information about the possible tumor evolution, clarifying if this is a rare case of tumor growth due to oncogenic *IDH1* and

GNAS mutations that both occurred early in the tumor or if the *IDH1* mutation was a later event branching the GFAP-enriched component towards a glial phenotype. To our knowledge, this is the first report of 2HG non-invasive detection in a non-glial tumor that contributed to reveal a rare *IDH1(p.R132C)* mutation associated with adult-onset SHH-MB. In addition, our case represents the first comparison between a conventional and two customized MRS acquisitions for 2HG identification. Interestingly, our data indicated that 2HG assessment may be also possible with routine MRS sequences, in case of very high 2HG concentration. Future dissemination of specific MRS expertise should favor incorporation of customized MR sequences in the clinical practice [11]. This report emphasizes the importance of performing these investigations also in non-glial tumors that may help to unmask rare molecular alterations of potential value for tumor stratification and patient management. Further studies will be necessary to establish the effective frequency of *IDH* and *GNAS* mutations in MB and their prognostic relevance in the way of personalized medicine. *IDH1*-mutated SHH-MB may represent

an underestimated specific subgroup with distinctive molecular profile leading to tumor development from adolescence to adulthood.

Acknowledgements

Clinical information were obtained on behalf of the neuro-oncological group of Spedali Civili di Brescia. The authors would like to thank Edward J. Auerbach for implementing MRS sequences on the Siemens platform and Domenico Zacà, University of Trento, for technical support.

Author contributions

Conceptual design and critical revision of data: RL, PLP, MM and FB; Collection and assembly of data: RL, PLP, FD, FB, MG, MC; methodological expertise and performed most of the experiments: MC, FP, MG and EM; revision of clinical diagnosis: RL, FD and PLP; manuscript preparation and critical revision: RL, PLP, FB, MG and FP. All authors contributed to data analysis/interpretation and approved the final version of this manuscript.

Funding

This work was funded in part by Italian Ministry of Health (Grant No. RF-2016-02361014) and "Associazione dedicato A te" to PLP, Investissements d'avenir (Grant No. ANR-10-IAIHU-06 and ANR-11-INBS-0006) to FB and NIH grants BTRC P41 EB027061 and P30 NS076408 to MM.

Availability of data and materials

All data generated or analyzed during this study are included in this published article.

Declarations

Ethics approval and consent to participate

The retrospective study on human samples was conducted in compliance with Declaration of Helsinki and policies approved by Ethics Board of Spedali Civili di Brescia for which written informed consent for using surgical material and anonymous health information for scientific purpose and publication has been obtained. Manuscript does not include individually identifiable health information or photographs and an additional patient informed consent was not required. Specifically, for retrospective and exclusively observational study on archival material obtained for diagnostic purposes, patient consent was not needed (Delibera del Garante n. 52 del 24/7/2008 and DL 193/2003). Article does not contain any studies with animals.

Consent for publication

The patient signed informed consent for using surgical material and anonymous health information for scientific purpose and publication. All authors have approved the publication of the study.

Competing interests

The authors declare that they have no competing interests.

Author details

¹Department of Radiology, Neuroradiology Unit, ASST Spedali Civili University Hospital, Brescia, Italy. ²Paris Brain Institute - Institut du Cerveau (ICM), Centre de NeuroImagerie de Recherche (CENIR), Paris, France. ³Sorbonne Université, UMR S 1127, Inserm U 1127, CNRS UMR 7225, ICM, F-75013 Paris, France. ⁴Pathology Unit, Department of Molecular and Translational Medicine, University of Brescia, Ple Spedali Civili 1, 25125 Brescia, BS, Italy. ⁵Department of Pediatric Onco-Hematology and Cell and Gene Therapy, Bambino Gesù Children's Hospital, IRCCS, Rome, Italy. ⁶Center for Magnetic Resonance Research, Department of Radiology, University of Minnesota, Minneapolis, MN, USA. ⁷Fondazione Policlinico Universitario Agostino Gemelli IRCCS, Rome, Italy. ⁸Catholic University School of Medicine, Rome, Italy.

Received: 10 January 2023 Accepted: 17 February 2023

Published online: 20 March 2023

References

- Andronesi OC, Kim GS, Gerstner E, Batchelor T, Tzika AA, Fantin VR et al (2012) Detection of 2-hydroxyglutarate in IDH-mutated glioma patients by in vivo spectral-editing and 2D correlation magnetic resonance spectroscopy. *Sci Transl Med* 4(116):116ra4
- Bennett CD, Kohe SE, Gill SK, Davies NP, Wilson M, Storer LCD et al (2018) Tissue metabolite profiles for the characterisation of paediatric cerebellar tumours. *Sci Rep* 10(1):11992
- Blüml S, Margol AS, Sposto R, Kennedy RJ, Robison NJ, Vali M et al (2016) Molecular subgroups of medulloblastoma identification using noninvasive magnetic resonance spectroscopy. *Neurooncology* 18(1):126–131
- Branzoli F, Di Stefano AL, Capelle L, Ottolenghi C, Valabrègue R, Deelchand DK et al (2018) Highly specific determination of IDH status using edited in vivo magnetic resonance spectroscopy. *Neurooncology* 20:907–916
- Capper D, Jones DTW, Sill M, Hovestadt V, Schrimpf D, Sturm D et al (2018) DNA methylation-based classification of central nervous system tumours. *Nature* 555:469–474
- Choi C, Ganji SK, De Berardinis RJ, Hatanpaa KJ, Rakheja D, Kovacs Z et al (2012) 2-hydroxyglutarate detection by magnetic resonance spectroscopy in IDH-mutated patients with gliomas. *Nat Med* 18:624–629
- Choi C, Raisanen JM, Ganji SK, Zhang S, McNeil SS, An Z et al (2016) Prospective longitudinal analysis of 2-Hydroxyglutarate magnetic resonance spectroscopy identifies broad clinical utility for the management of patients with IDH-Mutant glioma. *J Clin Oncol* 34:4030–4039
- Colicelli J (2004) Human RAS superfamily proteins and related GTPases. *Sci STKE* 7(250):RE13
- Coltin H, Sundaresan L, Smith KS, Skowron P, Massimi L, Eberhart CG et al (2021) Subgroup and subtype-specific outcomes in adult medulloblastoma. *Acta Neuropathol* 142:859–871
- Corno D, Pala M, Cominelli M, Cipelletti B, Leto K, Croci L et al (2012) Gene signatures associated with mouse postnatal hindbrain neural stem cells and medulloblastoma cancer stem cells identify novel molecular mediators and predict human medulloblastoma molecular classification. *Cancer Discov* 2:554–568
- Di Ieva A, Magnussen JS, McIntosh J, Mulcahy MJ, Pardey M, Choi C (2020) Magnetic resonance Spectroscopic Assessment of Isocitrate Dehydrogenase Status in Gliomas: the New Frontiers of Spectroscopy in Neurodiagnostics. *World Neurosurg* 133:e421–e427
- Ei-Ayadi M, Egervari K, Merkler D, McKee TA, Gumy-Pause F, Stichel D et al (2018) Concurrent IDH1 and SMARCB1 mutations in Pediatric Medulloblastoma: a Case Report. *Front Neurol* 9:398
- He X, Zhang L, Chen Y, Remke M, Shih D, Lu F et al (2014) The G protein α subunit Gas is a tumor suppressor in sonic hedgehog-driven medulloblastoma. *Nat Med* 20(9):1035–1042
- Jaunmuktane Z, Capper D, Jones DTW, Schrimpf D, Sill M, Dutt M et al (2019) Methylation array profiling of adult brain tumours: diagnostic outcomes in a large, single centre. *Acta Neuropathol Commun* 20(1):247
- Kaur K, Kakkar A, Kumar A, Mallick S, Julka PK, Gupta D et al (2016) Integrating Molecular Subclassification of Medulloblastomas into Routine Clinical Practice: A Simplified Approach. *Brain Pathol* 26:334–343
- Leather T, Jenkinson MD, Das K, Poptani H (2017) Magnetic resonance spectroscopy for detection of 2-Hydroxyglutarate as a biomarker for IDH Mutation in Gliomas. *Metabolites* 19(2):29
- Louis DN, Perry A, Wesseling P, Brat DJ, Cree IA, Figarella-Branger D et al (2021) The 2021 WHO classification of tumors of the central nervous system: a summary. *Neuro Oncol* 23(8):1231–1251
- Majd N, Penas-Prado M (2019) Updates on management of adult Medulloblastoma. *Nat Rev Cancer* 20:64
- Natsumeda M, Igarashi H (2021) Detection of 2-Hydroxyglutarate by 3.0-Tesla magnetic resonance spectroscopy in gliomas with rare IDH mutations: making sense of "False-Positive". *Cases Diagnostics* 16(11):2129
- Northcott PA, Buchhalter I, Morrissy AS, Hovestadt V, Weischenfeldt J, Ehrenberger T et al (2017) The whole-genome landscape of medulloblastoma subtypes. *Nature* 547:311–317
- Northcott PA, Robinson GW, Kratz CP, Mabbott DJ, Pomeroy SL, Clifford SC et al (2019) Medulloblastoma. *Nat Reviews Disease Primers* 5:11

22. Pandit SB, Srinivasan N (2003) Survey for g-proteins in the prokaryotic genomes: prediction of functional roles based on classification. *Proteins* 52:585–597
23. Panigrahy A, Krieger MD, Gonzalez-Gomez I, Liu X, McComb JG, Finlay JL et al (2006) Quantitative short echo time 1H-MR spectroscopy of untreated pediatric brain tumors: preoperative diagnosis and characterization. *Am J Neuroradiol* 27:560–572
24. Provencher SW (1993) Estimation of metabolite concentrations from localized in vivo proton NMR spectra. *Magn Reson Med* 30:672–679
25. Pusch S, Schweizer L, Beck AC, Lehmler JM, Weissert S, Balss J et al (2014) D-2-Hydroxyglutarate producing neo-enzymatic activity inversely correlates with frequency of the type of isocitrate dehydrogenase 1 mutations found in glioma. *Acta Neuropathol Commun* 2:19
26. Shihab HA, Gough J, Cooper DN, Day IN, Gaunt TR (2013) Predicting the functional consequences of cancer-associated amino acid substitutions. *Bioinformatics* 29:1504–1510
27. Snuderl M, Triscott J, Northcott PA, Shih HA, Kong E, Robinson H et al (2015) Deep sequencing identifies IDH1 R132S mutation in adult medulloblastoma. *J Clin Oncol* 33:e27–31
28. Sunahara RK, Tesmer JJ, Gilman AG, Sprang SR (1997) Crystal structure of the adenylyl cyclase activator G α . *Science* 278:1943–1947
29. Taylor MD, Northcott PA, Korshunov A, Remke M, Cho YJ, Clifford SC et al (2012) Molecular subgroups of medulloblastoma: the current consensus. *Acta Neuropathol* 123:465–472
30. Tesileanu CMS, Vallentgoed WR, Sanson M, Taal W, Clement PM, Wick W et al (2021) Non-IDH1-R132H IDH1/2 mutations are associated with increased DNA methylation and improved survival in astrocytomas, compared to IDH1-R132H mutations. *Acta Neuropathol* 141(6):945–957
31. Tokita MJ, Nahas S, Briggs B, Malicki DM, Mesirov JP, Reyes IAC et al (2019) Biallelic loss of GNAS in a patient with pediatric medulloblastoma. *Cold Spring Harb Mol Case Stud* 23(5):a004572

Publisher's Note

Springer Nature remains neutral with regard to jurisdictional claims in published maps and institutional affiliations.

Ready to submit your research? Choose BMC and benefit from:

- fast, convenient online submission
- thorough peer review by experienced researchers in your field
- rapid publication on acceptance
- support for research data, including large and complex data types
- gold Open Access which fosters wider collaboration and increased citations
- maximum visibility for your research: over 100M website views per year

At BMC, research is always in progress.

Learn more biomedcentral.com/submissions

